



โรงพยาบาลตาดลิ

ถ.หัตถ์นัย บ้านตาดลิใหญ่ หมู่ 14 ตำบล ตาดลิ อำเภอ ตาดลิ จังหวัด นครสวรรค์ 60140

HN : 88057

Name : นางอ้อย กลิ่นสอน

Gender : หญิง

Age : 63 ปี

Operation Date : 14-06-2568 (14:46:18)

โครงการคัดกรองมะเร็งลำไส้ (Colonoscopy Screening)

Screening Report (Colonoscopy)

ENDOSCOPIST

พญ.อิชฎาพร พานเทียน

ASSISTANTS

N/A

ATTENDENT

PATIENT IN: 14:46:18

OPERATION TIME : 14:46:18 - 15:45:27 (59 Minutes)

WITHDRAWAL TIME :

INSERTION TIME :

PLACE :

ENDOSCOPE USED : medica SN 00000 [medica]

BRIEF HISTORY : FIT test +

INDICATION : Fit Positive

ANESTHESIA : TIVA

MEDICATION : Dormicum

Propofol

Fentanyl

PRE-DIAGNOSTIC : FIT test +

Boston Bowel Prep Score : A (SUCCESS)

BOWEL PREPARATION : Good PEG

TECHNIQUE : CO2 Sufflation

FINDINGS:

Anal canal:

Normal

Rectum:

Normal

Sigmoid Colon:

Normal

Descending Colon:

few diverticulum

Splenic flexure:

Normal

Transverse Colon:

Polyp 0.5 cm >
Polypectomy , few
diverticulum

Hepatic flexure:

Normal

Ascending Colon:

Polyp 0.7 cm >
Polypectomy + clipping x
1

Appendiceal Orifice:

Normal

Cecum:

Normal

Terminal ileum:

Normal

POST-DIAGNOSTIC

K635 Colonic polyp

K573 Diverticulitis/Diverticulosis/Diverticulum

PROCEDURE

4523 Colonoscopy

4542 Polypectomy

Hemoclip 1 pcs. Polypectomy with Hot snare

COMPLICATION : No Immediate Complication

ESTIMATED BLOOD LOSS : N/A

BLOOD TRANSFUSION : N/A

PLAN : N/A



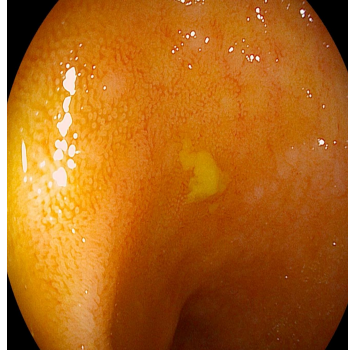

[1]Terminal ileum



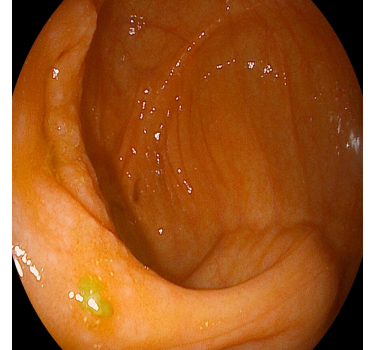

[2]Cecum



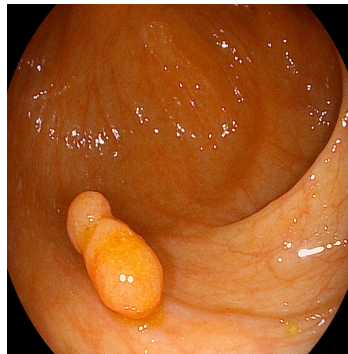

[3]Ascending Colon



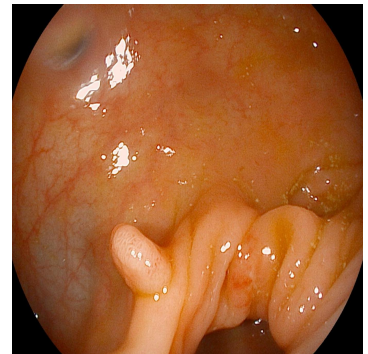

[4]Transverse Colon



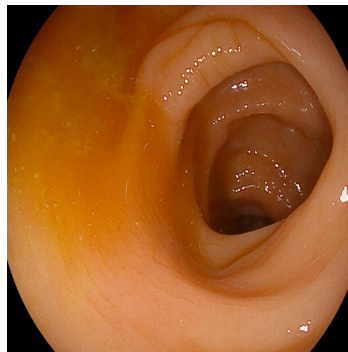

[5]Descending Colon



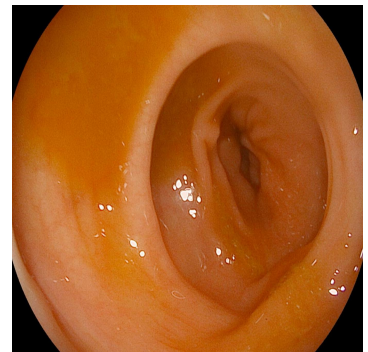

[6]Sigmoid Colon



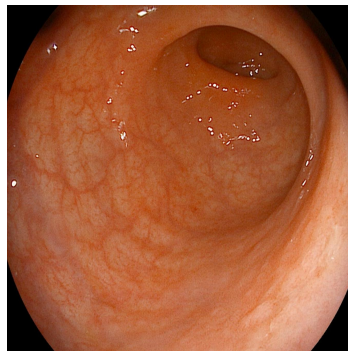

[7]Rectum



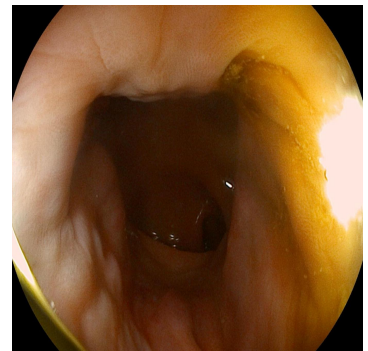

[8]Anal canal

Signature _____ พญ.อิชฎาพร พานเทียน

Reported by EndoCAPTURE