



โรงพยาบาลตาดลิ

ถ.หัตถ์นัย บ้านตาดลิใหญ่ หมู่ 14 ตำบล ตาดลิ อำเภอ ตาดลิ จังหวัด นครสวรรค์ 60140

HN : 93299

Name : นายอุดม อัมสิน

Gender : ชาย

Age : 0 ปี

Operation Date : 15-06-2568 (11:00:17)

โครงการคัดกรองมะเร็งลำไส้ (Colonoscopy Screening)

Screening Report (Colonoscopy)

ENDOSCOPIST

พญ.อนรรฆวี จง

ASSISTANTS

N/A

ATTENDENT

PATIENT IN: 11:00:17

OPERATION TIME : 11:00:17 - 11:39:02 (38 Minutes)

WITHDRAWAL TIME :

INSERTION TIME :

PLACE :

ENDOSCOPE USED : medica SN 00000 [medica]

BRIEF HISTORY : CRC screening

INDICATION : CRC screening

ANESTHESIA : IV sedation

MEDICATION : N/A

PRE-DIAGNOSTIC : CRC screening

Boston Bowel Prep Score : B (SUCCESS)

BOWEL PREPARATION : Good PEG

TECHNIQUE : CO2 Sufflation

FINDINGS:

Anal canal:

Normal

Rectum:

Multiple diverticulosis

Sigmoid Colon:

Multiple diverticulosis

Descending Colon:

Pedunculate polyp NICE II--EMR+clip with multiple diverticulosis

Splenic flexure:

Normal

Transverse Colon:

Multiple diverticulosis

Hepatic flexure:

Normal

Ascending Colon:

Multiple diverticulosis

Appendiceal Orifice:

Normal

Cecum:

Multiple diverticulosis

Terminal ileum:

Normal

POST-DIAGNOSTIC

K635 Colonic polyp

K573 Diverticulitis/Diverticulosis/Diverticulum

PROCEDURE

4523 Colonoscopy

4542 Polypectomy

Hemoclip 1 pcs. 4836 EMR

COMPLICATION : No Immediate Complication

ESTIMATED BLOOD LOSS : N/A

BLOOD TRANSFUSION : N/A

PLAN : N/A



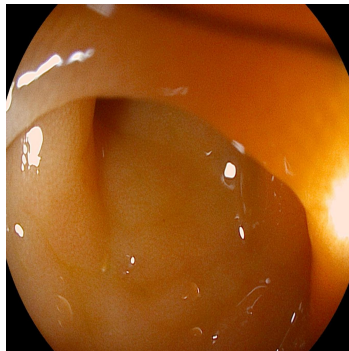

[1]Terminal ileum



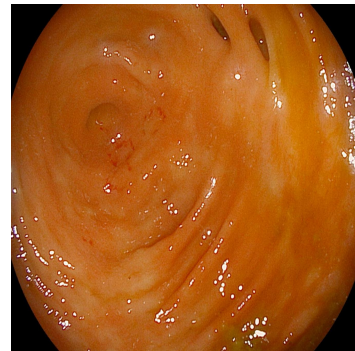

[2]Cecum



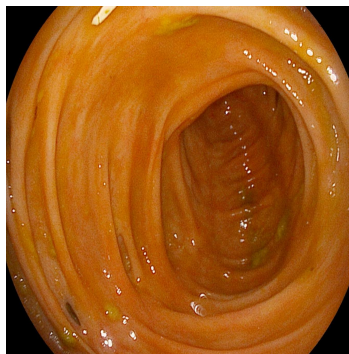

[3]Ascending Colon



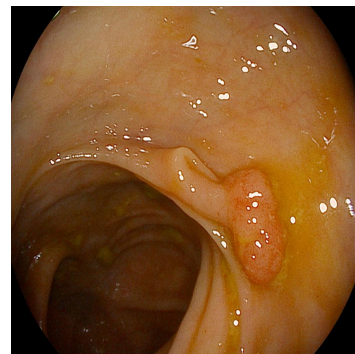

[4]Descending Colon
Polyp NICE II



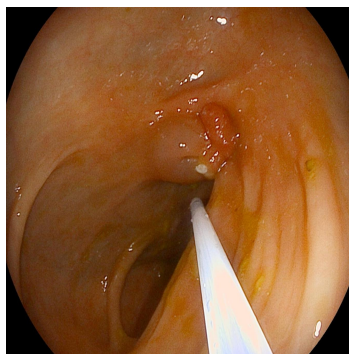

[5]Descending Colon
EMR+Polypectomy



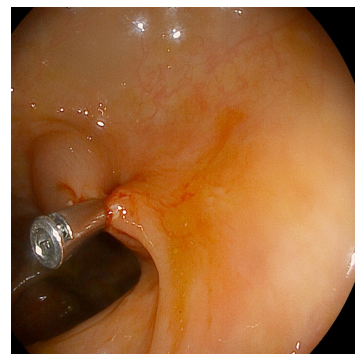

[6]Descending Colon
Clip



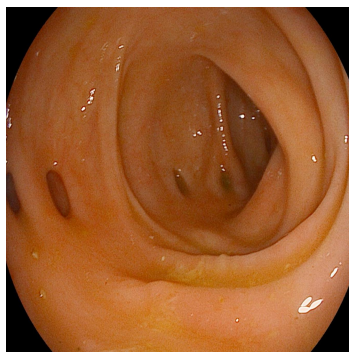

[7]Sigmoid Colon



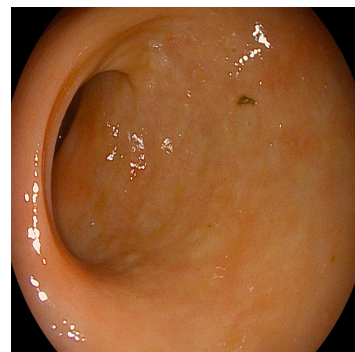

[8]Rectum

Signature

พญ.อนรรฆวี จง

Reported by EndoCAPTURE