



โรงพยาบาลตาดลิ

ถ.หัตถ์นัย บ้านตาดลิใหญ่ หมู่ 14 ตำบล ตาดลิ อำเภอ ตาดลิ จังหวัด นครสวรรค์ 60140

HN : 95389

Name : นางสาวนภาพร หรรษาวงศ์ทอง

Gender : หญิง

Age : 0 ปี

Operation Date : 15-06-2568 (10:26:30)

## โครงการคัดกรองมะเร็งลำไส้ (Colonoscopy Screening)

### Screening Report (Colonoscopy)

#### ENDOSCOPIST

นพ.ประทีป จันทรสิงห์

#### ASSISTANTS

N/A

#### ATTENDENT

PATIENT IN: 10:26:30

OPERATION TIME : 10:26:30 - 10:34:25 ( 7 Minutes )

WITHDRAWAL TIME :

INSERTION TIME :

PLACE :

ENDOSCOPE USED : medica SN 00000 [medica]

BRIEF HISTORY :

INDICATION : CRC screening

ANESTHESIA : IV sedation

MEDICATION : Propofol 70 mg.

Dormicum 1.5 mg.

Fentanyl 25 mcg.

PRE-DIAGNOSTIC : None Pre-Diagnosis

Boston Bowel Prep Score : -

BOWEL PREPARATION : None

TECHNIQUE : None

#### FINDINGS:

|                      |        |
|----------------------|--------|
| Anal canal:          | Normal |
| Rectum:              | Normal |
| Sigmoid Colon:       | Normal |
| Descending Colon:    | Normal |
| Splenic flexure:     | Normal |
| Transverse Colon:    | Normal |
| Hepatic flexure:     | Normal |
| Ascending Colon:     | Normal |
| Appendiceal Orifice: | Normal |
| Cecum:               | Normal |
| Terminal ileum:      | Normal |

#### POST-DIAGNOSTIC

Normal Colonoscopy

#### PROCEDURE

4523 Colonoscopy

COMPLICATION : None Complication

ESTIMATED BLOOD LOSS : N/A

BLOOD TRANSFUSION : N/A

PLAN : N/A



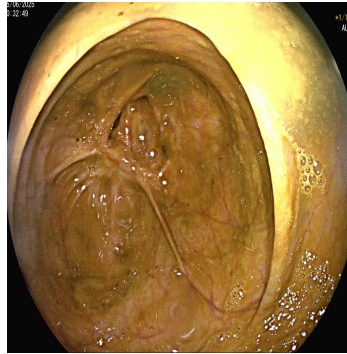

[1]



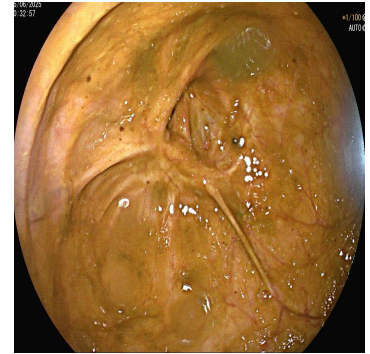

[2]



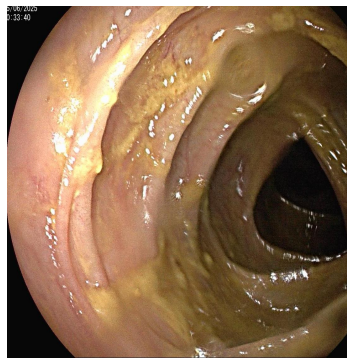

[3]



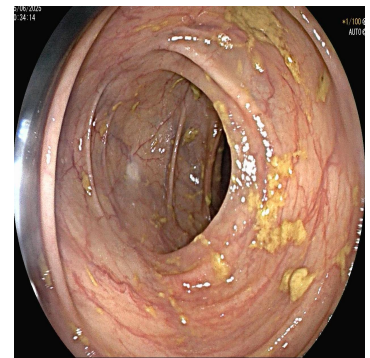

[4]



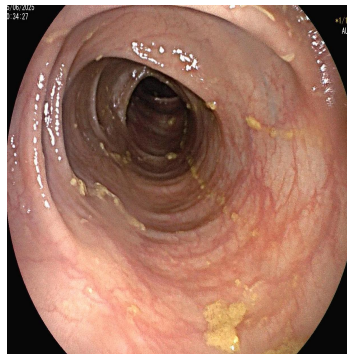

[5]



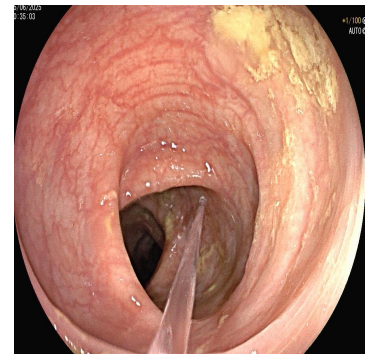

[6]



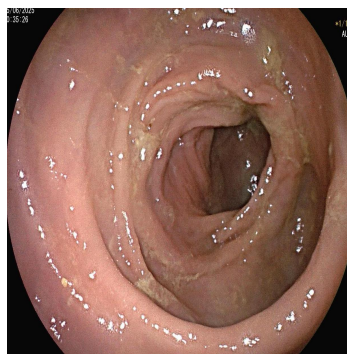

[7]

Signature

Sh Sh

นพ.ประทีป จันทรสิงห์

Reported by EndoCAPTURE