



โรงพยาบาลพ란กระต่าย

114 หมู่ 11 ต.พานกระต่าย อ.พานกระต่าย จ.กำแพงเพชร 62110

HN : 000017047

Name : นายจอง พลแก้ว

Gender : ชาย

Age : 85 ปี

Operation Date : 13-06-2568 ()

โครงการคัดกรองมะเร็งลำไส้ (Colonoscopy Screening)
Screening Report (EGD)

ENDOSCOPIST

พญ.สุณิษา ศุภธรรมานนท์

ASSISTANTS

N/A

ATTENDENT

OPERATION TIME : -

PLACE :

ENDOSCOPE USED :

BRIEF HISTORY : dyspepsia

INDICATION :

ANESTHESIA : N/A

MEDICATION : N/A

PRE-DIAGNOSTIC :

GASTRIC CONTENT : Clear

FINDINGS:

Oropharynx:

Normal

Larynx:

Normal

Esophagus:

Normal

EG Junction:

Normal , no EV

Cardia:

Normal

Fundus:

Normal

Body:

Normal

Incisura:

Normal

Antrum:

acute gastritis

Pylorus:

acute gastritis

Duodenal Bulb:

Normal

2nd part Duo.:

Normal

Duodenum:

Normal

Ampulla:

Normal

POST-DIAGNOSTIC

acute gastritis

PROCEDURE

RAPID UREASE TEST : Pending

COMPLICATION : None Complication

PLAN : N/A



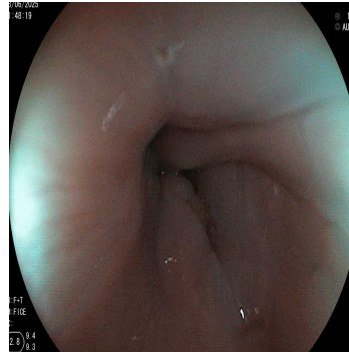

[1]EG Junction



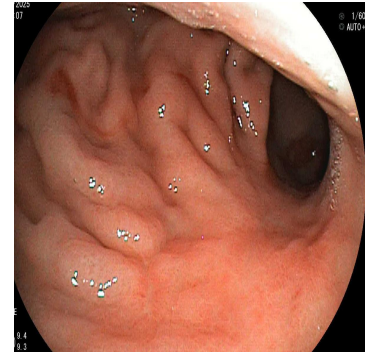

[2]Body



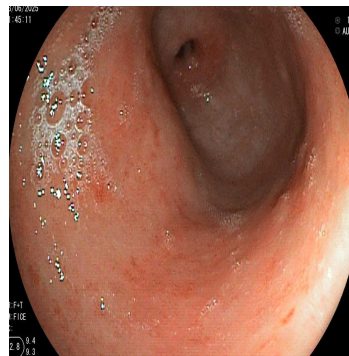

[3]Antrum



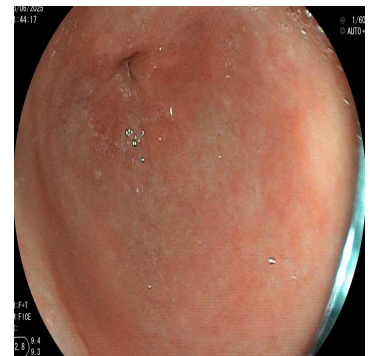

[4]Pylorus



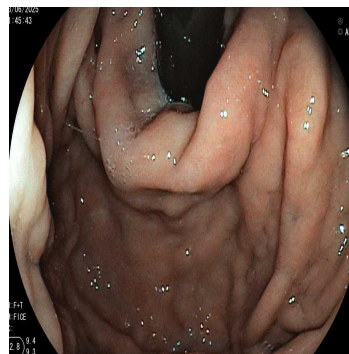

[5]Fundus



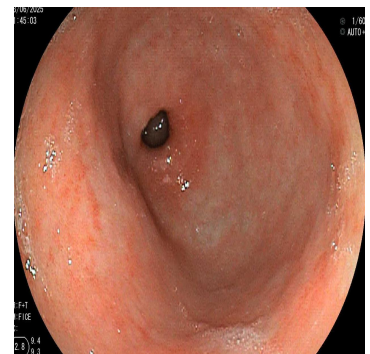

[6]Pylorus



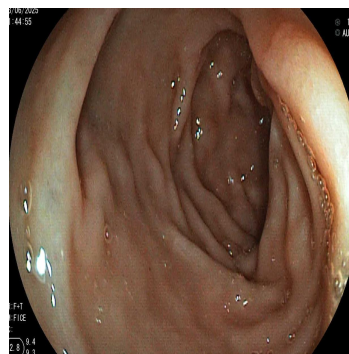

[7]2nd part Duo.

Signature _____ พญ.สุณิษา ศุภธรรมานนท์

Reported by EndoCAPTURE