



โรงพยาบาลพ란กระต่าย

114 หมู่ 11 ต.พานกระต่าย อ.พานกระต่าย จ.กำแพงเพชร 62110

HN : 000022146

Name : นางบุญชู บัวเฟื่อน

Gender : หญิง

Age : 73 ปี

Operation Date : 13-06-2568 ()

โครงการคัดกรองมะเร็งลำไส้ (Colonoscopy Screening)
Screening Report (EGD)

ENDOSCOPIST

พญ.สุณิชา ศุภธรรมานนท์

ASSISTANTS

N/A

ATTENDENT

OPERATION TIME : -

PLACE :

ENDOSCOPE USED :

BRIEF HISTORY :

INDICATION : Dyspepsia

ANESTHESIA : Topical
LA

MEDICATION : N/A

GASTRIC CONTENT : Clear

FINDINGS:

Oropharynx: Normal

Larynx: Normal

Esophagus: Normal

EG Junction: ulcer

Cardia: Normal

Fundus: Normal

Body: Normal

Incisura: Normal

Antrum: gastritis , food particle

Pylorus: gastritis ,seen mass at pylorus
cannot pass scopy

Duodenal Bulb: Normal

2nd part Duo.: Normal

Duodenum: Normal

Ampulla: Normal

POST-DIAGNOSTIC

GOO

PROCEDURE

GOO

RAPID UREASE TEST : Not Done

COMPLICATION : None Complication

PLAN : N/A



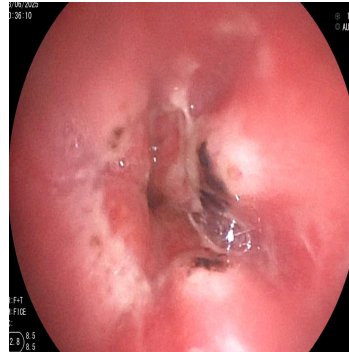

[1]EG Junction



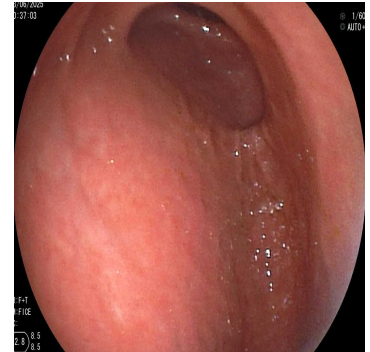

[2]Antrum



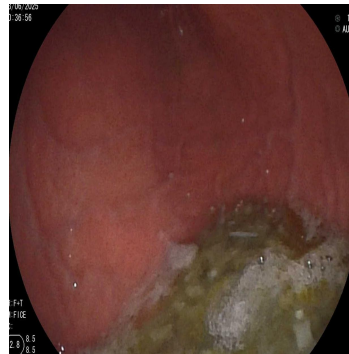

[3]Body



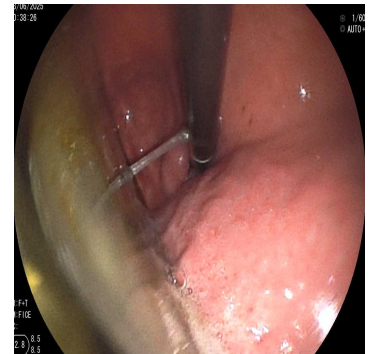

[4]Fundus



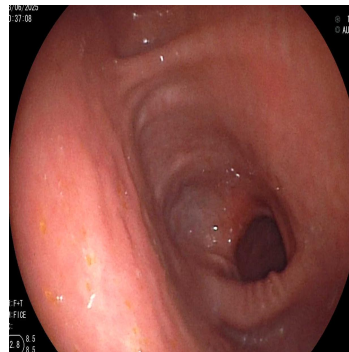

[5]Pylorus



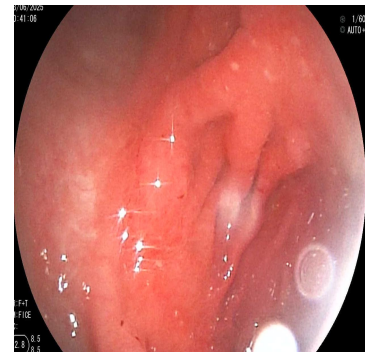

[6]Pylorus



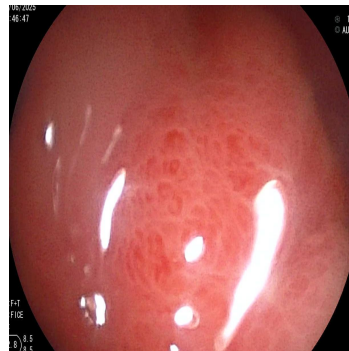

[7]Pylorus



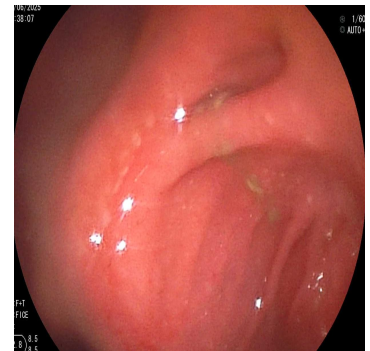

[8]Antrum

Signature _____ พญ.สุณิชา ศุภธรรมานนท์

Reported by EndoCAPTURE