



โรงพยาบาลโพธิ์ประทับช้าง

128 ถ.โพธิ์ประทับช้าง-ไฟฟ้า หมู่ 2 ตำบล/แขวง โพธิ์ประทับช้าง อำเภอ/เขต  
โพธิ์ประทับช้าง จังหวัด พิจิตร 66190

HN : 000006021

Name : นางอำไพ เมืองทอง

Gender : หญิง

Age : 75 ปี

Operation Date : 02-07-2568 (14:29:07)

## โครงการคัดกรองมะเร็งลำไส้ (Colonoscopy Screening)

### Screening Report (Colonoscopy)

#### ENDOSCOPIST

พญ.ทิพย์วรรณ แสงน้อย

#### ASSISTANTS

N/A

#### ATTENDENT

PATIENT IN: 14:29:07

OPERATION TIME : 14:29:07 - 14:50:18 ( 21  
Minutes )

WITHDRAWAL TIME :

INSERTION TIME :

PLACE :

ENDOSCOPE USED : medica SN 00000 [medica]

BRIEF HISTORY :

INDICATION : Fit Positive

ANESTHESIA : IV sedation

MEDICATION : N/A

Boston Bowel Prep Score : A (SUCCESS)

BOWEL PREPARATION : None

TECHNIQUE : None

FINDINGS:

|                      |                                                    |
|----------------------|----------------------------------------------------|
| Anal canal:          | Normal                                             |
| Rectum:              | Normal                                             |
| Sigmoid Colon:       | Normal                                             |
| Descending Colon:    | two polyp nice 2, CSP was<br>done without bleeding |
| Splenic flexure:     | Normal                                             |
| Transverse Colon:    | Normal                                             |
| Hepatic flexure:     | Normal                                             |
| Ascending Colon:     | Normal                                             |
| Appendiceal Orifice: | Normal                                             |
| Cecum:               | Normal                                             |
| Terminal ileum:      | Normal                                             |

POST-DIAGNOSTIC

K635 Colonic polyp

PROCEDURE

4523 Colonoscopy

Polypectomy with Cold snare

COMPLICATION : No Immediate Complication

ESTIMATED BLOOD LOSS : N/A

BLOOD TRANSFUSION : N/A

PLAN : N/A



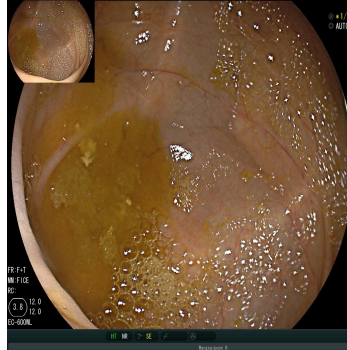

[1]



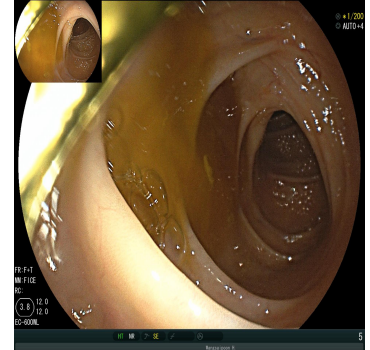

[2]



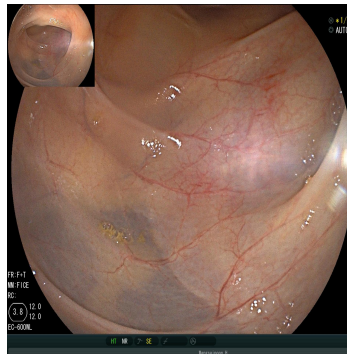

[3]



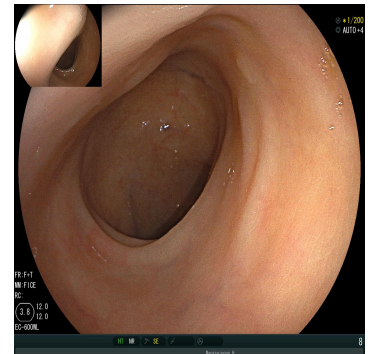

[4]



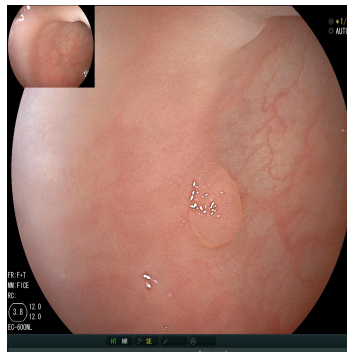

[5]



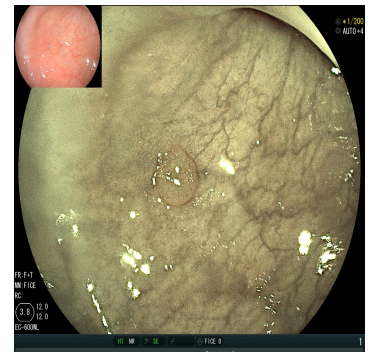

[6]



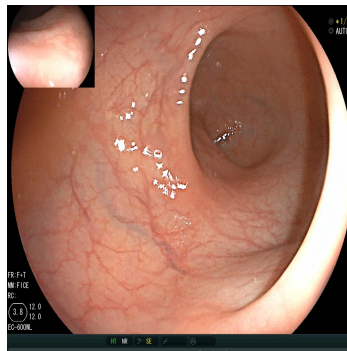

[7]



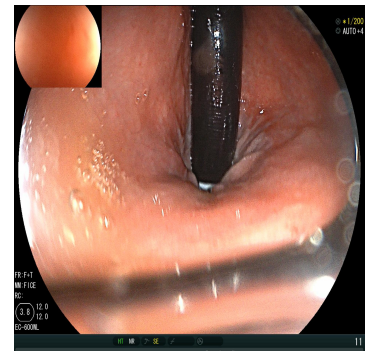

[8]

Signature \_\_\_\_\_ พญ.ทิพย์วรรณ แสงน้อย

Reported by EndoCAPTURE