โรงพยาบาลโพธิ์ประทับช้าง

128 ถ.โพธิ์ประทับช้าง-ไผ่ท่าโพ หมู่ 2 ตำบล/แขวง โพธิ์ประทับช้าง อำเภอ/เขต โพธิ์ประทับช้าง จังหวัด พิจิตร 66190

HN : 000008035

Name : นายพก สิงห์ลอ

Gender : ชาย

Age : 61 ปี

Operation Date : 02-07-2568 (08:58:10)

โครงการคัดกรองมะเร็งลำไส้ (Colonoscopy Screening)

Screening Report (Colonoscopy)

ENDOSCOPIST
พญ.ทิพย์วรรณ แสงน้อย

ASSISTANTS
N/A

ATTENDENT

PATIENT IN: 08:58:10
OPERATION TIME : 08:58:10 - 09:18:25 (20 Minutes)
WITHDRAWAL TIME :
INSERTION TIME :
PLACE :
ENDOSCOPE USED : medica SN 00000 [medica]
BRIEF HISTORY : FITZ +ve
INDICATION : CRC screening
ANESTHESIA : N/A
MEDICATION : N/A
PRE-DIAGNOSTIC :
Boston Bowel Prep Score : -
BOWEL PREPARATION : None
TECHNIQUE : None
FINDINGS:

Anal canal:	**hemorrhoid with nonactive ulcer without bleeding**
Rectum:	**Normal**
Sigmoid Colon:	**Normal**
Descending Colon:	**one polyp nize 1, CSP was done**
Splenic flexure:	**Normal**
Transverse Colon:	**Normal**
Hepatic flexure:	**Normal**
Ascending Colon:	**Normal**
Appendiceal Orifice:	**Normal**
Cecum:	**Normal**
Terminal ileum:	**Normal**

POST-DIAGNOSTIC
K635 Colonic polyp
I842 Internal hemorrhoids without complication
PROCEDURE
4525 Biopsy

COMPLICATION : No Immediate Complication
ESTIMATED BLOOD LOSS : N/A
BLOOD TRANSFUSION : N/A
PLAN : N/A

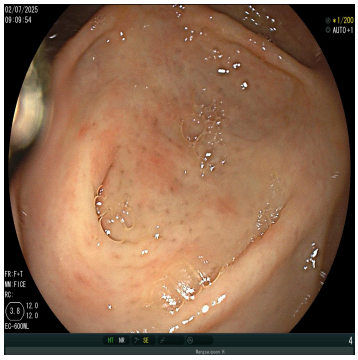
[1]

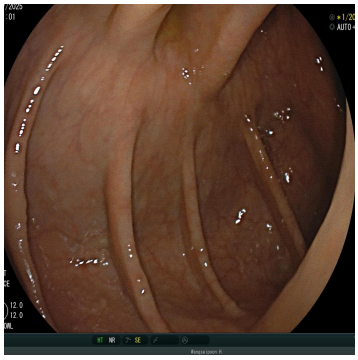
[2]

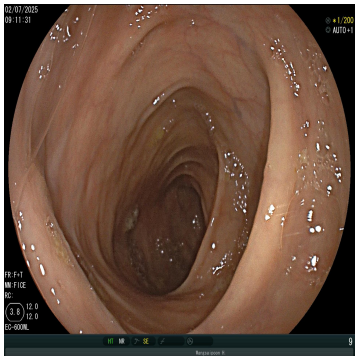
[3]

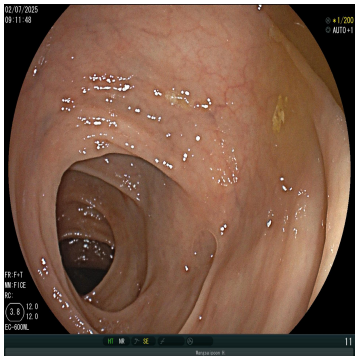
[4]

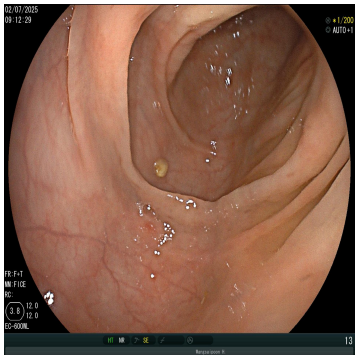
[5]

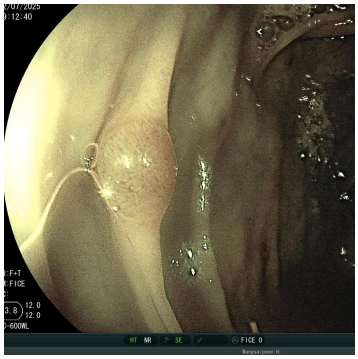
[6]

[7]

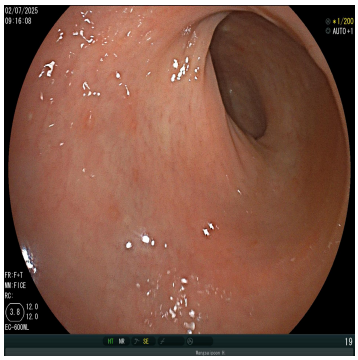
[8]

Signature พญ.ทิพย์วรรณ แสงน้อย **Reported by EndoCAPTURE**

โครงการคัดกรองมะเร็งลำไส้ (Colonoscopy Screening)
Screening Report (Colonoscopy)

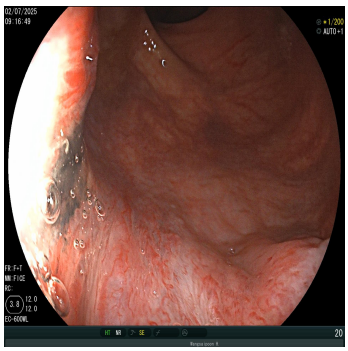

[9]

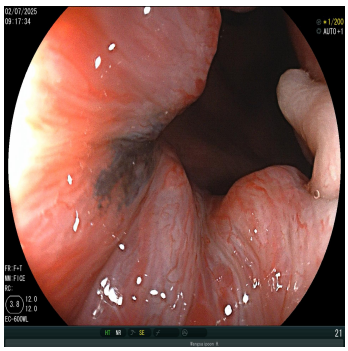

[10]

Signature พญ.ทิพย์วรรณ แสงน้อย Reported by EndoCAPTURE