



โรงพยาบาลโพธิ์ประทับช้าง

128 ถ.โพธิ์ประทับช้าง-ไพศาล หมู่ 2 ตำบล/แขวง โพธิ์ประทับช้าง อำเภอ/เขต
โพธิ์ประทับช้าง จังหวัด พิจิตร 66190

HN : 000018773

Name : นางสาวอุไร แหมมดอนไพร

Gender : หญิง

Age : 62 ปี

Operation Date : 02-07-2568 (08:59:36)

โครงการคัดกรองมะเร็งลำไส้ (Colonoscopy Screening)

Screening Report (Colonoscopy)

ENDOSCOPIST

พญ.อิชฎาพร พานเทียน

ASSISTANTS

N/A

ATTENDENT

PATIENT IN: 08:59:36

OPERATION TIME : 08:59:36 - 09:09:09 (9 Minutes)

WITHDRAWAL TIME :

INSERTION TIME :

PLACE :

ENDOSCOPE USED : medica SN 00000 [medica]

BRIEF HISTORY : FIT test +

INDICATION :

ANESTHESIA : TIVA

MEDICATION : Propofol 40 mg.

Dormicum 1.5 mg.

Fentanyl 25 mcg.

PRE-DIAGNOSTIC : None

Boston Bowel Prep Score : A (SUCCESS)

BOWEL PREPARATION : None

TECHNIQUE : None

FINDINGS:

Anal canal: Normal
Rectum: Normal
Sigmoid Colon: Normal
Descending Colon: Normal
Splenic flexure: Normal
Transverse Colon: Normal
Hepatic flexure: Normal
Ascending Colon: ascending polyp 0.5 cm > polypectomy
Appendiceal Orifice: Normal
Cecum: Normal
Terminal ileum: Normal

POST-DIAGNOSTIC

K635 Colonic polyp

PROCEDURE

4523 Colonoscopy

4542 Polypectomy

SPECIMEN : ascending polyp Bottle

COMPLICATION : No Immediate Complication

ESTIMATED BLOOD LOSS : N/A

BLOOD TRANSFUSION : N/A

PLAN : N/A



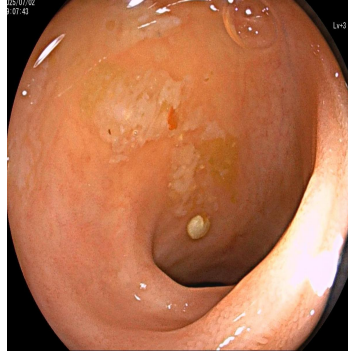

[1]Terminal ileum



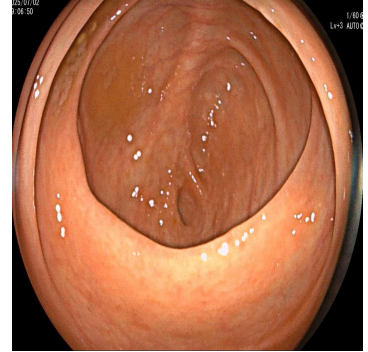

[2]Cecum



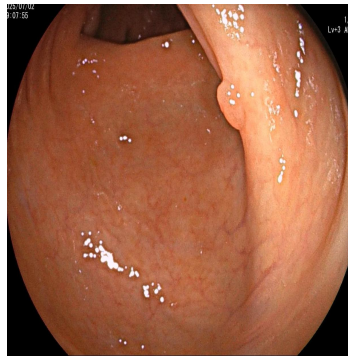

[3]Ascending Colon



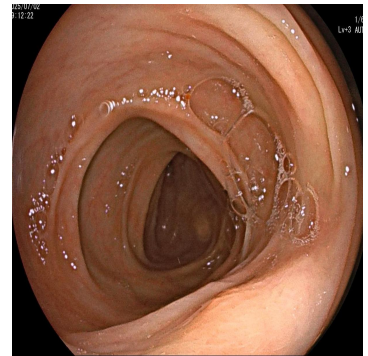

[4]Transverse Colon



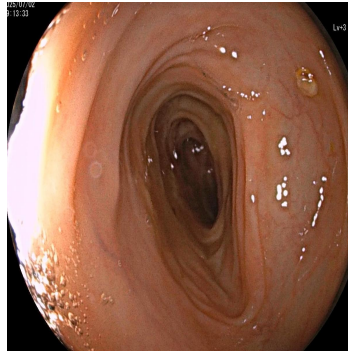

[5]Descending Colon



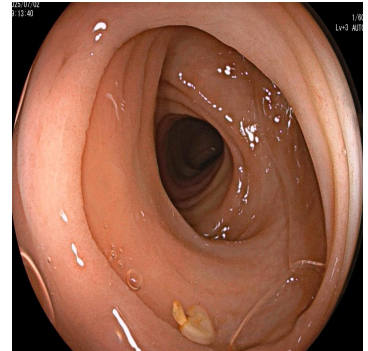

[6]Sigmoid Colon



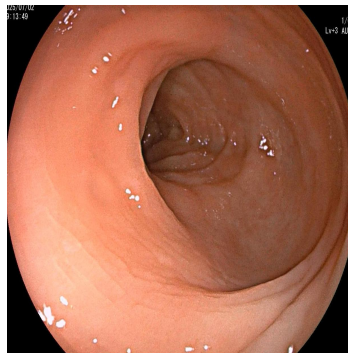

[7]Rectum



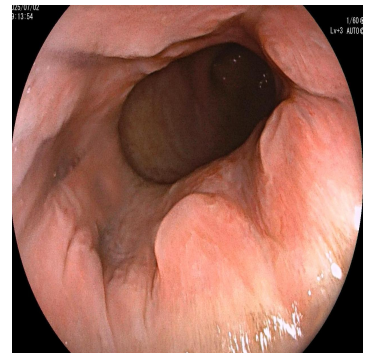

[8]Anal canal

Signature

พญ.อิชฎาพร พานเทียน

Reported by EndoCAPTURE