โรงพยาบาลโพธิ์ประทับช้าง
128 ถ.โพธิ์ประทับช้าง-ไผ่ท่าโพ หมู่ 2 ตำบล/แขวง โพธิ์ประทับช้าง อำเภอ/เขต โพธิ์ประทับช้าง จังหวัด พิจิตร 66190

HN : 000045698
Name : นางสาวทอง น้อยวัด
Gender : หญิง
Age : 64 ปี
Operation Date : 02-07-2568 (14:51:13)

# โครงการคัดกรองมะเร็งลำไส้ (Colonoscopy Screening)
## Screening Report (Colonoscopy)

**ENDOSCOPIST**
นพ.ประทีป จันทร์สิงห์

**ASSISTANTS**
N/A

**ATTENDENT**

**PATIENT IN:** 14:51:13
**OPERATION TIME :** 14:51:13 - 15:15:55 ( 24 Minutes )
**WITHDRAWAL TIME :**
**INSERTION TIME :**
**PLACE :**
**ENDOSCOPE USED :** medica SN 00000 [medica]
**BRIEF HISTORY :**
**INDICATION :**
**ANESTHESIA :** IV sedation
**MEDICATION :** Propofol 100 mg.
Dormicum 1.5 mg.
Fentanyl 50 mcg.
**Boston Bowel Prep Score :** A (**SUCCESS**)
**BOWEL PREPARATION :** None
**TECHNIQUE :** None
**FINDINGS:**

| | |
|---|---|
| Anal canal: | **Normal** |
| Rectum: | **Normal** |
| Sigmoid Colon: | **Normal** |
| Descending Colon: | **Normal** |
| Splenic flexure: | **Normal** |
| Transverse Colon: | **Normal** |
| Hepatic flexure: | **Normal** |
| Ascending Colon: | **small poyp ตืด แล้ว หาไม่เจอ** |
| Appendiceal Orifice: | **Normal** |
| Cecum: | **Normal** |
| Terminal ileum: | **Normal** |

**POST-DIAGNOSTIC**
K635 Colonic polyp
**PROCEDURE**
4523 Colonoscopy
4542 Polypectomy

**COMPLICATION :** No Immediate Complication
**ESTIMATED BLOOD LOSS :** N/A
**BLOOD TRANSFUSION :** N/A
**PLAN :** N/A

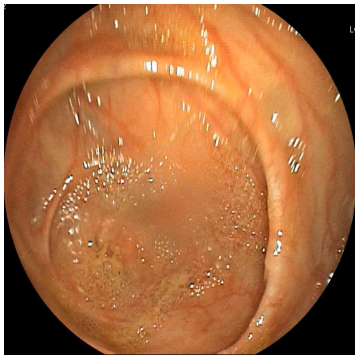
[1]

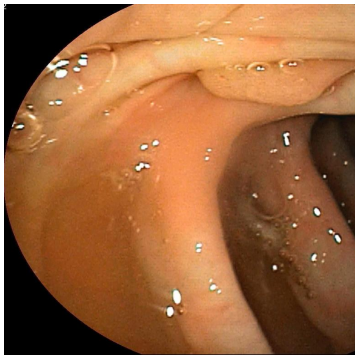
[2]

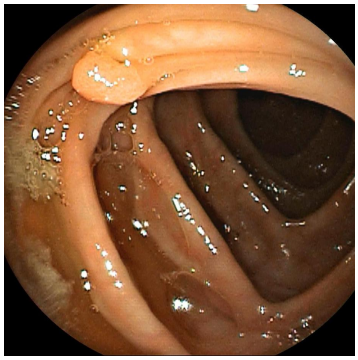
[3]

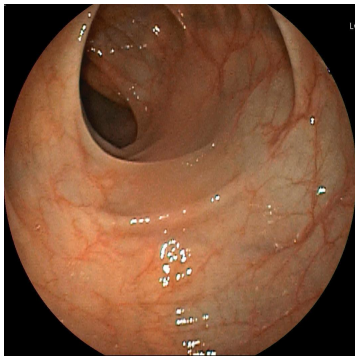
[4]

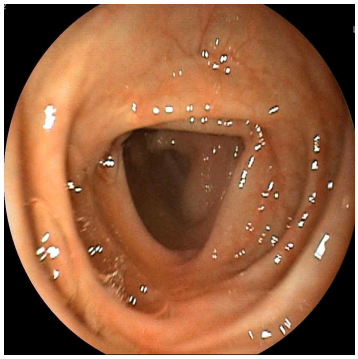
[5]

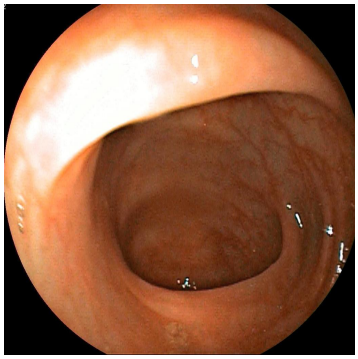
[6]

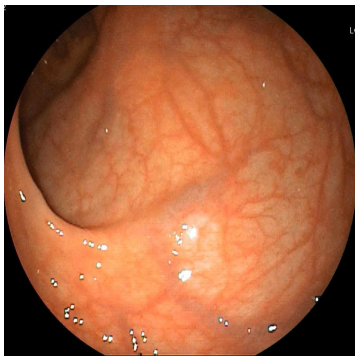
[7]

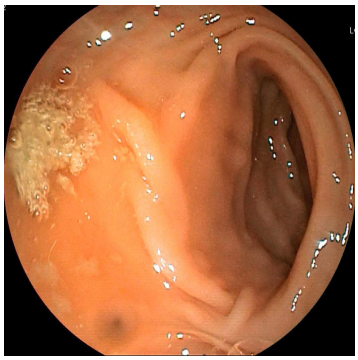
[8]

**Signature** นพ.ประทีป จันทร์สิงห์ **Reported by EndoCAPTURE**