



โรงพยาบาลโพธิ์ประทับช้าง

128 ถ.โพธิ์ประทับช้าง-ไฟฟ้าโพ หมู่ 2 ตำบล/แขวง โพธิ์ประทับช้าง อำเภอ/เขต
โพธิ์ประทับช้าง จังหวัด พิจิตร 66190

HN : 000072801

Name : นางกมล เกิดมณฑา

Gender : หญิง

Age : 61 ปี

Operation Date : 02-07-2568 (10:22:10)

โครงการคัดกรองมะเร็งลำไส้ (Colonoscopy Screening)

Screening Report (Colonoscopy)

ENDOSCOPIST

พญ.อิชฎาพร พานเทียน

ASSISTANTS

N/A

ATTENDENT

PATIENT IN: 10:22:10

OPERATION TIME : 10:22:10 - 10:48:47 (26
Minutes)

WITHDRAWAL TIME :

INSERTION TIME :

PLACE :

ENDOSCOPE USED : medica SN 00000 [medica]

BRIEF HISTORY :

INDICATION :

ANESTHESIA : TIVA

MEDICATION : Propofol 130 mg.

Dormicum 1.5 mg.

Fentanyl 25 mcg.

Boston Bowel Prep Score : B (SUCCESS)

BOWEL PREPARATION : None

TECHNIQUE : CO2 Sufflation

FINDINGS:

Anal canal:

Normal

Rectum:

Normal

Sigmoid Colon:

small polyp > hot snare
polypectomy

Descending Colon:

polyp 0.6 cm > hot snare
polypectomy + clipping x
2

Splenic flexure:

Normal

Transverse Colon:

Normal

Hepatic flexure:

Normal

Ascending Colon:

Normal

Appendiceal Orifice:

Normal

Cecum:

Normal

Terminal ileum:

Normal

POST-DIAGNOSTIC

K635 Colonic polyp

PROCEDURE

4523 Colonoscopy

Polypectomy with Hot snare Hemoclip 2 pcs.

SPECIMEN : descending polyp , sigmoid polyp
Bottle

COMPLICATION : No Immediate Complication

ESTIMATED BLOOD LOSS : N/A

BLOOD TRANSFUSION : N/A

PLAN : N/A



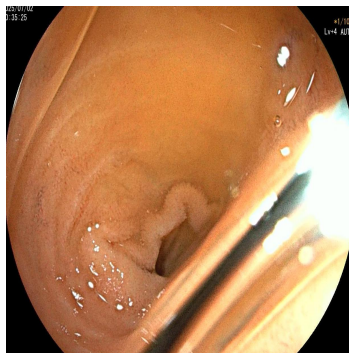

[1]Terminal ileum



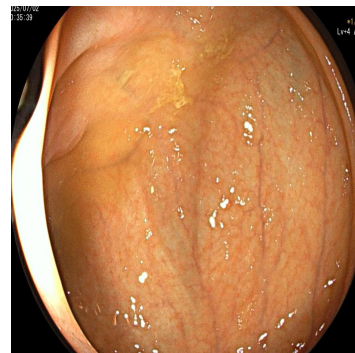

[2]Cecum



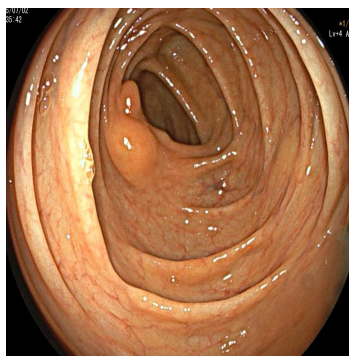

[3]Ascending Colon



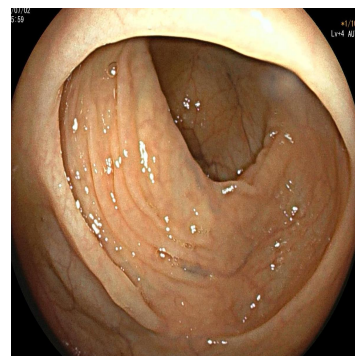

[4]Transverse Colon



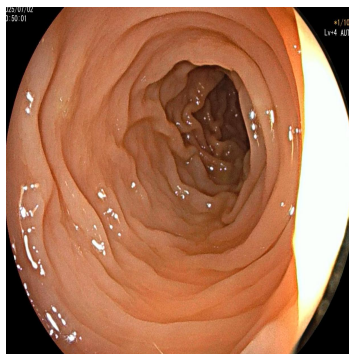

[5]Descending Colon



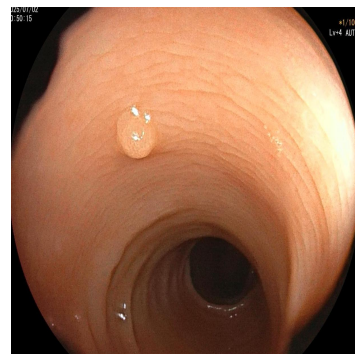

[6]Sigmoid Colon



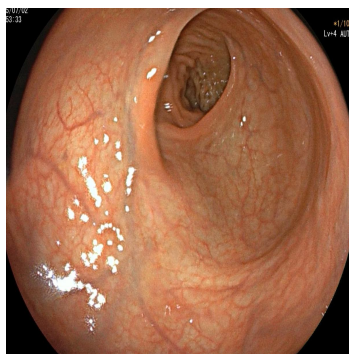

[7]Rectum



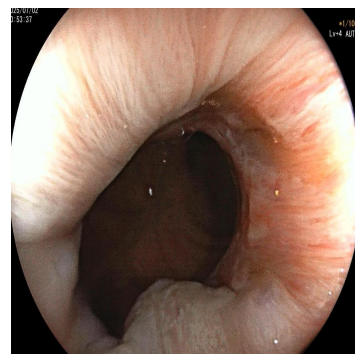

[8]Anal canal

Signature

พญ.อิชฎาพร พานเทียน

Reported by EndoCAPTURE