



โรงพยาบาลสามง่าม

104 ทางหลวงชนบท พิจิตร 3096 ตำบล  
กำแพงดิน อำเภอสามง่าม พิจิตร 66140

HN : 000000159

Name : นางเบญจรัตน์ บุญคำ

Age : 01-01-1970 ( 55 ปี )

Operation Date : 10-04-2568 09:23:03

Treatment Coverage :

AN :

Gender: Female

Location :

โครงการคัดกรองมะเร็งลำไส้

(Colonoscopy Screening)

Screening Report (Colonoscopy)

#### ENDOSCOPIST

นพ.ปวีร์ ทองอาจรณ์

#### ASSISTANTS

N/A

#### ATTENDENT

PATIENT IN: 09:23:03

OPERATION TIME : 09:23:03 - 09:36:05 ( 13  
Minutes )

WITHDRAWAL TIME :

INSERTION TIME :

PLACE :

ENDOSCOPE USED : medica SN 00000 [medica]

BRIEF HISTORY : Fit Positive

INDICATION : Fit Positive

ANESTHESIA : IV sedation

MEDICATION : N/A

PRE-DIAGNOSTIC : Fit Positive

BOWEL PREPARATION : Good

TECHNIQUE : None

#### FINDINGS:

|                      |                      |
|----------------------|----------------------|
| Anal canal:          | Internal hemorrhoids |
| Rectum:              | Normal               |
| Sigmoid Colon:       | Normal               |
| Descending Colon:    | Normal               |
| Splenic flexure:     | Normal               |
| Transverse Colon:    | Normal               |
| Hepatic flexure:     | Normal               |
| Ascending Colon:     | Normal               |
| Appendiceal Orifice: | Normal               |
| Cecum:               | Normal               |
| Terminal ileum:      | Normal               |

#### POST-DIAGNOSTIC

I842 Internal hemorrhoids without  
complication

#### PROCEDURE

4523 Colonoscopy

COMPLICATION : No Immediate Complication

ESTIMATED BLOOD LOSS : N/A

BLOOD TRANSFUSION : N/A

PLAN : N/A



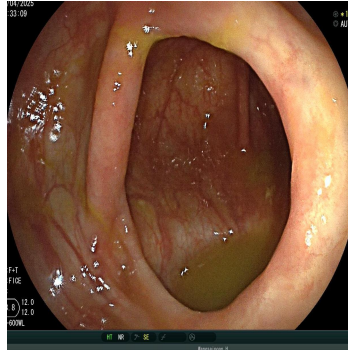

[1]



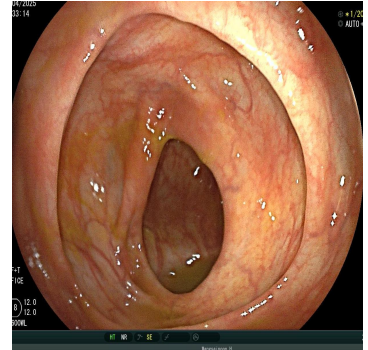

[2]



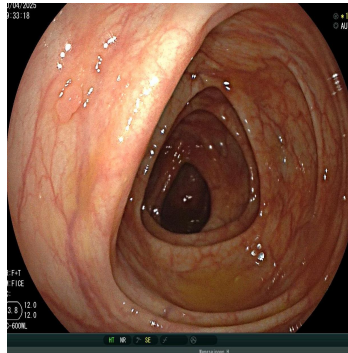

[3]



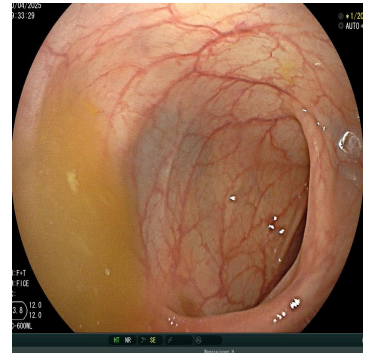

[4]



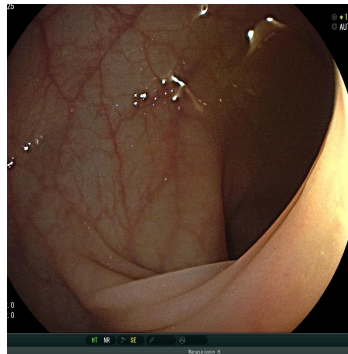

[5]



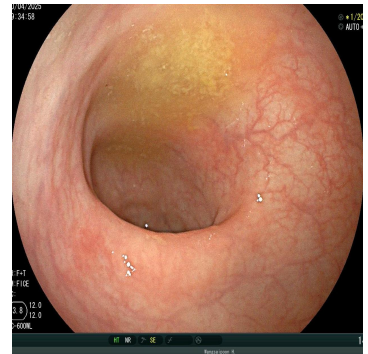

[6]



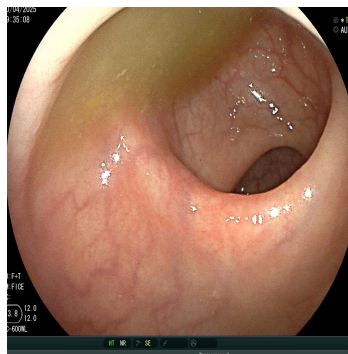

[7]



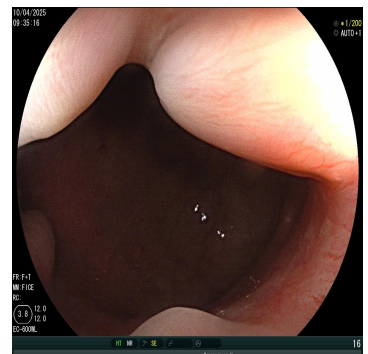

[8]

Signature \_\_\_\_\_ นพ.ปวีร์ ทองอาจรณ์

Reported by EndoCAPTURE