



โรงพยาบาลสามง่าม

HN : 000002738

AN :

104 ทางหลวงชนบท พิจิตร 3096 ตำบล
กำแพงดิน อำเภอสามง่าม พิจิตร 66140

Name : นางสมจิตร มากเมือง

Gender: Female

Age : 01-01-1960 (65 ปี)

Location :

โครงการคัดกรองมะเร็งลำไส้

Operation Date : 10-04-2568 15:17:25

(Colonoscopy Screening)

Treatment Coverage :

Screening Report (Colonoscopy)

ENDOSCOPIST

พญ.อิชฎาพร พานเทียน

ASSISTANTS

N/A

ATTENDENT

PATIENT IN: 15:17:25

OPERATION TIME : 15:17:25 - 15:30:24 (12 Minutes)

WITHDRAWAL TIME :

INSERTION TIME :

PLACE : Station 1

ENDOSCOPE USED : medica SN 00000 [medica]

BRIEF HISTORY :

INDICATION : Fit Positive

ANESTHESIA : IV sedation

MEDICATION : Propofol 30 mg.

Dormicum 1 mg.

Fentanyl 50 mcg.

BOWEL PREPARATION : Excellent swiff

TECHNIQUE : CO2 Sufflation

FINDINGS:

Anal canal:	Normal
Rectum:	Normal
Sigmoid Colon:	Normal
Descending Colon:	Normal
Splenic flexure:	Normal
Transverse Colon:	Normal
Hepatic flexure:	Normal
Ascending Colon:	Normal
Appendiceal Orifice:	Normal
Cecum:	Normal
Terminal ileum:	Normal

POST-DIAGNOSTIC

Normal Colonoscopy

PROCEDURE

4523 Colonoscopy

COMPLICATION : No Immediate Complication

ESTIMATED BLOOD LOSS : N/A

BLOOD TRANSFUSION : N/A

PLAN : N/A



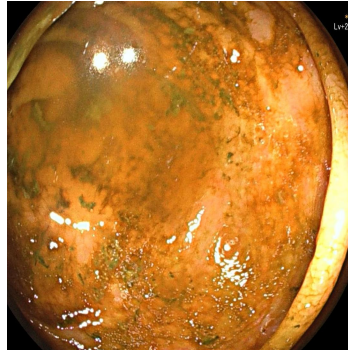

[1]Cecum



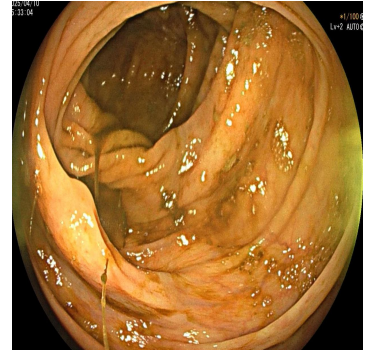

[2]Ascending Colon



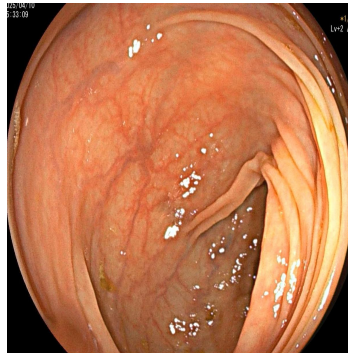

[3]Hepatic flexure



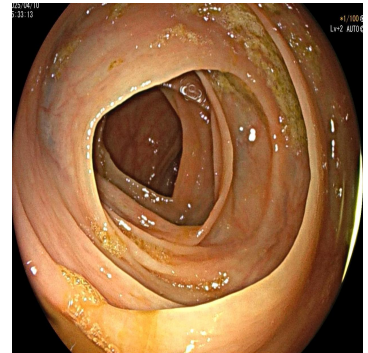

[4]Transverse Colon



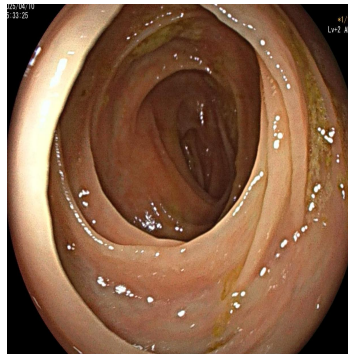

[5]Descending Colon



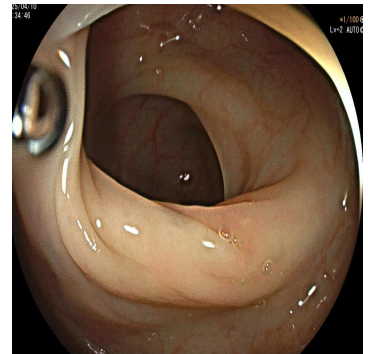

[6]Sigmoid Colon



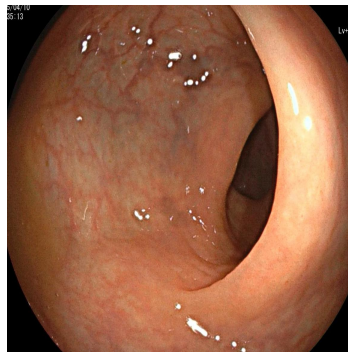

[7]Rectum



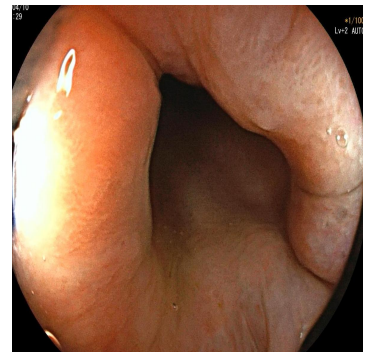

[8]Anal canal

Signature

พญ.อิชฎาพร พานเทียน

Reported by EndoCAPTURE