



โรงพยาบาลสามข่าม

104 ทางหลวงชนบท พิจิตร 3096 ตำบล  
กำแพงดิน อำเภอสามข่าม พิจิตร 66140

HN : 000004317

Name : นายสิทธิเดช ประคำ

Age : 01-01-1964 ( 61 ปี )

Operation Date : 10-04-2568 08:46:14

Treatment Coverage :

AN :

Gender: Male

Location :

โครงการคัดกรองมะเร็งลำไส้

(Colonoscopy Screening)

Screening Report (Colonoscopy)

#### ENDOSCOPIST

พญกัญญ์วรรณ แสงน้อย

#### ASSISTANTS

N/A

#### ATTENDENT

PATIENT IN: 08:46:14

OPERATION TIME : 08:46:14 - 09:31:14 ( 45  
Minutes )

WITHDRAWAL TIME :

INSERTION TIME :

PLACE : Station 1

ENDOSCOPE USED : medica SN 00000 [medica]

BRIEF HISTORY : colonic polyp

INDICATION : Surveillance colonoscopy

ANESTHESIA : IV sedation

MEDICATION : Propofol 70 mg.  
Dormicum 1 mg.

PRE-DIAGNOSTIC :

BOWEL PREPARATION : Poor

TECHNIQUE : None

FINDINGS:

Anal canal: Normal

Rectum: Normal

Sigmoid Colon: Normal

Descending Colon: Normal

Splenic flexure: Normal

Transverse Colon: Normal

Hepatic flexure: Normal

Ascending Colon: two hyperplastic polyp  
size 0.3 cm, not Bx

Appendiceal Orifice: Normal

Cecum: Normal

Terminal ileum: Normal

POST-DIAGNOSTIC

K635 Colonic polyp

plan colonoscopy next 3 m. due to poor bowel

prep

PROCEDURE

COMPLICATION : None Complication

ESTIMATED BLOOD LOSS : N/A

BLOOD TRANSFUSION : N/A

PLAN : N/A



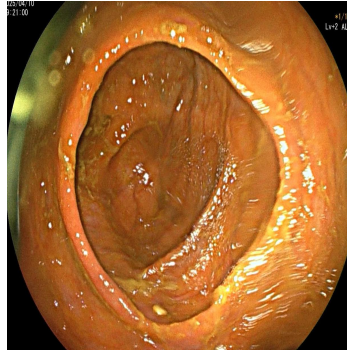

[1]



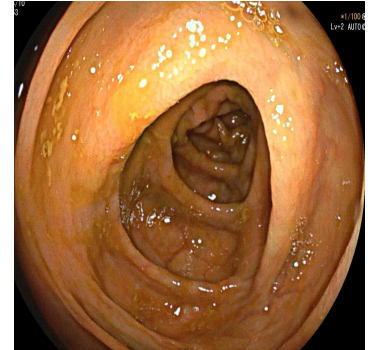

[2]



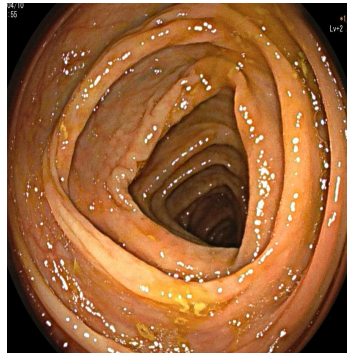

[3]



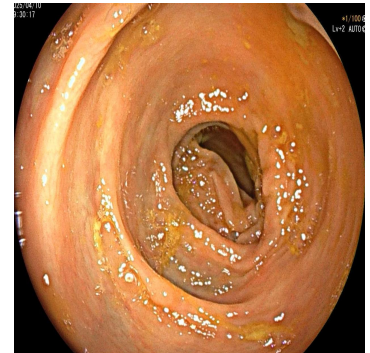

[4]



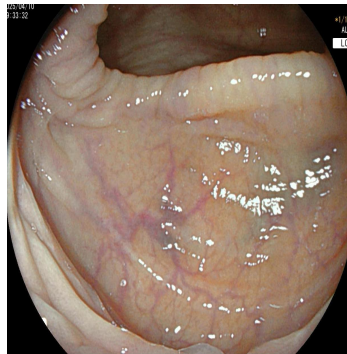

[5]



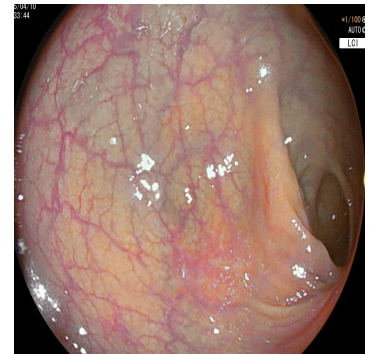

[6]



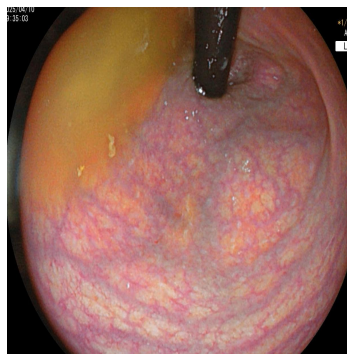

[7]

Signature \_\_\_\_\_ พญกัญญ์วรรณ แสงน้อย

Reported by EndoCAPTURE