



โรงพยาบาลสามข่าม

HN : 000004643

AN :

104 ทางหลวงชนบท พิจิตร 3096 ตำบล  
กำแพงดิน อำเภอสามข่าม พิจิตร 66140

Name : นางกุลหลาบ คำทิม  
Age : 01-01-1959 ( 66 ปี )

Gender: Female  
Location :

โครงการคัดกรองมะเร็งลำไส้  
(Colonoscopy Screening)

Operation Date : 10-04-2568 14:42:42  
Treatment Coverage :

Screening Report (Colonoscopy)

#### ENDOSCOPIST

นพ.ประทีป จันทรสิงห์

#### ASSISTANTS

N/A

#### ATTENDENT

PATIENT IN: 14:42:42

OPERATION TIME : 14:42:42 - 14:51:30 ( 8 Minutes )

WITHDRAWAL TIME :

INSERTION TIME :

PLACE : Station02

ENDOSCOPE USED : medica SN 00000 [medica]

BRIEF HISTORY :

INDICATION :

ANESTHESIA : N/A

MEDICATION : Propofol 10 mg.

Dormicum 1 mg.

Fentanyl 25 mcg.

BOWEL PREPARATION : Excellent

TECHNIQUE : CO2 Sufflation

FINDINGS:

|                      |        |
|----------------------|--------|
| Anal canal:          | Normal |
| Rectum:              | Normal |
| Sigmoid Colon:       | Normal |
| Descending Colon:    | Normal |
| Splenic flexure:     | Normal |
| Transverse Colon:    | Normal |
| Hepatic flexure:     | Normal |
| Ascending Colon:     | Normal |
| Appendiceal Orifice: | Normal |
| Cecum:               | Normal |
| Terminal ileum:      | Normal |

POST-DIAGNOSTIC

fit +

PROCEDURE

4523 Colonoscopy

COMPLICATION : None Complication

ESTIMATED BLOOD LOSS : N/A

BLOOD TRANSFUSION : N/A

PLAN : N/A



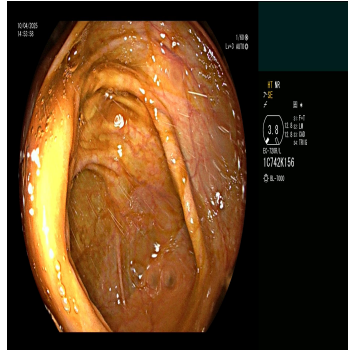

[1]Cecum



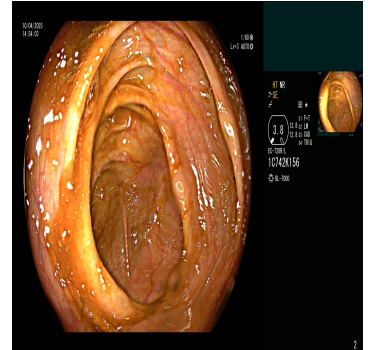

[2]Cecum



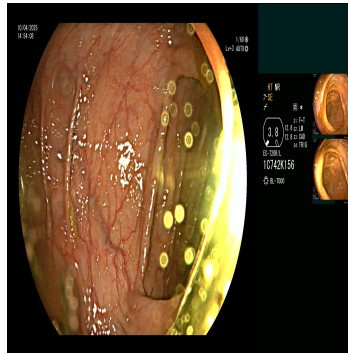

[3]Ascending Colon



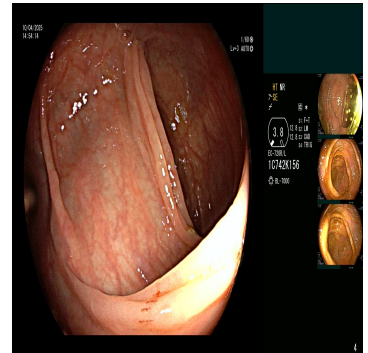

[4]Transverse Colon



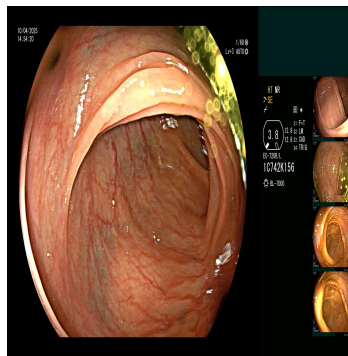

[5]Descending Colon



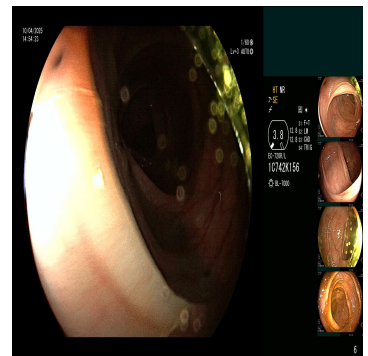

[6]



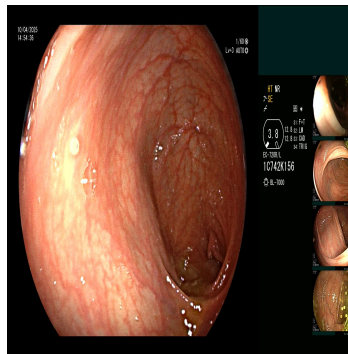

[7]Splenic flexure



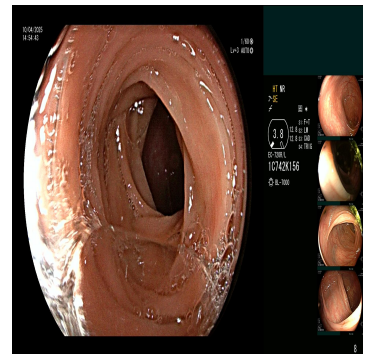

[8]Transverse Colon

Signature \_\_\_\_\_ นพ.ประทีป จันทรสิงห์

Reported by EndoCAPTURE

