



โรงพยาบาลสามข่าม

104 ทางหลวงชนบท พิจิตร 3096 ตำบล
กำแพงดิน อำเภอสามข่าม พิจิตร 66140

HN : 000011115

Name : นางมาลี บุญเยี่ยม
Age : 01-01-1965 (60 ปี)

AN :

Gender: Female
Location :

โครงการคัดกรองมะเร็งลำไส้
(Colonoscopy Screening)

Operation Date : 10-04-2568 14:33:19
Treatment Coverage :

Screening Report (Colonoscopy)

ENDOSCOPIST

พญ.ทิพย์วรรณ แสงน้อย

ASSISTANTS

N/A

ATTENDENT

PATIENT IN: 14:33:19

OPERATION TIME : 14:33:19 - 15:13:16 (39
Minutes)

WITHDRAWAL TIME :

INSERTION TIME :

PLACE : Station 1

ENDOSCOPE USED : medica SN 00000 [medica]

BRIEF HISTORY :

INDICATION : CRC screening
Fit Positive

ANESTHESIA : IV sedation

MEDICATION : Propofol 100 mg.
Dormicum 1 mg.
Fentanyl 50 mcg.

BOWEL PREPARATION : Fair

TECHNIQUE : None

FINDINGS:

Anal canal:	Normal
Rectum:	Normal
Sigmoid Colon:	Normal
Descending Colon:	Normal
Splenic flexure:	Normal
Transverse Colon:	Normal
Hepatic flexure:	Normal
Ascending Colon:	Normal
Appendiceal Orifice:	Normal
Cecum:	Normal
Terminal ileum:	Normal

POST-DIAGNOSTIC

Normal Colonoscopy

PROCEDURE

4523 Colonoscopy

COMPLICATION : None Complication

ESTIMATED BLOOD LOSS : N/A

BLOOD TRANSFUSION : N/A

PLAN : N/A



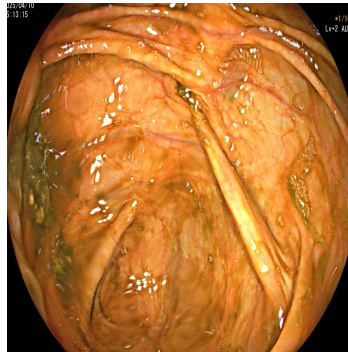

[1]



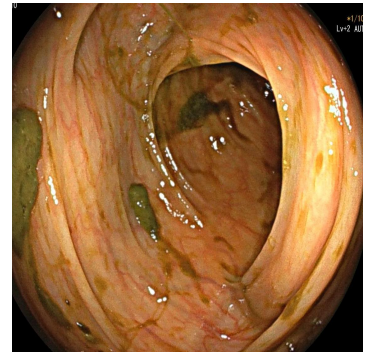

[2]



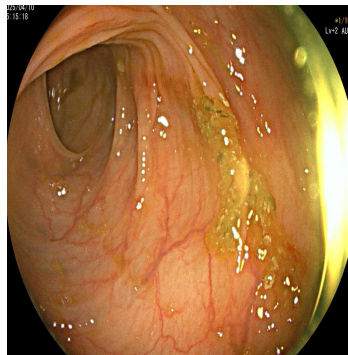

[3]



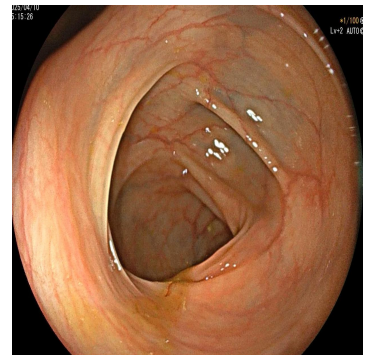

[4]



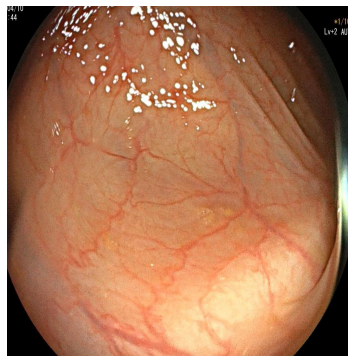

[5]



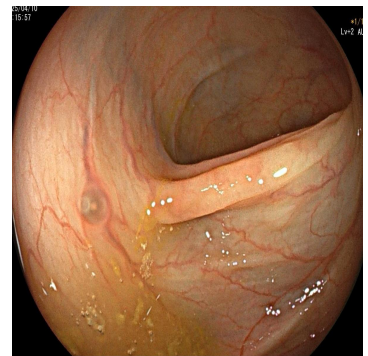

[6]



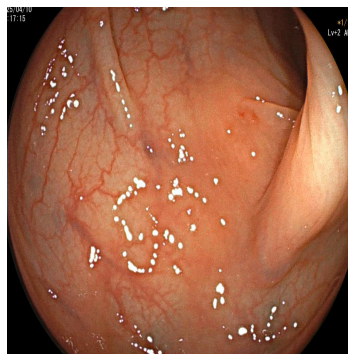

[7]



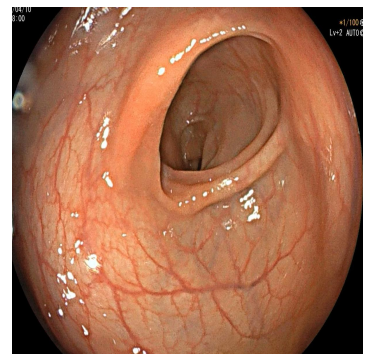

[8]

Signature _____ พญ.ทิพย์วรรณ แสงน้อย

Reported by EndoCAPTURE