



โรงพยาบาลสุราษฎร์ธานี

168 ม.3 ต.ด่านซ้าย อ.ด่านซ้าย จ.เลย
42120

HN : 000012554

Name : นางปณิตดา ชมภูน้อย

Age : 01-01-1966 (59 ปี)

Operation Date : 10-04-2568 12:27:43

Treatment Coverage :

AN :

Gender: Female

Location :

โครงการคัดกรองมะเร็งลำไส้

(Colonoscopy Screening)

Screening Report (Colonoscopy)

ENDOSCOPIST

พญ.ทิพย์วรรณ แสงน้อย

ASSISTANTS

N/A

ATTENDENT

PATIENT IN: 12:27:43

OPERATION TIME : 12:27:43 - 13:07:24 (39
Minutes)

WITHDRAWAL TIME :

INSERTION TIME :

PLACE : Station 1

ENDOSCOPE USED : medica SN 00000 [medica]

BRIEF HISTORY :

INDICATION :

ANESTHESIA : IV sedation

MEDICATION : Propofol 80 mg.

Dormicum 1 mg.

Pethidine 50 mg.

BOWEL PREPARATION : Fair

TECHNIQUE : None

FINDINGS:

Anal canal: Normal

Rectum: Normal

Sigmoid Colon: Normal

Descending Colon: one polyp NICE 1 3 mm.
CSP was done. 1 hemoclip
was used. polyp was left >
no patho

Splenic flexure: Normal

Transverse Colon: Normal

Hepatic flexure: Normal

Ascending Colon: Normal

Appendiceal Orifice: Normal

Cecum: Normal

Terminal ileum: Normal

POST-DIAGNOSTIC

K635 Colonic polyp

PROCEDURE

4523 Colonoscopy

4542 Polypectomy

Hemoclip 1 pcs.

COMPLICATION : None Complication

ESTIMATED BLOOD LOSS : N/A

BLOOD TRANSFUSION : N/A

PLAN : N/A



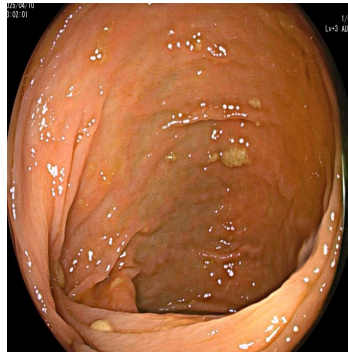

[1]



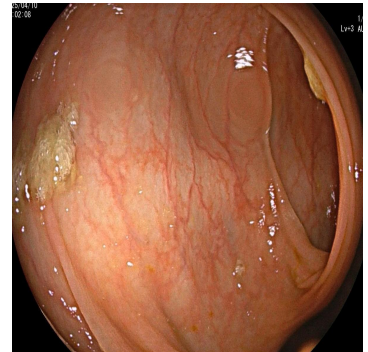

[2]



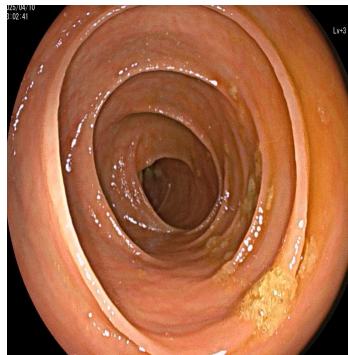

[3]



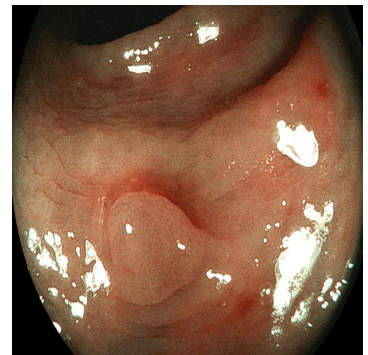

[4]



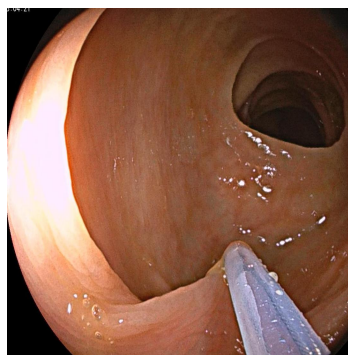

[5]



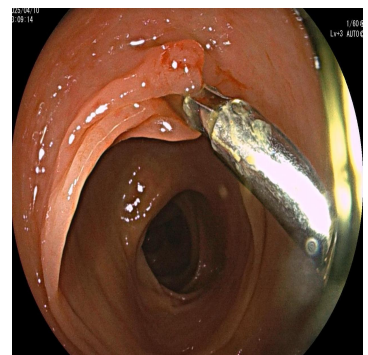

[6]



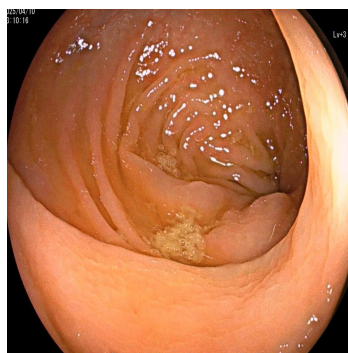

[7]



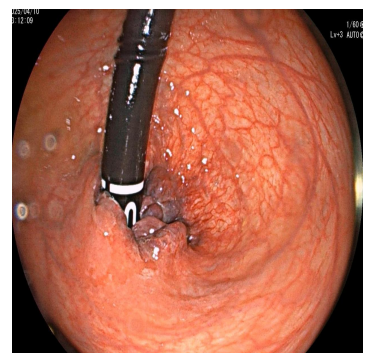

[8]

Signature

พญ.ทิพย์วรรณ แสงน้อย

Reported by EndoCAPTURE