



โรงพยาบาลสามง่าม

HN : 000013648

AN :

104 ทางหลวงชนบท พิจิตร 3096 ตำบล
กำแพงดิน อำเภอสามง่าม พิจิตร 66140

Name : นางบุญสม แจ่มจำรัส

Gender: Female

Age : 01-01-1956 (69 ปี)

Location :

โครงการคัดกรองมะเร็งลำไส้

Operation Date : 10-04-2568 12:12:53

(Colonoscopy Screening)

Treatment Coverage :

Screening Report (Colonoscopy)

ENDOSCOPIST

ASSISTANTS

ATTENDENT

นพ.ธิตวัฒน์ เพชรกี

N/A

PATIENT IN: 12:12:53

OPERATION TIME : 12:12:53 - 12:24:47 (11
Minutes)

WITHDRAWAL TIME :

INSERTION TIME :

PLACE : Station 1

ENDOSCOPE USED : medica SN 00000 [medica]

BRIEF HISTORY :

INDICATION : CRC screening

ANESTHESIA : N/A

MEDICATION : Propofol 30 mg.

Dormicum 1 mg.

Fentanyl 25 mcg.

BOWEL PREPARATION : Fair

TECHNIQUE : None

FINDINGS:

Anal canal:	Normal
Rectum:	Normal
Sigmoid Colon:	Normal
Descending Colon:	Normal
Splenic flexure:	Normal
Transverse Colon:	few diverticulosis
Hepatic flexure:	Normal
Ascending Colon:	Normal
Appendiceal Orifice:	Normal
Cecum:	Normal
Terminal ileum:	Normal

POST-DIAGNOSTIC

K573 Diverticulitis/Diverticulosis/Diverticulum
PROCEDURE

4523 Colonoscopy

COMPLICATION : None Complication

ESTIMATED BLOOD LOSS : N/A

BLOOD TRANSFUSION : N/A

PLAN : N/A



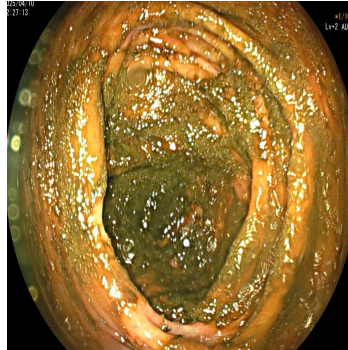

[1]Cecum



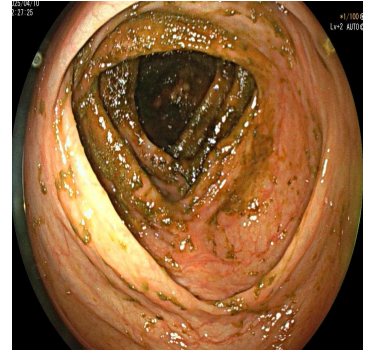

[2]Ascending Colon



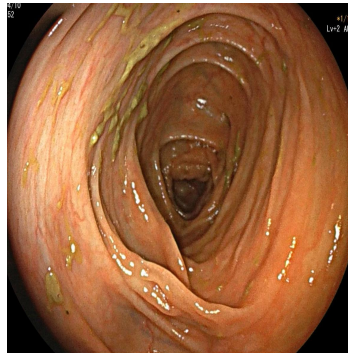

[3]Transverse Colon



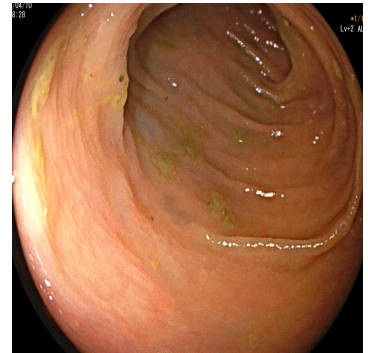

[4]Descending Colon



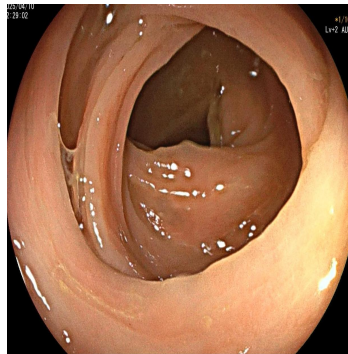

[5]Sigmoid Colon



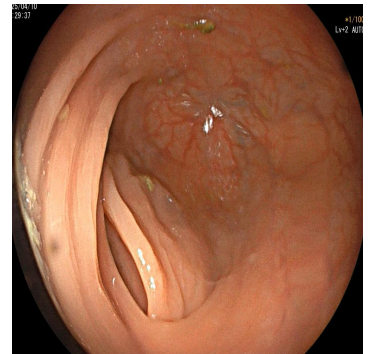

[6]Rectum



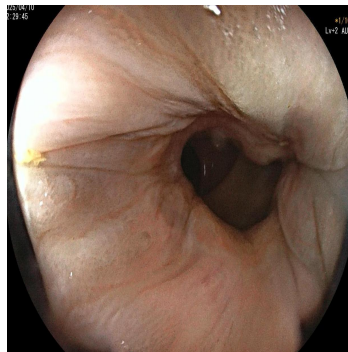

[7]Anal canal

Signature

นพ.ธิตวัฒน์ เพชรกี

นพ.ธิตวัฒน์ เพชรกี

Reported by EndoCAPTURE