



โรงพยาบาลสามง่าม

104 ทางหลวงชนบท พิจิตร 3096 ตำบล
กำแพงดิน อำเภอสามง่าม พิจิตร 66140

HN : 000016362

Name : นางราตรี เพ็ชรคง
Age : 01-01-1954 (71 ปี)

Operation Date : 10-04-2568 14:55:28

Treatment Coverage :

AN :

Gender: Female
Location :

โครงการคัดกรองมะเร็งลำไส้
(Colonoscopy Screening)

Screening Report (Colonoscopy)

ENDOSCOPIST

พญ.อิชฎาพร พานเทียน

ASSISTANTS

N/A

ATTENDENT

PATIENT IN: 14:55:28

OPERATION TIME : 14:55:28 - 15:01:15 (5 Minutes)

WITHDRAWAL TIME :

INSERTION TIME :

PLACE :

ENDOSCOPE USED : medica SN 00000 [medica]

BRIEF HISTORY :

INDICATION : Fit Positive

ANESTHESIA : IV sedation

MEDICATION : Propofol 30 mg.

Dormicum 1 mg.

Fentanyl 25 mcg.

BOWEL PREPARATION : Excellent swift

TECHNIQUE : CO2 Sufflation

FINDINGS:

Anal canal:	Normal
Rectum:	Normal
Sigmoid Colon:	Normal
Descending Colon:	Normal
Splenic flexure:	Normal
Transverse Colon:	few diverticulum
Hepatic flexure:	few diverticulum
Ascending Colon:	few diverticulum
Appendiceal Orifice:	Normal
Cecum:	Normal
Terminal ileum:	Normal

POST-DIAGNOSTIC

Rt side diverticulosis

PROCEDURE

4523 Colonoscopy

COMPLICATION : No Immediate Complication

ESTIMATED BLOOD LOSS : N/A

BLOOD TRANSFUSION : N/A

PLAN : N/A



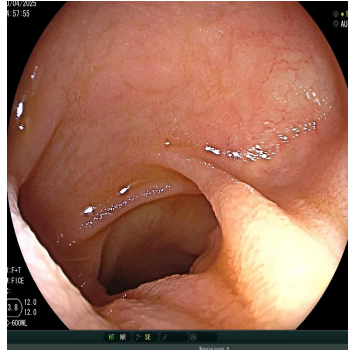

[1]Terminal ileum



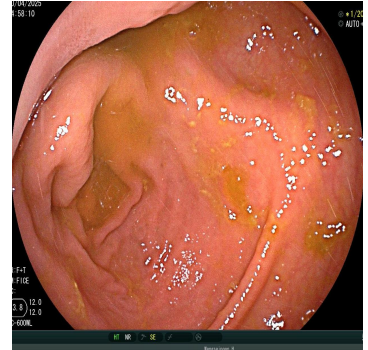

[2]Cecum



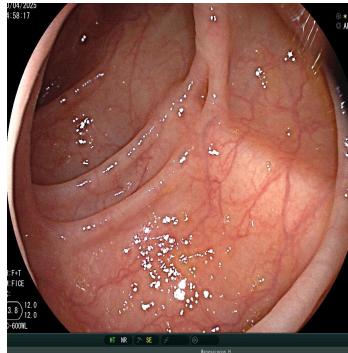

[3]Hepatic flexure



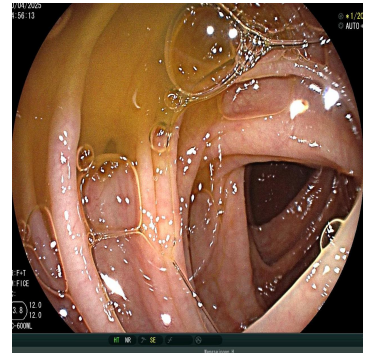

[4]Splenic flexure



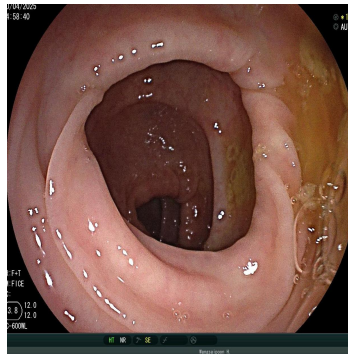

[5]Descending Colon



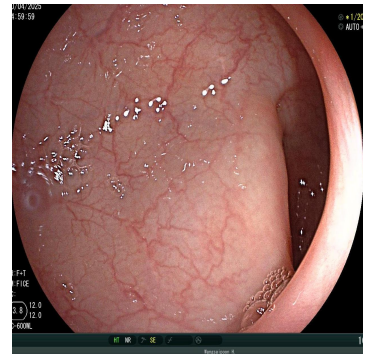

[6]Sigmoid Colon



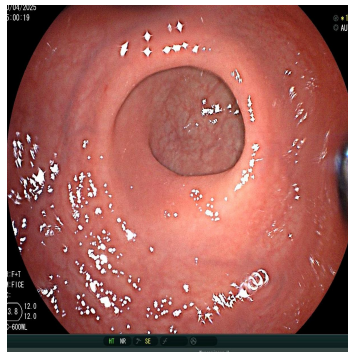

[7]Rectum



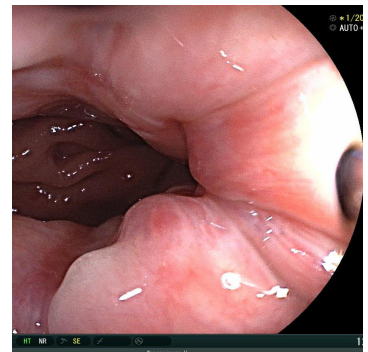

[8]Anal canal

Signature _____ พญ.อิชฎาพร พานเทียน

Reported by EndoCAPTURE