



โรงพยาบาลสามขั้ว

104 ทางหลวงชนบท พิจิตร 3096 ตำบล
กำแพงดิน อำเภอสามขั้ว พิจิตร 66140

HN : 000026118

Name : นายเฉลิม อ่อนเพ็ชร

Age : 01-01-1955 (70 ปี)

Operation Date : 10-04-2568 11:09:59

Treatment Coverage :

AN :

Gender: Male

Location :

โครงการคัดกรองมะเร็งลำไส้

(Colonoscopy Screening)

Screening Report (Colonoscopy)

ENDOSCOPIST

นพ.ปวีร์ ทองอาจรณ์

ASSISTANTS

N/A

ATTENDENT

PATIENT IN: 11:09:59

OPERATION TIME : 11:09:59 - 11:21:00 (11
Minutes)

WITHDRAWAL TIME :

INSERTION TIME :

PLACE :

ENDOSCOPE USED : medica SN 00000 [medica]

BRIEF HISTORY : Fit Positive

INDICATION : Fit Positive

ANESTHESIA : IV sedation

MEDICATION : Propofol 60 mg.

Dormicum 1 mg.

Fentanyl 50 mcg.

PRE-DIAGNOSTIC : Fit Positive

BOWEL PREPARATION : Good

TECHNIQUE : None

FINDINGS:

Anal canal:

Internal hemorrhoids

Rectum:

Normal

Sigmoid Colon:

Normal

Descending Colon:

Normal

Splenic flexure:

Normal

Transverse Colon:

pedunculated polyp NICE
II 1 cm --> hot snare
polypectomy was done

Hepatic flexure:

Normal

Ascending Colon:

Normal

Appendiceal Orifice:

Normal

Cecum:

Normal

Terminal ileum:

Normal

POST-DIAGNOSTIC

K635 Colonic polyp

I842 Internal hemorrhoids without
complication

PROCEDURE

4523 Colonoscopy

4542 Polypectomy

COMPLICATION : No Immediate Complication

ESTIMATED BLOOD LOSS : N/A

BLOOD TRANSFUSION : N/A

PLAN : N/A



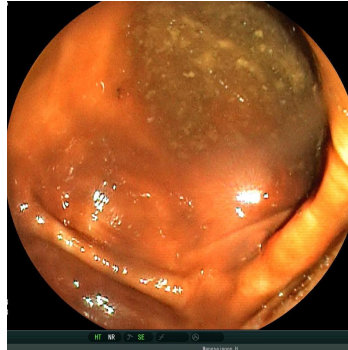

[1]



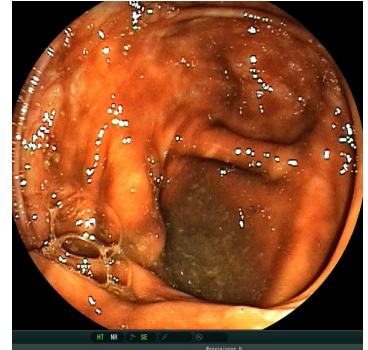

[2]



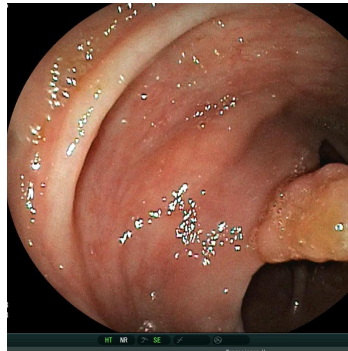

[3]



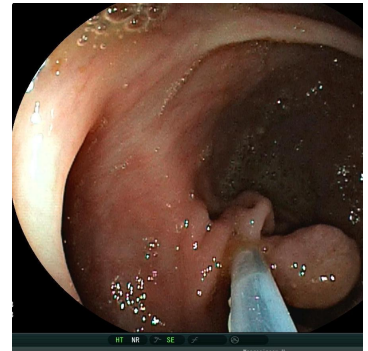

[4]



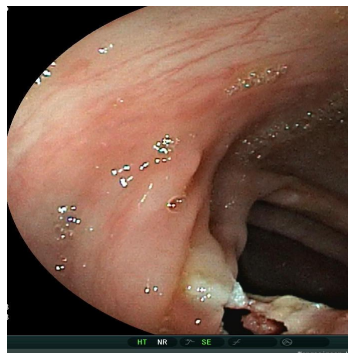

[5]



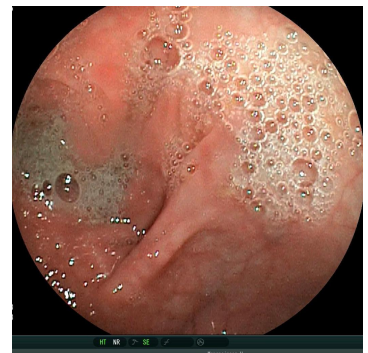

[6]



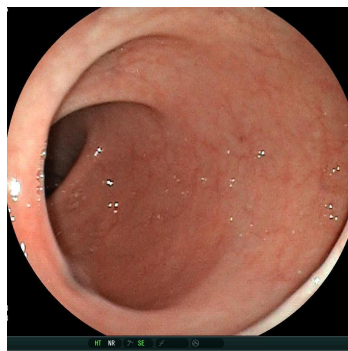

[7]



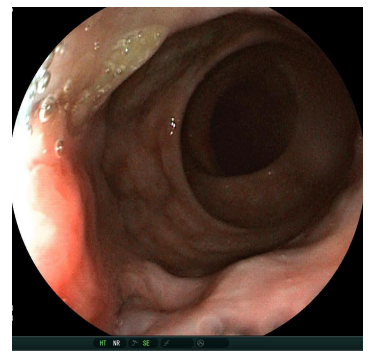

[8]

Signature

✓

นพ.ปวีร์ ทองอาจรณ์

Reported by EndoCAPTURE