



โรงพยาบาลสุราษฎร์ธานี

168 ม.3 ต.ด่านซ้าย อ.ด่านซ้าย จ.เลย  
42120

HN : 000026118

Name : นายเฉลิม อ่อนเพ็ช

Age : 01-01-1955 ( 70 ปี )

Operation Date : 10-04-2568 11:09:59

Treatment Coverage :

AN :

Gender: Male

Location :

โครงการคัดกรองมะเร็งลำไส้

(Colonoscopy Screening)

Screening Report (Colonoscopy)

#### ENDOSCOPIST

นพ.ปวีร์ ทองอาจรณ์

#### ASSISTANTS

N/A

#### ATTENDENT

PATIENT IN: 11:09:59

OPERATION TIME : 11:09:59 - 11:21:00 ( 11  
Minutes )

WITHDRAWAL TIME :

INSERTION TIME :

PLACE :

ENDOSCOPE USED : medica SN 00000 [medica]

BRIEF HISTORY : Fit Positive

INDICATION : Fit Positive

ANESTHESIA : IV sedation

MEDICATION : Propofol 60 mg.

Dormicum 1 mg.

Fentanyl 50 mcg.

PRE-DIAGNOSTIC : Fit Positive

BOWEL PREPARATION : Good

TECHNIQUE : None

#### FINDINGS:

Anal canal: Internal hemorrhoids  
Rectum: Normal  
Sigmoid Colon: Normal  
Descending Colon: Normal  
Splenic flexure: Normal  
Transverse Colon: pedunculated polyp NICE  
II 1 cm --> hot snare  
polypectomy was done

Hepatic flexure: Normal

Ascending Colon: Normal

Appendiceal Orifice: Normal

Cecum: Normal

Terminal ileum: Normal

#### POST-DIAGNOSTIC

K635 Colonic polyp

I842 Internal hemorrhoids without  
complication

#### PROCEDURE

4523 Colonoscopy

4542 Polypectomy

SPECIMEN : pedunculated polyp NICE II 1 cm at  
transverse colon 1 Bottle

COMPLICATION : No Immediate Complication

ESTIMATED BLOOD LOSS : 1 ml.

BLOOD TRANSFUSION : N/A

PLAN : N/A



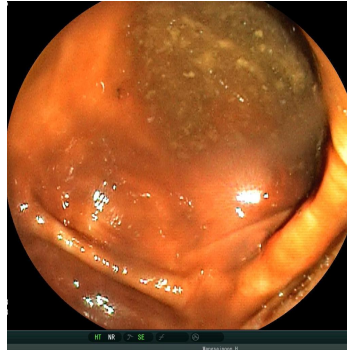

[1]



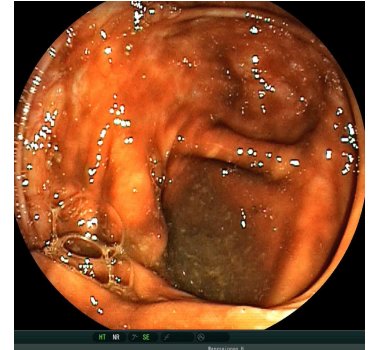

[2]



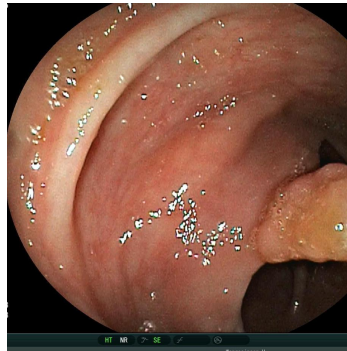

[3]



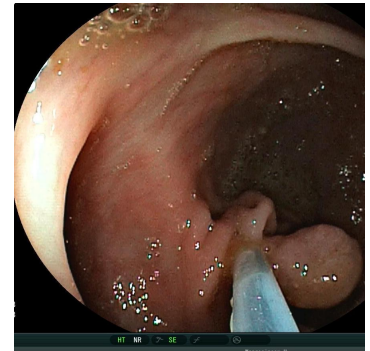

[4]



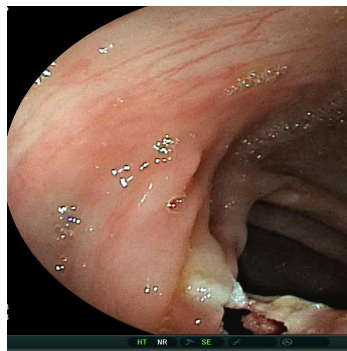

[5]



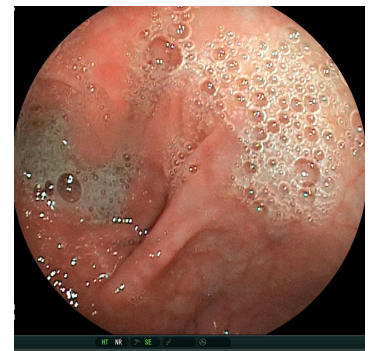

[6]



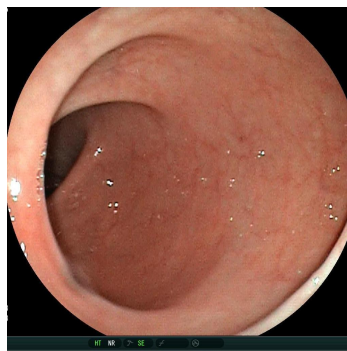

[7]



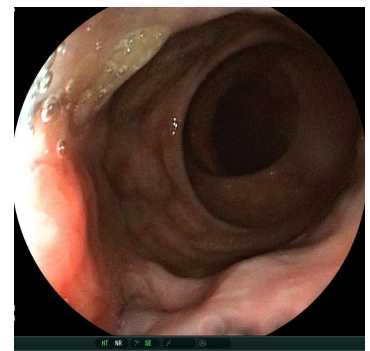

[8]

Signature

✓

นพ.ปวีร์ ทองอาจรณ์

Reported by EndoCAPTURE