



โรงพยาบาลสามง่าม

HN : 000027966

AN :

104 ทางหลวงชนบท พิจิตร 3096 ตำบล
กำแพงดิน อำเภอสามง่าม พิจิตร 66140

Name : นางละม้าย สุขสวัสดิ์
Age : 01-01-1954 (71 ปี)

Gender: Female
Location :

โครงการคัดกรองมะเร็งลำไส้
(Colonoscopy Screening)

Operation Date : 10-04-2568 15:39:55
Treatment Coverage :

Screening Report (Colonoscopy)

ENDOSCOPIST

ASSISTANTS

ATTENDENT

พญ.ทิพย์วรรณ แสงน้อย

N/A

PATIENT IN: 15:39:55

OPERATION TIME : 15:39:55 - 15:51:18 (11
Minutes)

WITHDRAWAL TIME :

INSERTION TIME :

PLACE : Station02

ENDOSCOPE USED : medica SN 00000 [medica]

BRIEF HISTORY :

INDICATION : Fit Positive

ANESTHESIA : IV sedation

MEDICATION : Propofol 40 mg.
Dormicum 2 mg.
Fentanyl 50 mcg.

BOWEL PREPARATION : Fair

TECHNIQUE : None

FINDINGS:

Anal canal: 3 hyperplastic polyp, no
Bx due to low risk CA

Rectum: Normal

Sigmoid Colon: Normal

Descending Colon: Normal

Splenic flexure: Normal

Transverse Colon: Normal

Hepatic flexure: Normal

Ascending Colon: Normal

Appendiceal Orifice: Normal

Cecum: Normal

Terminal ileum: Normal

POST-DIAGNOSTIC

Normal Colonoscopy

PROCEDURE

4523 Colonoscopy

COMPLICATION : None Complication

ESTIMATED BLOOD LOSS : N/A

BLOOD TRANSFUSION : N/A

PLAN : N/A



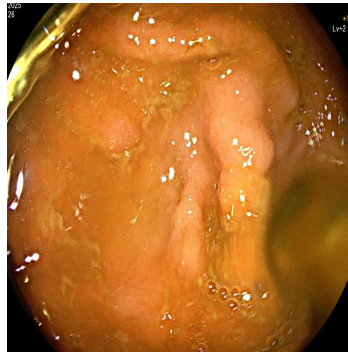

[1]



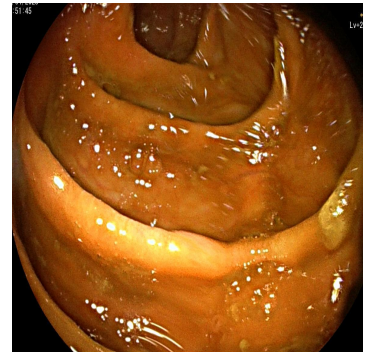

[2]



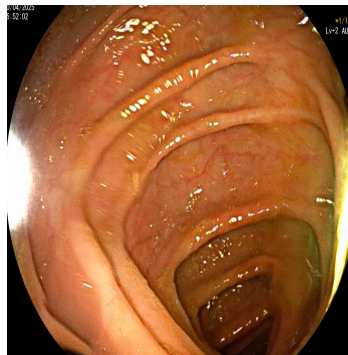

[3]



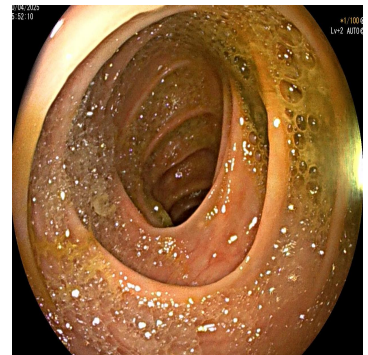

[4]



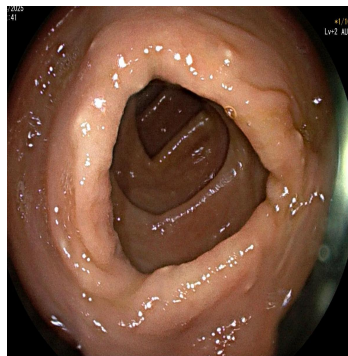

[5]



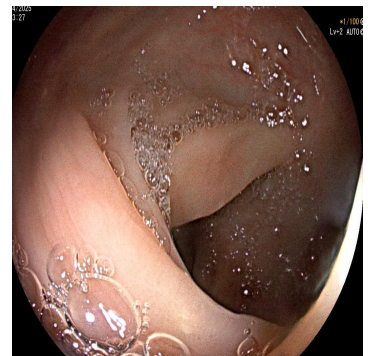

[6]



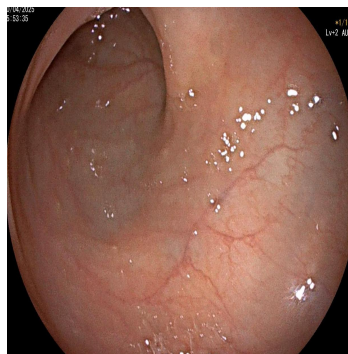

[7]



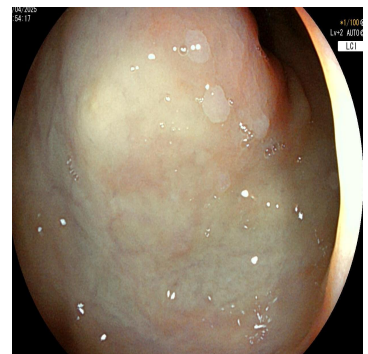

[8]

Signature

พญ.ทิพย์วรรณ แสงน้อย

พญ.ทิพย์วรรณ แสงน้อย

Reported by EndoCAPTURE