



โรงพยาบาลสามข้าม

104 ทางหลวงชนบท พิจิตร 3096 ตำบล
กำแพงดิน อำเภอสามข้าม พิจิตร 66140

HN : 000032021

Name : นายประเสริฐ แจ้งธรรมมา

Age : 01-01-1962 (63 ปี)

Operation Date : 10-04-2568 13:37:07

Treatment Coverage :

AN :

Gender: Male

Location :

โครงการคัดกรองมะเร็งลำไส้

(Colonoscopy Screening)

Screening Report (Colonoscopy)

ENDOSCOPIST

นพ.ธิตินันท์ เพชรลี

ASSISTANTS

N/A

ATTENDENT

PATIENT IN: 13:37:07

OPERATION TIME : 13:37:07 - 14:46:49 (69
Minutes)

WITHDRAWAL TIME :

INSERTION TIME :

PLACE :

ENDOSCOPE USED : medica SN 00000 [medica]

BRIEF HISTORY :

INDICATION : CRC screening

ANESTHESIA : IV sedation

MEDICATION : Propofol 50 mg.

Dormicum 1 mg.

Fentanyl 50 mcg.

BOWEL PREPARATION : Good

TECHNIQUE : None

FINDINGS:

Anal canal:

Normal

Rectum:

Normal

Sigmoid Colon:

pedunculated polyp 0.5
cm s/p polypectomy

Descending Colon:

pedunculated polyp 0.5
cm /p polypectomy

Splenic flexure:

Normal

Transverse Colon:

few sessile polyp s/p
polypectomy

Hepatic flexure:

Normal

Ascending Colon:

few diverticulosis, few
sessile colonic polyp s/p
polypectomy

Appendiceal Orifice: edematous without
inflammation at
appendiceal orifice

Cecum:

Normal

Terminal ileum:

N/A

POST-DIAGNOSTIC

K635 Colonic polyp

PROCEDURE

4542 Polypectomy

4523 Colonoscopy

Hemoclip 1 pcs.

SPECIMEN : ascending, transverse, descending,
sigmoid 4 Bottle

COMPLICATION : None Complication

ESTIMATED BLOOD LOSS : N/A

BLOOD TRANSFUSION : N/A

PLAN : N/A



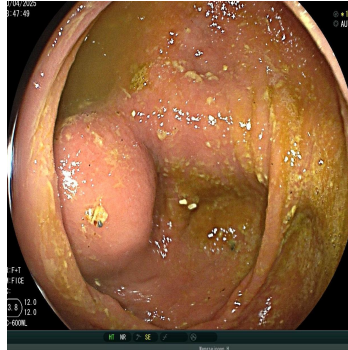

[1]Cecum



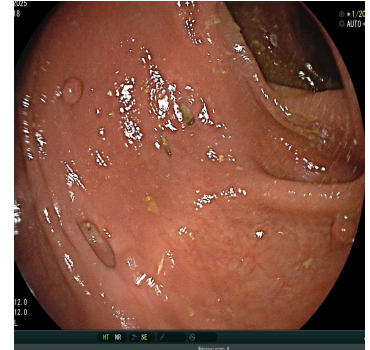

[2]Ascending Colon



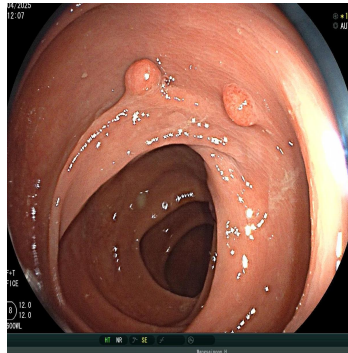

[3]Transverse Colon



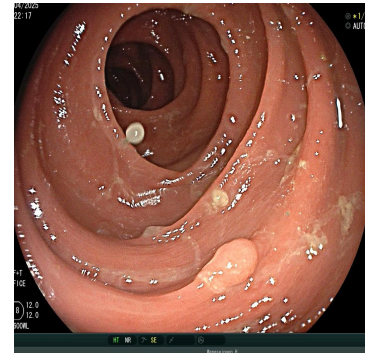

[4]Descending Colon



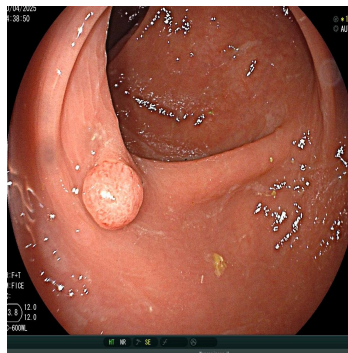

[5]Sigmoid Colon



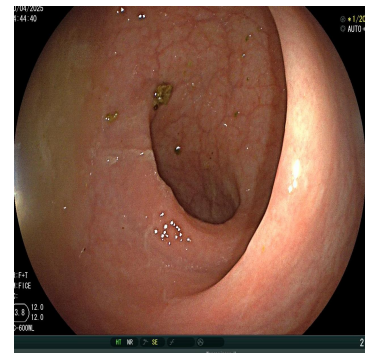

[6]Rectum



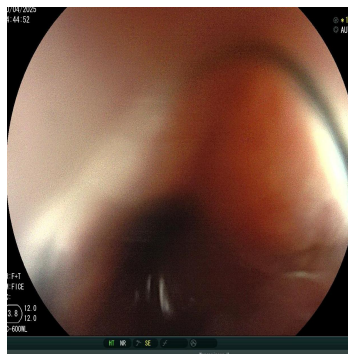

[7]Anal canal

Signature _____ นพ.ธิตินันท์ เพชรลี

Reported by EndoCAPTURE