



โรงพยาบาลสามข่าม

104 ทางหลวงชนบท พิจิตร 3096 ตำบล
กำแพงดิน อำเภอสามข่าม พิจิตร 66140

HN : 000045939

Name : นายมงคล บุตรเกตุ

Age : 01-01-1964 (61 ปี)

Operation Date : 10-04-2568 12:05:31

Treatment Coverage :

AN :

Gender: Male

Location :

โครงการคัดกรองมะเร็งลำไส้

(Colonoscopy Screening)

Screening Report (Colonoscopy)

ENDOSCOPIST

นพ.ปวีร์ ทองอาจรณ

ASSISTANTS

N/A

ATTENDENT

PATIENT IN: 12:05:31

OPERATION TIME : 12:05:31 - 12:13:11 (7 Minutes)

WITHDRAWAL TIME :

INSERTION TIME :

PLACE :

ENDOSCOPE USED : medica SN 00000 [medica]

BRIEF HISTORY : Fit Positive

INDICATION : Fit Positive

ANESTHESIA : IV sedation

MEDICATION : Propofol 40 mg.

Dormicum 1 mg.

Fentanyl 50 mcg.

PRE-DIAGNOSTIC : Fit Positive

BOWEL PREPARATION : Good

TECHNIQUE : None

FINDINGS:

Anal canal:	Internal hemorrhoids
Rectum:	Normal
Sigmoid Colon:	Normal
Descending Colon:	Normal
Splenic flexure:	Normal
Transverse Colon:	Normal
Hepatic flexure:	Normal
Ascending Colon:	Normal
Appendiceal Orifice:	Normal
Cecum:	Normal
Terminal ileum:	Normal

POST-DIAGNOSTIC

I842 Internal hemorrhoids without complication

PROCEDURE

4523 Colonoscopy

COMPLICATION : No Immediate Complication

ESTIMATED BLOOD LOSS : N/A

BLOOD TRANSFUSION : N/A

PLAN : N/A



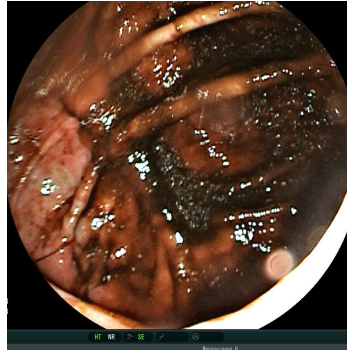

[1]



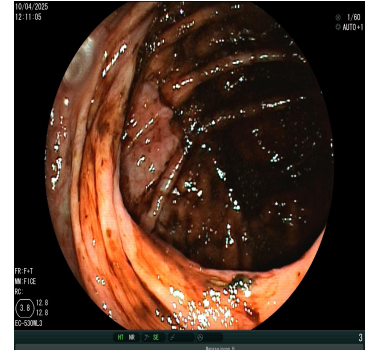

[2]



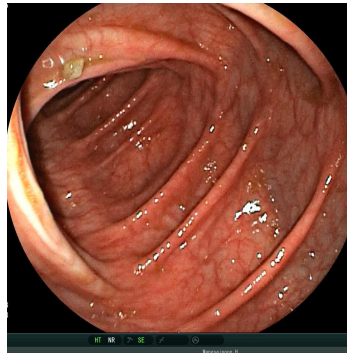

[3]



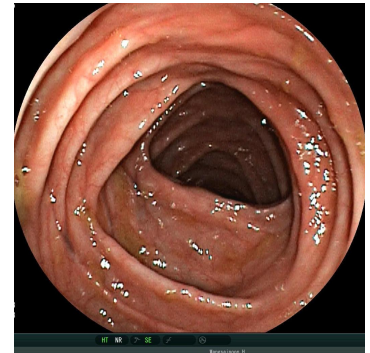

[4]



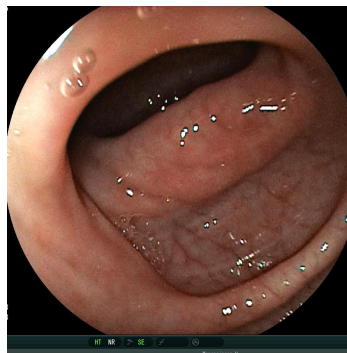

[5]



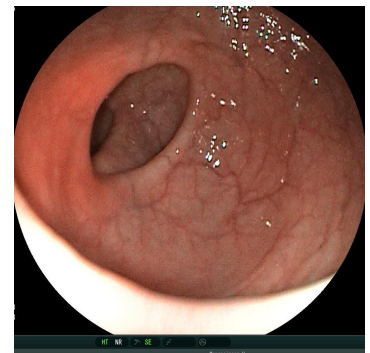

[6]



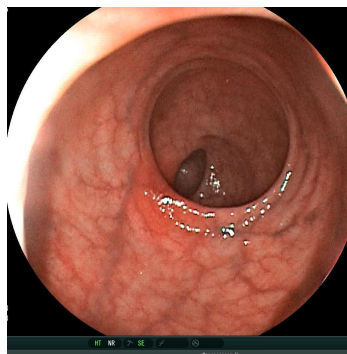

[7]



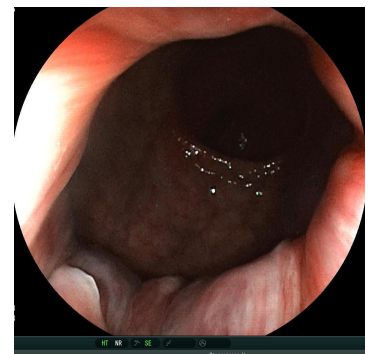

[8]

Signature

✓

นพ.ปวีร์ ทองอาจรณ

Reported by EndoCAPTURE