



โรงพยาบาลสามง่าม

104 ทางหลวงชนบท พิจิตร 3096 ตำบล
กำแพงดิน อำเภอสามง่าม พิจิตร 66140

HN : 000049547

Name : นายบัญชา บัวเกิด

Age : 01-01-1971 (54 ปี)

AN :

Gender: Male

Location :

โครงการคัดกรองมะเร็งลำไส้

(Colonoscopy Screening)

Operation Date : 10-04-2568 09:39:17

Treatment Coverage :

Screening Report (Colonoscopy)

ENDOSCOPIST

พญ.อิชฎาพร พานเทียน

ASSISTANTS

N/A

ATTENDENT

PATIENT IN: 09:39:17

OPERATION TIME : 09:39:17 - 10:24:53 (45
Minutes)

WITHDRAWAL TIME :

INSERTION TIME :

PLACE :

ENDOSCOPE USED : medica SN 00000 [medica]

BRIEF HISTORY :

INDICATION : Fit Positive

ANESTHESIA : IV sedation

MEDICATION : Propofol 100 mg.

Dormicum 1 mg.

Fentanyl 50 mcg.

BOWEL PREPARATION : Good swiff

TECHNIQUE : CO2 Sufflation

FINDINGS:

Anal canal:

Normal

Rectum:

Normal

Sigmoid Colon:

Normal

Descending Colon:

Normal

Splenic flexure:

Normal

Transverse Colon:

3 lesion Polyp (sessile
polyp 1 cm > EMR
Polypectomy +
clippingx2) (sessile polyp
0.8 cm > EMR
polypectomy + clipping
x2)(sessile polyp 0.4 cm >
polypectomy)

Hepatic flexure:

Normal

Ascending Colon:

sessile polyp 0.4 cm >
polypectomy

Appendiceal Orifice:

Normal

Cecum:

Normal

Terminal ileum:

Normal

POST-DIAGNOSTIC

K635 Colonic polyp

PROCEDURE

4523 Colonoscopy

4542 Polypectomy

Adrenalin injection 10 ml. Hemoclip 4 pcs. 4836

EMR

COMPLICATION : None Complication

ESTIMATED BLOOD LOSS : N/A

BLOOD FUSION : N/A

PLAN : N/A



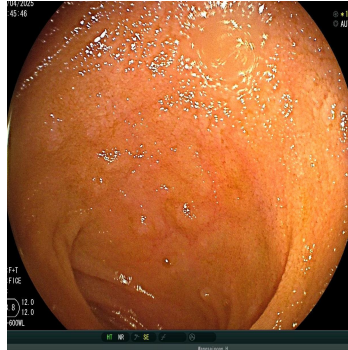

[1]Terminal ileum



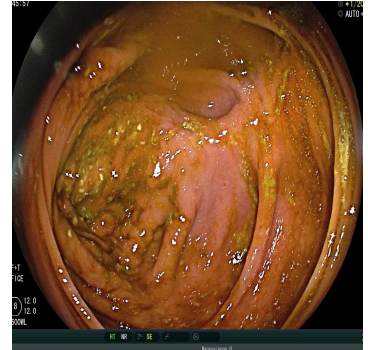

[2]Cecum



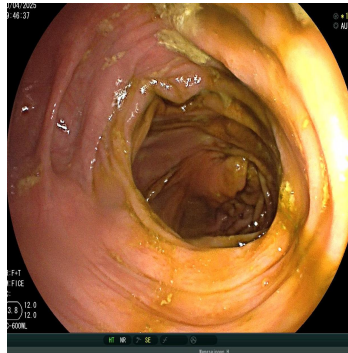

[3]Ascending Colon



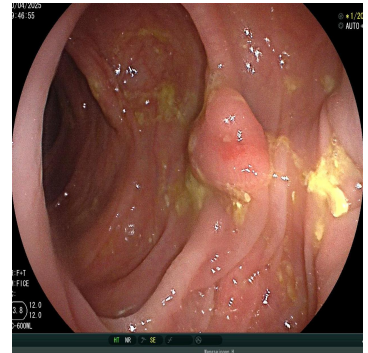

[4]Transverse Colon



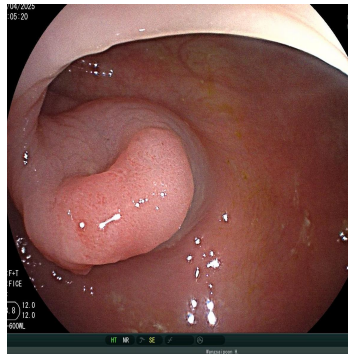

[5]Transverse Colon



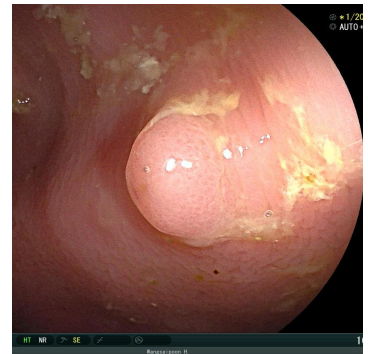

[6]Transverse Colon



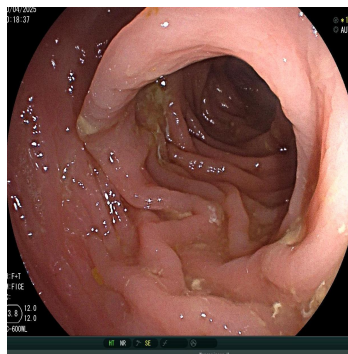

[7]Descending Colon



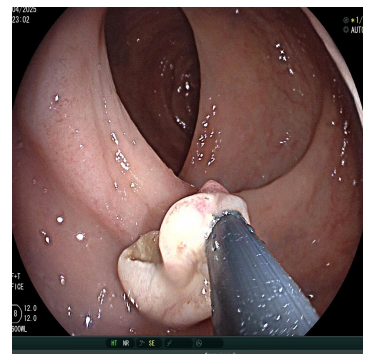

[8]Rectum

Signature

พญ.อิชฎาพร พานเทียน

Reported by EndoCAPTURE