



โรงพยาบาลสามง่าม

104 ทางหลวงชนบท พิจิตร 3096 ตำบล
กำแพงดิน อำเภอสามง่าม พิจิตร 66140

HN : 000050733

Name : น.ส.อานวย พลปาน

Age : 01-01-1967 (58 ปี)

Operation Date : 10-04-2568 14:57:07

Treatment Coverage :

AN :

Gender: Female

Location :

โครงการคัดกรองมะเร็งลำไส้

(Colonoscopy Screening)

Screening Report (Colonoscopy)

ENDOSCOPIST

นพ.ธิตินันท์ เพชรภักดิ์

ASSISTANTS

N/A

ATTENDENT

PATIENT IN: 14:57:07

OPERATION TIME : 14:57:07 - 15:19:08 (22
Minutes)

WITHDRAWAL TIME :

INSERTION TIME :

PLACE : Station02

ENDOSCOPE USED : medica SN 00000 [medica]

BRIEF HISTORY :

INDICATION : CRC screening

ANESTHESIA : IV sedation

MEDICATION : Propofol 20 mg.

Dormicum 1 mg.

Fentanyl 25 mcg.

BOWEL PREPARATION : Good

TECHNIQUE : None

FINDINGS:

Anal canal:

Normal

Rectum:

Normal

Sigmoid Colon:

sessile polyp 0.3 cm (30
cm from AV) s/p
polypectomy

Descending Colon:

Normal

Splenic flexure:

Normal

Transverse Colon:

sessile polyp 0.3 cm (60
cm from AV) s/p
polypectomy

Hepatic flexure:

sessile polyp 0.2 cm (70
cm from AV) s/p
polypectomy + hemoclip
x 1

Ascending Colon:

Normal

Appendiceal Orifice:

Normal

Cecum:

Normal

Terminal ileum:

N/A

POST-DIAGNOSTIC

K635 Colonic polyp

PROCEDURE

4523 Colonoscopy

4542 Polypectomy

4525 Biopsy

Hemoclip 1 pcs.

SPECIMEN : ascending, transverse, sigmoid 3
Bottle

COMPLICATION : None Complication

ESTIMATED BLOOD LOSS : N/A

BLOOD TRANSFUSION : N/A

PLAN : N/A



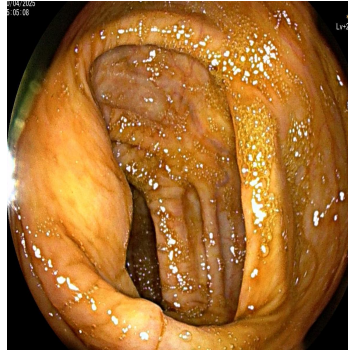

[1]Cecum



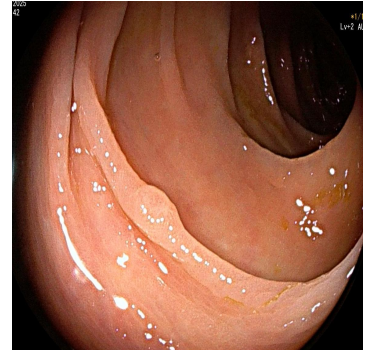

[2]Ascending Colon



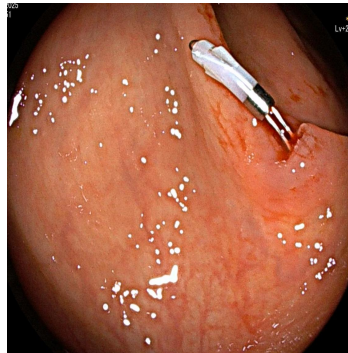

[3]Ascending Colon



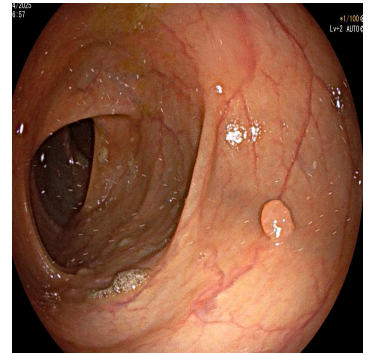

[4]Transverse Colon



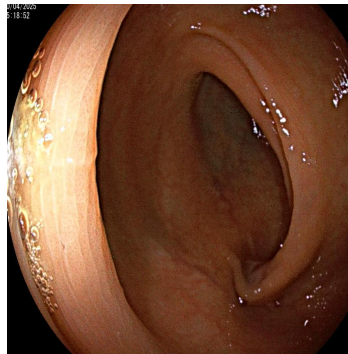

[5]Descending Colon



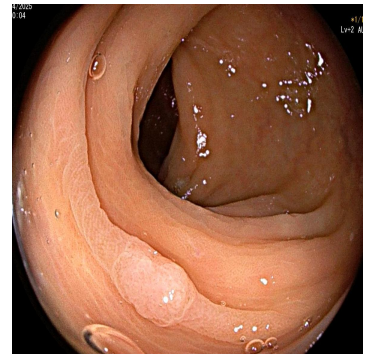

[6]Sigmoid Colon



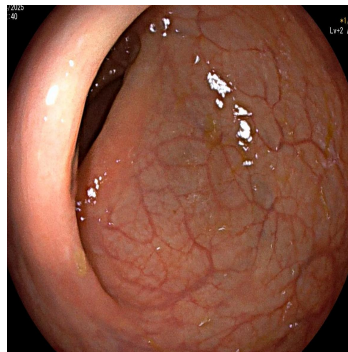

[7]Rectum



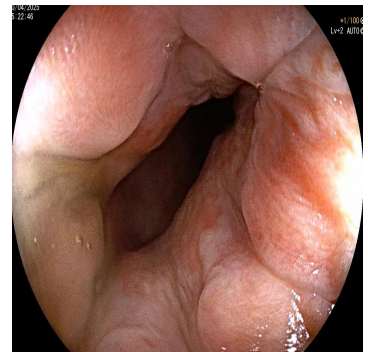

[8]Anal canal

Signature

นพ.ธิตินันท์ เพชรภักดิ์

นพ.ธิตินันท์ เพชรภักดิ์

Reported by EndoCAPTURE