



โรงพยาบาลสามง่าม

104 ทางหลวงชนบท พิจิตร 3096 ตำบล
กำแพงดิน อำเภอสามง่าม พิจิตร 66140

HN : 000059437

Name : นางมาลี ไชเอื้อ
Age : 01-01-1965 (60 ปี)

AN :

Gender: Female
Location :

โครงการคัดกรองมะเร็งลำไส้
(Colonoscopy Screening)

Operation Date : 10-04-2568 13:17:15
Treatment Coverage :

Screening Report (Colonoscopy)

ENDOSCOPIST

พญ.อิชฎาพร พานเทียน

ASSISTANTS

N/A

ATTENDENT

PATIENT IN: 13:17:15

OPERATION TIME : 13:17:15 - 13:36:03 (18
Minutes)

WITHDRAWAL TIME :

INSERTION TIME :

PLACE : Station02

ENDOSCOPE USED : medica SN 00000 [medica]

BRIEF HISTORY :

INDICATION : Fit Positive

ANESTHESIA : N/A

MEDICATION : Propofol 70 mg.

Dormicum 1.5 mg.

Fentanyl 25 mcg.

BOWEL PREPARATION : Good swiff (3 dose)

TECHNIQUE :

FINDINGS:

Anal canal:

Internal hemorrhoid

Rectum:

Sessile polyp 0.8 cm >
polypectomy

Sigmoid Colon:

Normal

Descending Colon:

Normal

Splenic flexure:

Sessile polyp 0.4 cm >
polypectomy cold snare

Transverse Colon:

Normal

Hepatic flexure:

Normal

Ascending Colon:

Normal

Appendiceal Orifice:

Normal

Cecum:

Normal

Terminal ileum:

Normal

POST-DIAGNOSTIC

K635 Colonic polyp

PROCEDURE

4523 Colonoscopy

4542 Polypectomy

Adrenalin injection 2 ml.

SPECIMEN : Splenic flexure polyp + Rectal polyp 2
Bottle

COMPLICATION : No Immediate Complication

ESTIMATED BLOOD LOSS : N/A

BLOOD TRANSFUSION : N/A

PLAN : ให้กินยาระบายเพิ่มแล้ว rescope



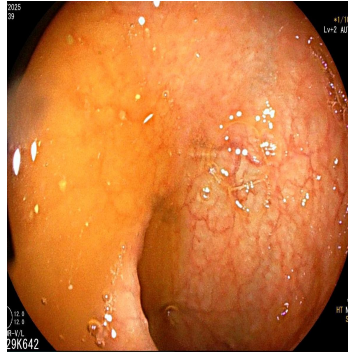

[1]Terminal ileum



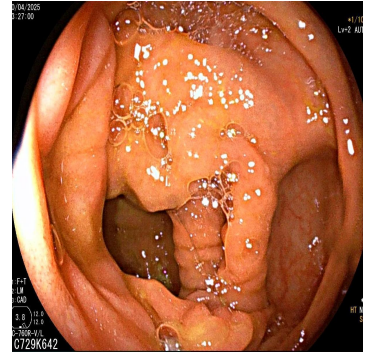

[2]Cecum



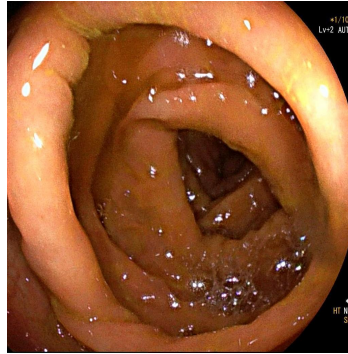

[3]Ascending Colon



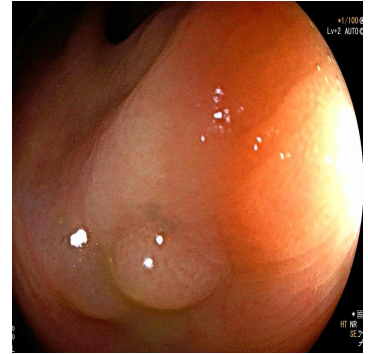

[4]Splenic flexure



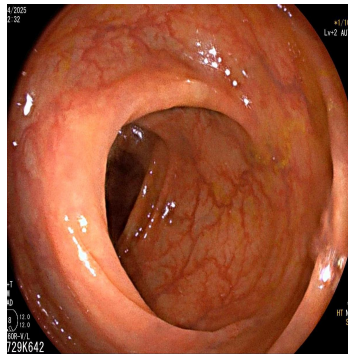

[5]Descending Colon



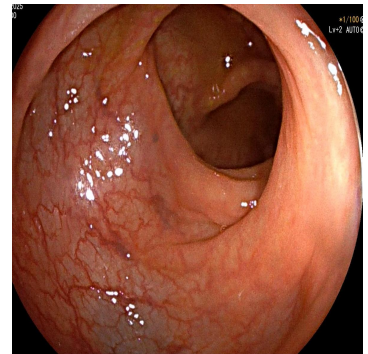

[6]Sigmoid Colon



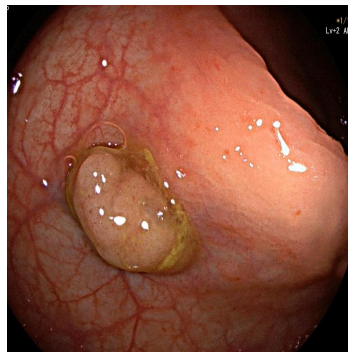

[7]Rectum



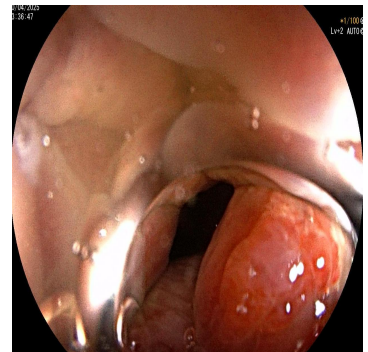

[8]Anal canal

Signature

พญ.อิชฎาพร พานเทียน

Reported by EndoCAPTURE