



โรงพยาบาลสามง่าม

104 ทางหลวงชนบท พิจิตร 3096 ตำบล  
กำแพงดิน อำเภอสามง่าม พิจิตร 66140

HN : 000074378

Name : นางสมนึก โพธิ์ชัน  
Age : 01-01-1962 ( 63 ปี )

AN :

Gender: Female  
Location :

โครงการคัดกรองมะเร็งลำไส้  
(Colonoscopy Screening)

Operation Date : 10-04-2568 08:45:52  
Treatment Coverage :

Screening Report (Colonoscopy)

ENDOSCOPIST

นพ.ปวีร์ ทองอาจรณ์

ASSISTANTS

N/A

ATTENDENT

PATIENT IN: 08:45:52

OPERATION TIME : 08:45:52 - 08:58:04 ( 12  
Minutes )

WITHDRAWAL TIME :

INSERTION TIME :

PLACE :

ENDOSCOPE USED : medica SN 00000 [medica]

BRIEF HISTORY : Fit Positive

INDICATION : Fit Positive

ANESTHESIA : IV sedation

MEDICATION : N/A

PRE-DIAGNOSTIC : Fit Positive

BOWEL PREPARATION : Excellent

TECHNIQUE : None

FINDINGS:

|                      |                      |
|----------------------|----------------------|
| Anal canal:          | Internal hemorrhoids |
| Rectum:              | Normal               |
| Sigmoid Colon:       | Normal               |
| Descending Colon:    | Normal               |
| Splenic flexure:     | Normal               |
| Transverse Colon:    | Normal               |
| Hepatic flexure:     | Normal               |
| Ascending Colon:     | Normal               |
| Appendiceal Orifice: | Normal               |
| Cecum:               | Normal               |
| Terminal ileum:      | Normal               |

POST-DIAGNOSTIC

I842 Internal hemorrhoids without  
complication

PROCEDURE

4523 Colonoscopy

COMPLICATION : No Immediate Complication

ESTIMATED BLOOD LOSS : N/A

BLOOD TRANSFUSION : N/A

PLAN : N/A



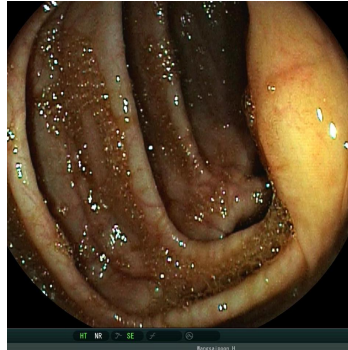

[1]



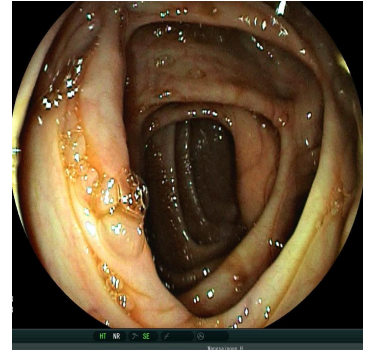

[2]



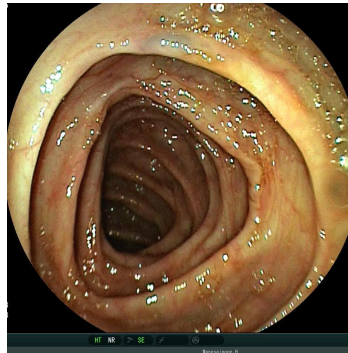

[3]



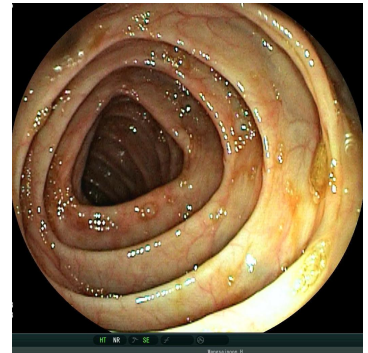

[4]



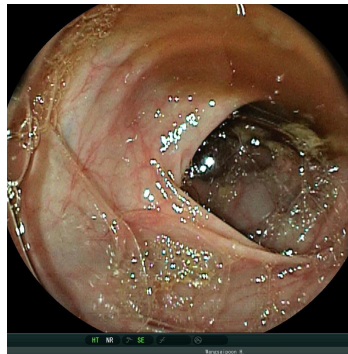

[5]



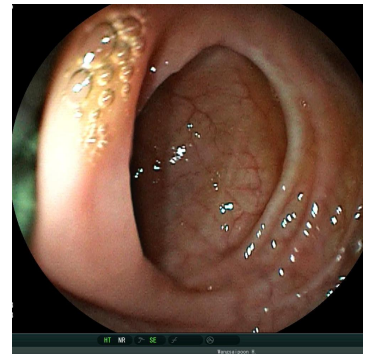

[6]



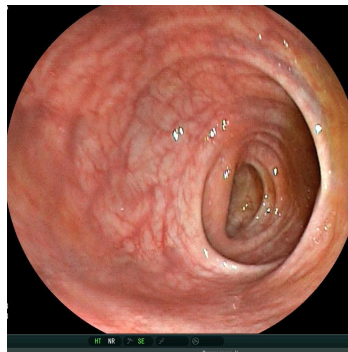

[7]



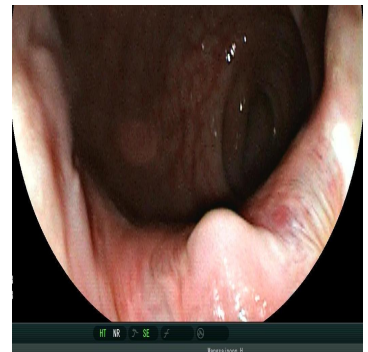

[8]

Signature

✓

นพ.ปวีร์ ทองอาจรณ์

Reported by EndoCAPTURE