



โรงพยาบาลสามย่าน

HN : 000103207

AN :

104 ทางหลวงชนบท พิจิตร 3096 ตำบล
กำแพงดิน อำเภอสามย่าน พิจิตร 66140

Name : นายหล้า กัลปพฤกษ์
Age : 01-01-1959 (66 ปี)

Gender: Male
Location :

โครงการคัดกรองมะเร็งลำไส้
(Colonoscopy Screening)

Operation Date : 10-04-2568 09:36:00
Treatment Coverage :

Screening Report (Colonoscopy)

ENDOSCOPIST

ASSISTANTS

ATTENDENT

นพ.ธิตินันท์ เพชรภักดิ์

N/A

PATIENT IN: 09:36:00

OPERATION TIME : 09:36:00 - 10:31:07 (55
Minutes)

WITHDRAWAL TIME :

INSERTION TIME :

PLACE : Station02

ENDOSCOPE USED : medica SN 00000 [medica]

BRIEF HISTORY :

INDICATION : CRC screening

ANESTHESIA : IV sedation

MEDICATION : Propofol 350 mg.
Dormicum 2.5 mg.
Fentanyl 50 mcg.

BOWEL PREPARATION : Good

TECHNIQUE : None

FINDINGS:

Rectum: pedunculated polyp 0.4 cm
(15 cm from AV) S/P hot
snare polypectomy

Descending Colon: pedunculated polyp 0.4 cm
(50 cm from AV) S/P hot
snare polypectomy

Cecum: few sessile polyp 0.1-0.2 cm
(80 cm from AV) S/P biopsy
+ polypectomy

Terminal ileum: N/A

POST-DIAGNOSTIC

K635 Colonic polyp

PROCEDURE

4542 Polypectomy

4523 Colonoscopy

4525 Biopsy

COMPLICATION : None Complication

ESTIMATED BLOOD LOSS : N/A

BLOOD TRANSFUSION : N/A

PLAN : N/A



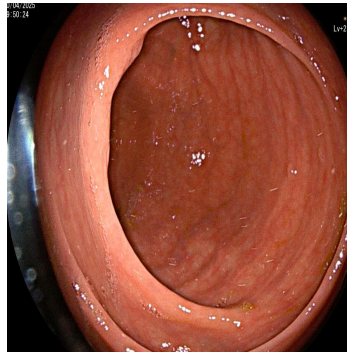

[1]Cecum



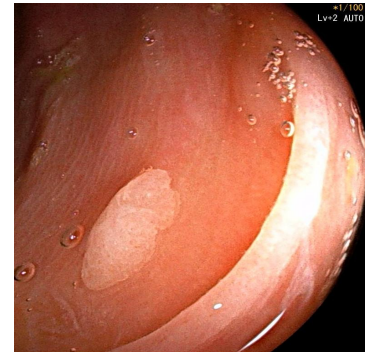

[2]Cecum



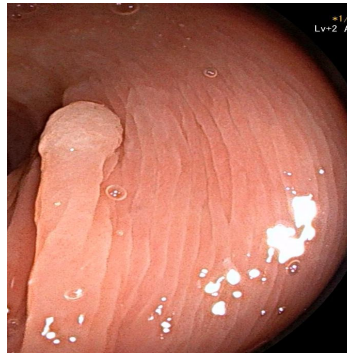

[3]Descending Colon



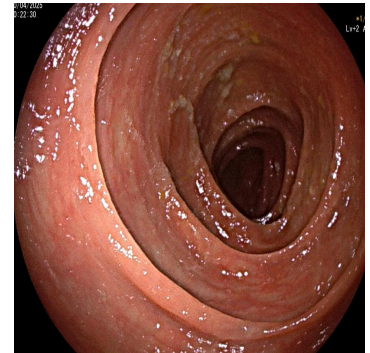

[4]Transverse Colon



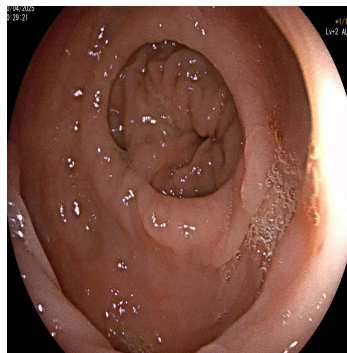

[5]Sigmoid Colon



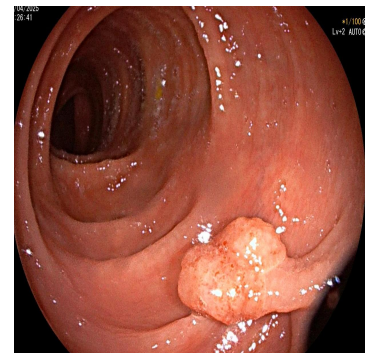

[6]Sigmoid Colon



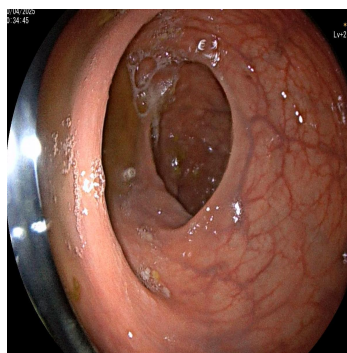

[7]Rectum



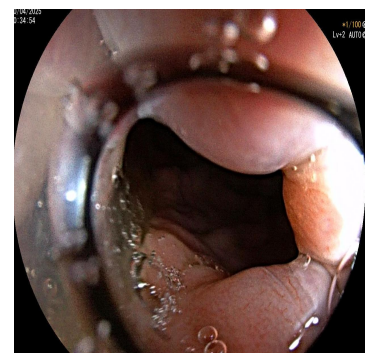

[8]Anal canal

Signature

นพ.ธิตินันท์ เพชรภักดิ์

นพ.ธิตินันท์ เพชรภักดิ์

Reported by EndoCAPTURE