



โรงพยาบาลสามข่าม

104 ทางหลวงชนบท พิจิตร 3096 ตำบล  
กำแพงดิน อำเภอสามข่าม พิจิตร 66140

HN : 000114266

Name : นายพิ่ง เย็นระวี

Age : 01-01-1961 ( 64 ปี )

Operation Date : 10-04-2568 10:34:50

Treatment Coverage :

AN :

Gender: Male

Location :

โครงการคัดกรองมะเร็งลำไส้

(Colonoscopy Screening)

Screening Report (Colonoscopy)

#### ENDOSCOPIST

พญ.ทิพย์วรรณ แสงน้อย

#### ASSISTANTS

N/A

#### ATTENDENT

PATIENT IN: 10:34:50

OPERATION TIME : 10:34:50 - 10:48:36 ( 13  
Minutes )

WITHDRAWAL TIME :

INSERTION TIME :

PLACE :

ENDOSCOPE USED : medica SN 00000 [medica]

BRIEF HISTORY : constipation with FITZ +ve

INDICATION : Fit Positive

ANESTHESIA : N/A

MEDICATION : Propofol 80 mg.

Dormicum 1 mg.

Pethidine 50 mg.

PRE-DIAGNOSTIC :

BOWEL PREPARATION : Good

TECHNIQUE : None

#### FINDINGS:

|                      |                  |
|----------------------|------------------|
| Anal canal:          | Normal           |
| Rectum:              | Normal           |
| Sigmoid Colon:       | Normal           |
| Descending Colon:    | Normal           |
| Splenic flexure:     | Normal           |
| Transverse Colon:    | Normal           |
| Hepatic flexure:     | Normal           |
| Ascending Colon:     | Normal           |
| Appendiceal Orifice: | few diverticular |
| Cecum:               | Normal           |
| Terminal ileum:      | Normal           |

#### POST-DIAGNOSTIC

Normal Colonoscopy

#### PROCEDURE

4523 Colonoscopy

COMPLICATION : None Complication

ESTIMATED BLOOD LOSS : N/A

BLOOD TRANSFUSION : N/A

PLAN : N/A



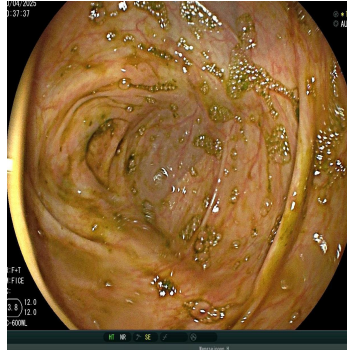

[1]



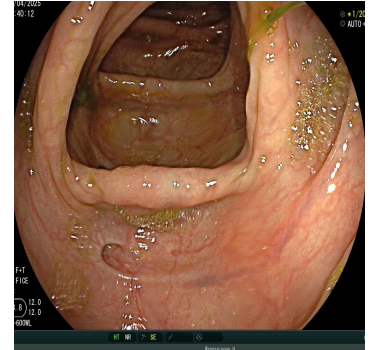

[2]



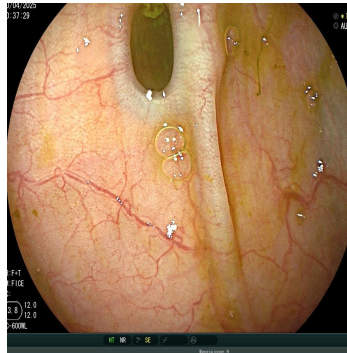

[3]



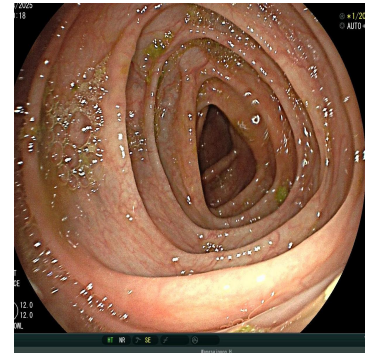

[4]



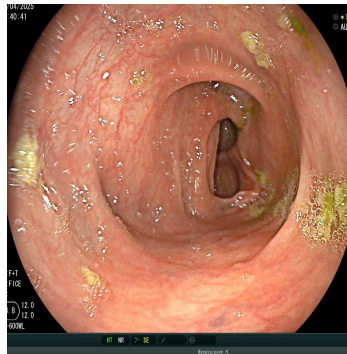

[5]



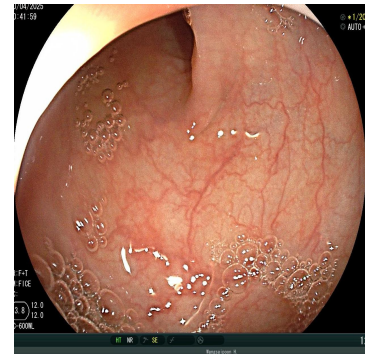

[6]



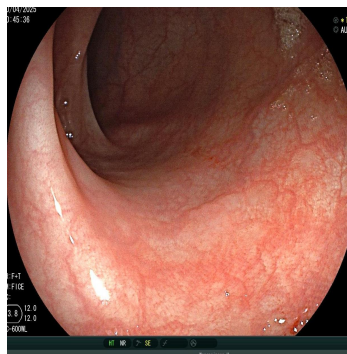

[7]



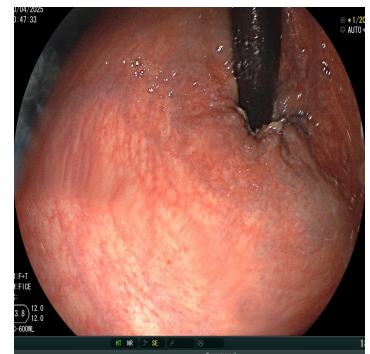

[8]

Signature

พญ.ทิพย์วรรณ แสงน้อย

พญ.ทิพย์วรรณ แสงน้อย

Reported by EndoCAPTURE