



โรงพยาบาลสามง่าม

104 ทางหลวงชนบท พิจิตร 3096 ตำบล  
กำแพงดิน อำเภอสามง่าม พิจิตร 66140

HN : 000126949

Name : นายบุญยืน ไบรทอง

Age : 01-01-1961 ( 64 ปี )

Operation Date : 10-04-2568 11:28:30

Treatment Coverage :

AN :

Gender: Male

Location :

โครงการคัดกรองมะเร็งลำไส้

(Colonoscopy Screening)

Screening Report (Colonoscopy)

#### ENDOSCOPIST

พญ.ทิพย์วรรณ แสงน้อย

#### ASSISTANTS

N/A

#### ATTENDENT

PATIENT IN: 11:28:30

OPERATION TIME : 11:28:30 - 11:58:55 ( 30  
Minutes )

WITHDRAWAL TIME :

INSERTION TIME :

PLACE : Station02

ENDOSCOPE USED : medica SN 00000 [medica]

BRIEF HISTORY :

INDICATION : Fit Positive

ANESTHESIA : IV sedation

MEDICATION : Dormicum  
Pethidine

BOWEL PREPARATION : Fair

TECHNIQUE : None

FINDINGS:

Anal canal: Normal

Rectum: Normal

Sigmoid Colon: Normal

Descending Colon: one polyp size 0.3 cm >  
CPS was done with 1  
hemoclip was used

Splenic flexure: Normal

Transverse Colon: Normal

Hepatic flexure: Normal

Ascending Colon: Normal

Appendiceal Orifice: Normal

Cecum: Normal

Terminal ileum: Normal

POST-DIAGNOSTIC

K635 Colonic polyp

PROCEDURE

4523 Colonoscopy

4542 Polypectomy

Hemoclip 1 pcs.

SPECIMEN : DC polyp 1 Bottle

COMPLICATION : None Complication

ESTIMATED BLOOD LOSS : N/A

BLOOD TRANSFUSION : N/A

PLAN : N/A



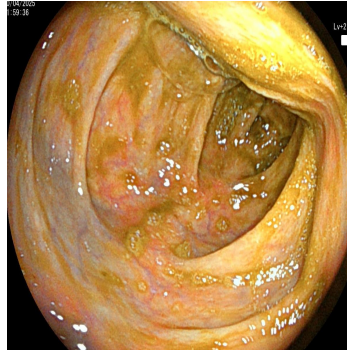

[1]



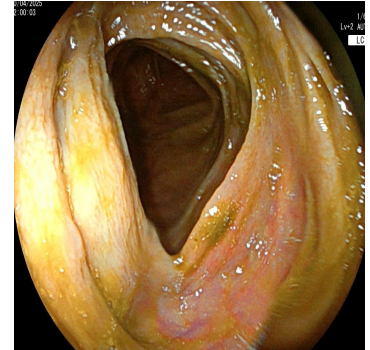

[2]



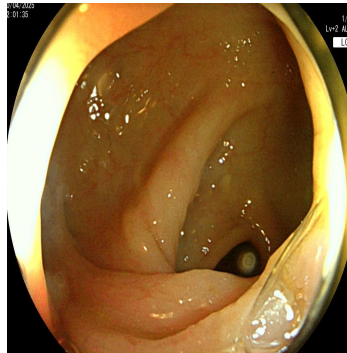

[3]



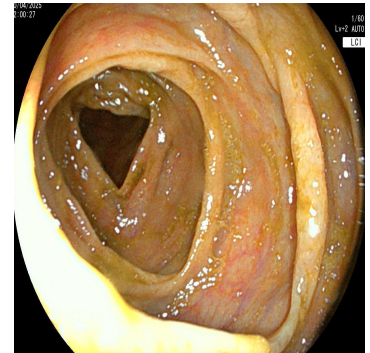

[4]



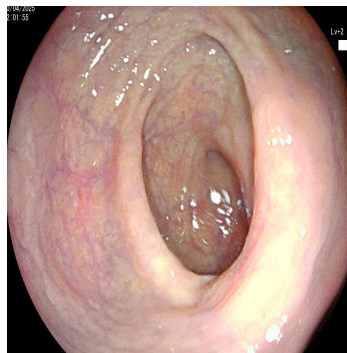

[5]



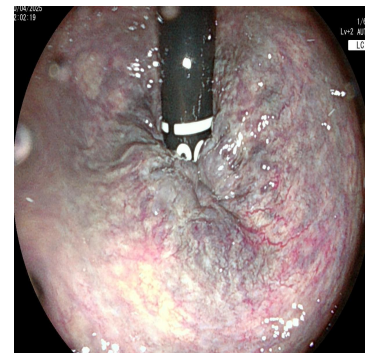

[6]

Signature

พญ.ทิพย์วรรณ แสงน้อย

พญ.ทิพย์วรรณ แสงน้อย

Reported by EndoCAPTURE