



โรงพยาบาลสามง่าม

104 ทางหลวงชนบท พิจิตร 3096 ตำบล
กำแพงดิน อำเภอสามง่าม พิจิตร 66140

HN : 000136246

Name : นายณัฐวุฒิ ทองดอนยอด

Age : 01-01-1955 (70 ปี)

Operation Date : 10-04-2568 12:16:16

Treatment Coverage :

AN :

Gender: Male

Location :

โครงการคัดกรองมะเร็งลำไส้

(Colonoscopy Screening)

Screening Report (Colonoscopy)

ENDOSCOPIST

พญ.อิชฎาพร พานเทียน

ASSISTANTS

N/A

ATTENDENT

PATIENT IN: 12:16:16

OPERATION TIME : 12:16:16 - 12:43:47 (27
Minutes)

WITHDRAWAL TIME :

INSERTION TIME :

PLACE :

ENDOSCOPE USED : medica SN 00000 [medica]

BRIEF HISTORY :

INDICATION : Fit Positive

ANESTHESIA : IV sedation

MEDICATION : Propofol 10 mg.

Dormicum 1 mg.

Fentanyl 50 mcg.

BOWEL PREPARATION : Good swift

TECHNIQUE : CO2 Sufflation

FINDINGS:

Anal canal:

Normal

Rectum:

sessile polyp 0.4 cm > hot
snare polypectomy

Sigmoid Colon:

Normal

Descending Colon:

sessile polyp 0.6 cm > hot
snare polypectomy

Splenic flexure:

Normal

Transverse Colon:

sessile polyp 0.6 cm > hot
snare polypectomy

Hepatic flexure:

Normal

Ascending Colon:

Normal

Appendiceal Orifice:

Normal

Cecum:

Normal

Terminal ileum:

Normal

POST-DIAGNOSTIC

colonic polyp

PROCEDURE

4523 Colonoscopy

4542 Polypectomy

Adrenalin injection 3 ml.

SPECIMEN : transvers colonic polyp + Descending
polyp + Rectal polyp 3 Bottle

COMPLICATION : No Immediate Complication

ESTIMATED BLOOD LOSS : N/A

BLOOD TRANSFUSION : N/A

PLAN : N/A



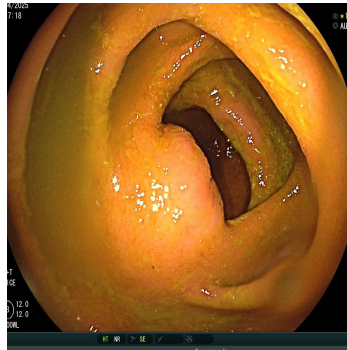

[1]Cecum



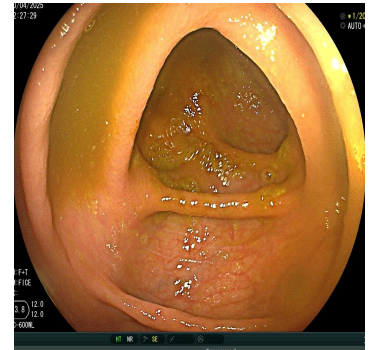

[2]Ascending Colon



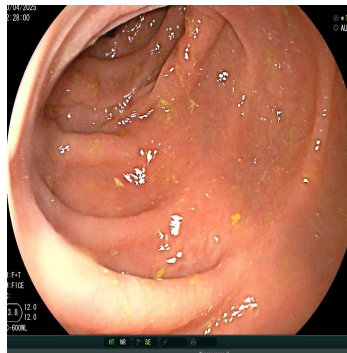

[3]Hepatic flexure



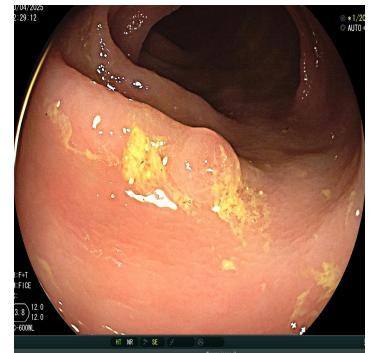

[4]Transverse Colon



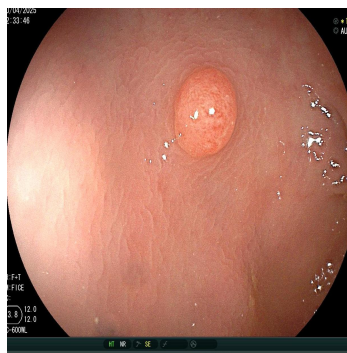

[5]Descending Colon



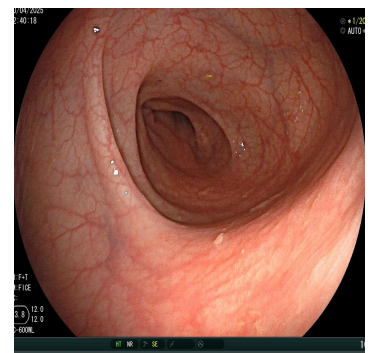

[6]Sigmoid Colon



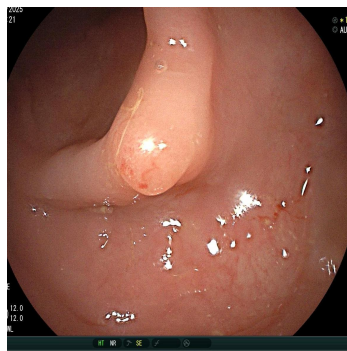

[7]Rectum



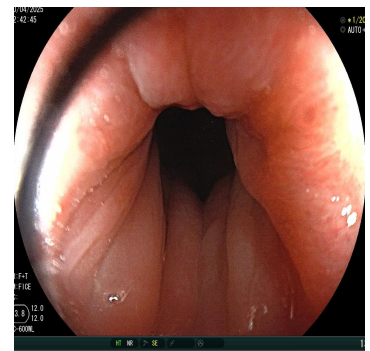

[8]Anal canal

Signature _____ พญ.อิชฎาพร พานเทียน

Reported by EndoCAPTURE