



โรงพยาบาลสามช้าง

104 ทางหลวงชนบท พิจิตร 3096 ตำบล
กำแพงดิน อำเภอสามช้าง พิจิตร 66140

HN : TEST20250408

Name : นายtest test

Age : 01-01-1975 (50 ปี)

AN :

Gender: Male

Location :

โครงการคัดกรองมะเร็งลำไส้

(Colonoscopy Screening)

Operation Date : 08-04-2568 02:02:02

Treatment Coverage :

ENDOSCOPIST

ASSISTANTS

ATTENDENT

แพทย์นัดหมาย

N/A

PATIENT IN: 01:01:01

OPERATION TIME : 02:02:02 - 04:04:04 (122
Minutes)

WITHDRAWAL TIME : 03:03:03 - 04:04:04 (61
Minutes)

INSERTION TIME : 02:02:02 - 03:03:03 (61
Minutes)

PLACE :

ENDOSCOPE USED : medica SN 00000 [medica]

BRIEF HISTORY :

INDICATION :

ANESTHESIA : N/A

MEDICATION : N/A

BOWEL PREPARATION : None

TECHNIQUE : None

FINDINGS:

Anal canal:	Normal
Rectum:	Normal
Sigmoid Colon:	Normal
Descending Colon:	Normal
Splenic flexure:	Normal
Transverse Colon:	Normal
Hepatic flexure:	Normal
Ascending Colon:	Normal
Appendiceal Orifice:	Normal
Cecum:	Normal
Terminal ileum:	Normal

POST-DIAGNOSTIC
PROCEDURE

COMPLICATION : None Complication

ESTIMATED BLOOD LOSS : N/A

BLOOD TRANSFUSION : N/A

PLAN : N/A



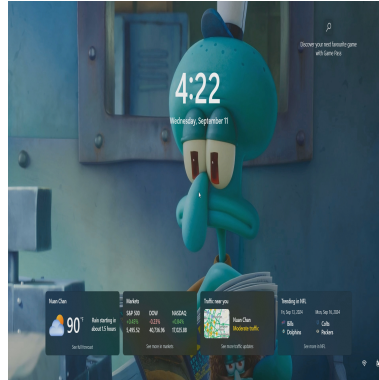

[1]Sigmoid Colon
tyrrhy



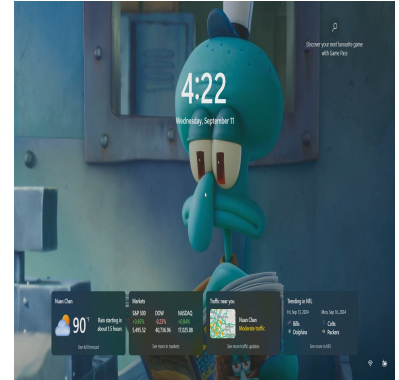

[2]Sigmoid Colon
dfgbfh



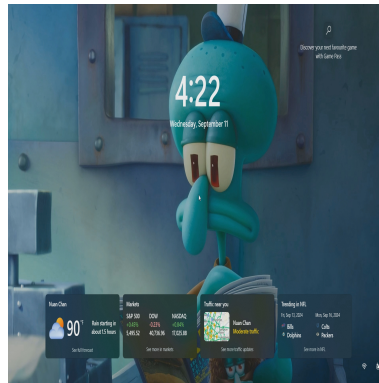

[3]Descending Colon
bhfgnhft



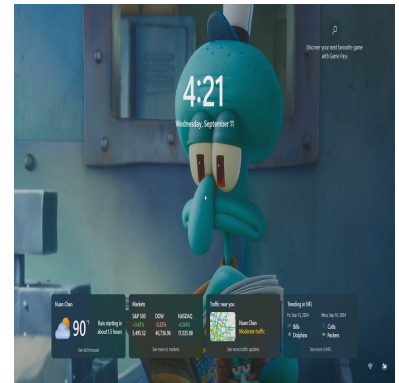

[4]Sigmoid Colon
fbfgnfgbfg



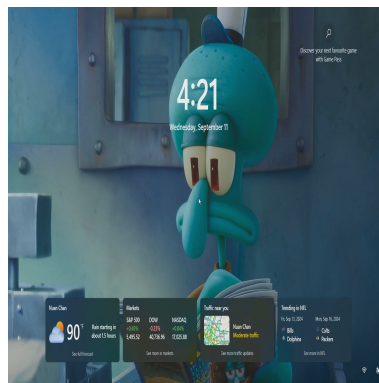

[5]Descending Colon
fgbfghfghf



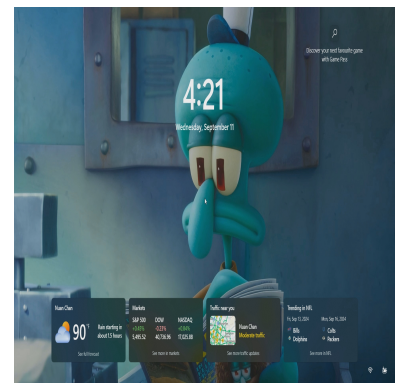

[6]Descending Colon
fdgvdgbfdg



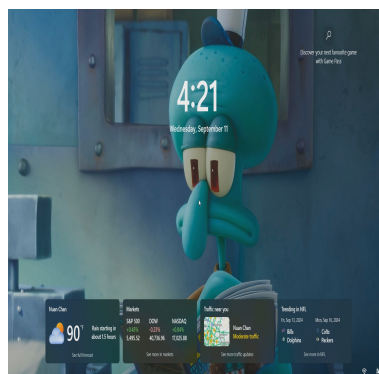

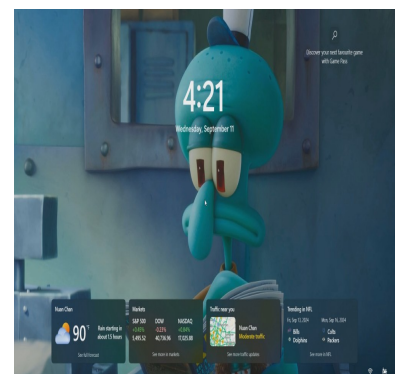

Signature

แพทย์นัดหมาย

ragagaga

Reported by EndoCAPTURE

agragrdgd