



โรงพยาบาลสมเด็จพระยุพราชอุบลราชธานี

193 หมู่ 13 ตำบลบัวขาว อำเภออุบลราชธานี จังหวัดอุบลราชธานี 46110

HN : 115550

Name : นางวาสนา สิมสาร

Gender : หญิง

Age : 61 ปี

Operation Date : 02-07-2568 ()

(Colonoscopy)

ENDOSCOPIST

พญ.จุฑามาศ ปัททุม

ASSISTANTS

พว.จริญญา ไชยทอง พว.ทิพวรรณ จันทะไทย พญ.จุฑามาศ ปัททุม

ATTENDENT

PATIENT IN: -
OPERATION TIME : -
WITHDRAWAL TIME : -
INSERTION TIME : -
PLACE :
ENDOSCOPE USED :
BRIEF HISTORY :
INDICATION :
ANESTHESIA : TIVA
MEDICATION : N/A
Boston Bowel Prep Score : -
BOWEL PREPARATION : None
TECHNIQUE : None
FINDINGS:

Anal canal:	Normal
Rectum:	Normal
Sigmoid Colon:	Normal
Descending Colon:	Normal
Splenic flexure:	Normal
Transverse Colon:	Normal
Hepatic flexure:	Normal
Ascending Colon:	Normal
Appendiceal Orifice:	Normal
Cecum:	Normal
Terminal ileum:	Normal

POST-DIAGNOSTIC

Normal Colonoscopy

PROCEDURE

4523 Colonoscopy

COMPLICATION : None Complication

ESTIMATED BLOOD LOSS : N/A

BLOOD TRANSFUSION : N/A

PLAN : N/A



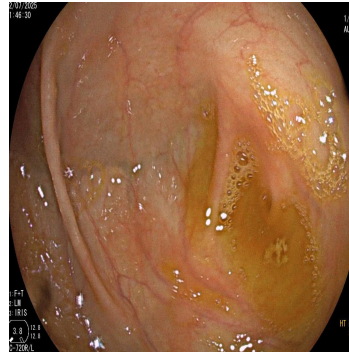

[1]Cecum



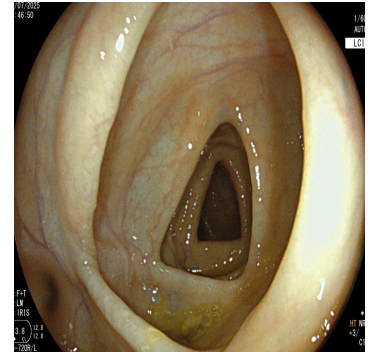

[2]Transverse Colon



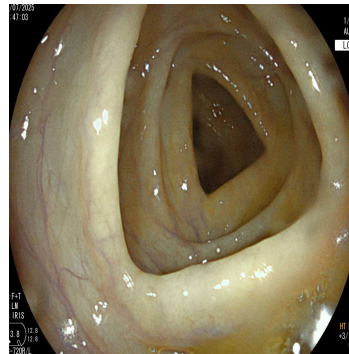

[3]Transverse Colon



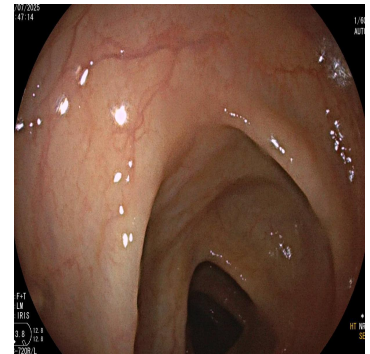

[4]Splenic flexure



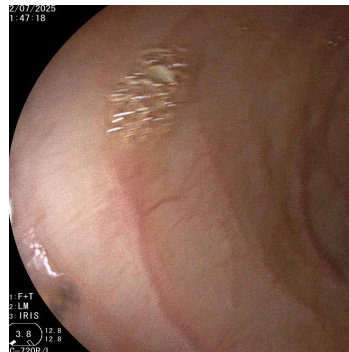

[5]



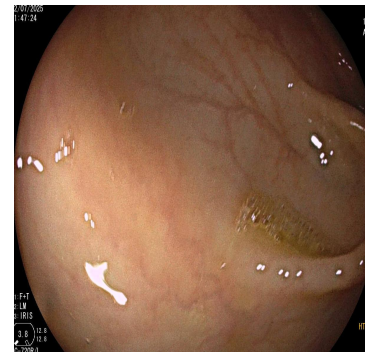

[6]



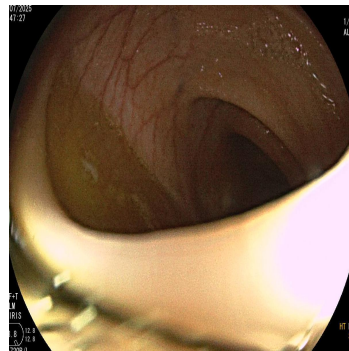

[7]



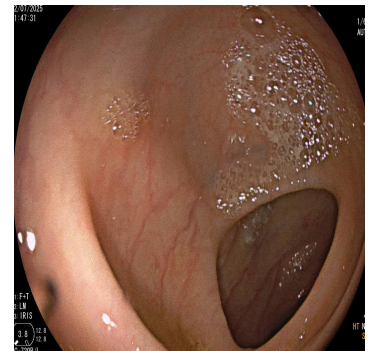

[8]

Signature _____ พญ.จุฑามาศ ปัททุม

Reported by EndoCAPTURE



โรงพยาบาลสมเด็จพระยุพราชอุบลราชธานี

193 หมู่ 13 ตำบลบัวขาว อำเภออุบลราชธานี จังหวัดอุบลราชธานี 46110

HN : 115550

Name : นางवासนา สิมสาร

Gender : หญิง

Age : 61 ปี

Operation Date : 02-07-2568 ()

(Colonoscopy)



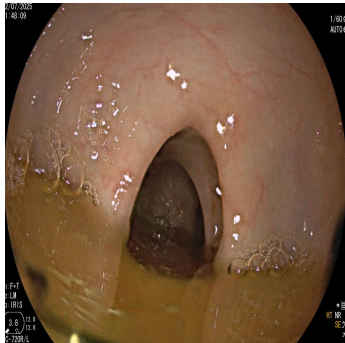

[9]



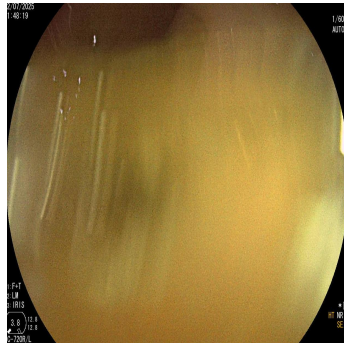

[10]



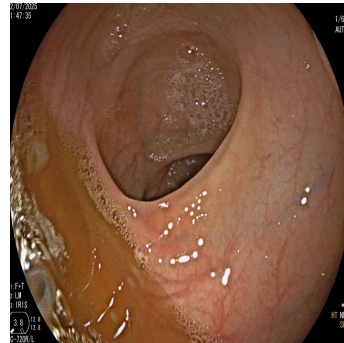

[11] Descending Colon



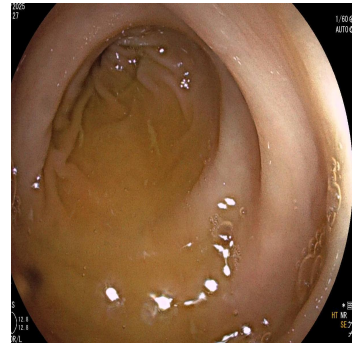

[12]



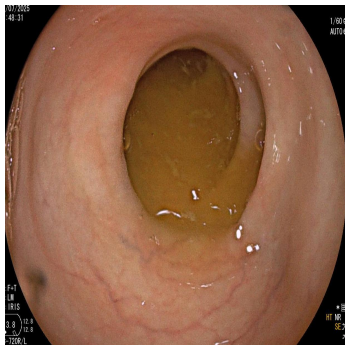

[13]



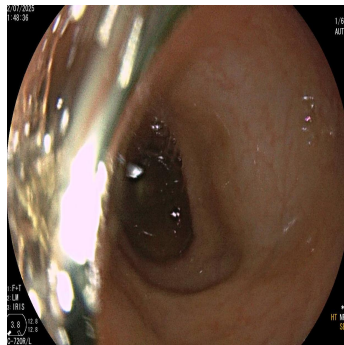

[14]



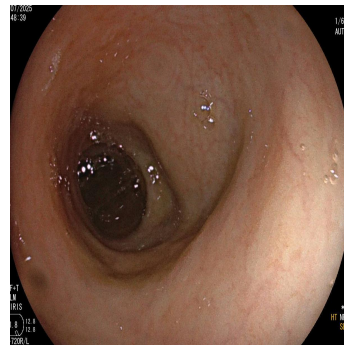

[15]



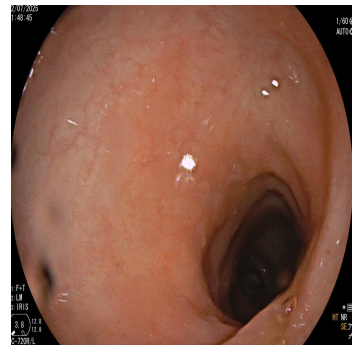

[16]



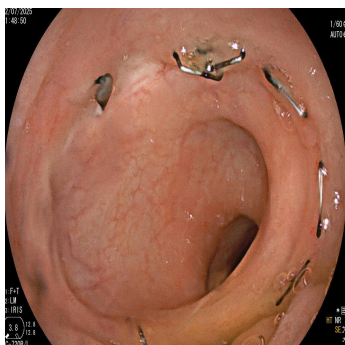

[17]



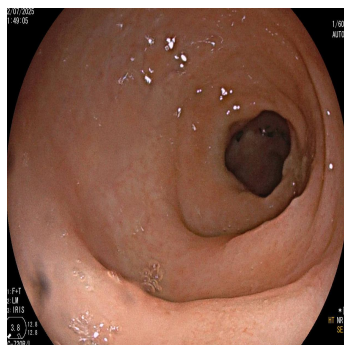

[18] Sigmoid Colon



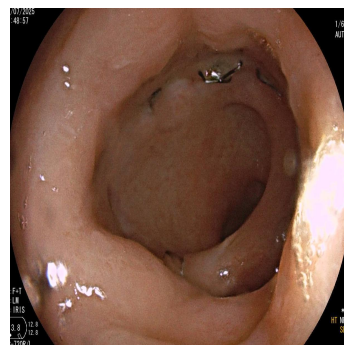

[19] Rectum
anastomosis



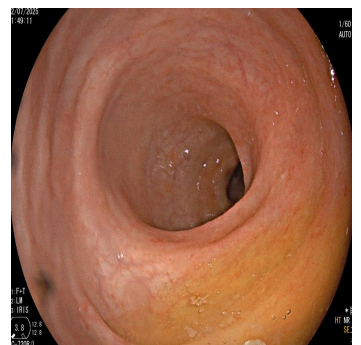

[20] Rectum



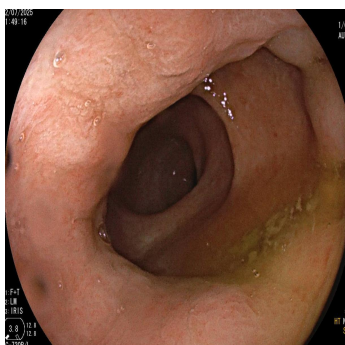

[21]

Signature _____ พญ.อุทามาศ ปัททุม

Reported by EndoCAPTURE