โรงพยาบาลสมเด็จพระยุพราชกุฉินารายณ์
193 หมู่ 13 ตำบลบัวขาว อำเภอกุฉินารายณ์ จังหวัดกาฬสินธุ์ 46110

HN : 189332
Name : นายสุทธิ เพียรภูเขา
Gender : ชาย
Age : 70 ปี
Operation Date : 24-06-2568 ()

(Colonoscopy)

ENDOSCOPIST
ทวีศักดิ์ พลหงษ์

ASSISTANTS
พว.กชกร ปวงสุข พว.สุภา ไชยสะอาด

ATTENDENT
ทวีศักดิ์ พลหงษ์

PATIENT IN: -
OPERATION TIME : -
WITHDRAWAL TIME : -
INSERTION TIME : -
PLACE :
ENDOSCOPE USED :
BRIEF HISTORY : พว.สุภา ไชยสะอาด
INDICATION : CRC screening
Fit Positive
ANESTHESIA : TIVA
MEDICATION : Propofol
PRE-DIAGNOSTIC : พว.สุภา ไชยสะอาด
Boston Bowel Prep Score : -
BOWEL PREPARATION : Good
TECHNIQUE : None
FINDINGS:

Anal canal:	Normal
Rectum:	Normal
Sigmoid Colon:	large pedunculated polyp 25 cm from AV 3 cm
Descending Colon:	Normal
Splenic flexure:	Normal
Transverse Colon:	Normal
Hepatic flexure:	Normal
Ascending Colon:	Normal
Appendiceal Orifice:	Normal
Cecum:	Normal
Terminal ileum:	Normal

POST-DIAGNOSTIC
POlyp at sigmoid colon
K635 Colonic polyp
PROCEDURE
4523 Colonoscopy

COMPLICATION : None Complication
ESTIMATED BLOOD LOSS : N/A
BLOOD TRANSFUSION : N/A
PLAN : N/A

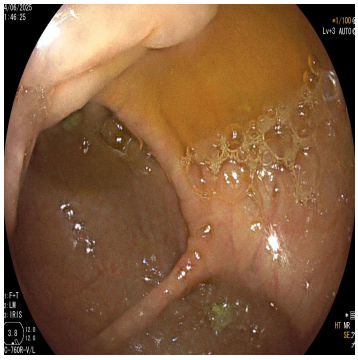
[1]

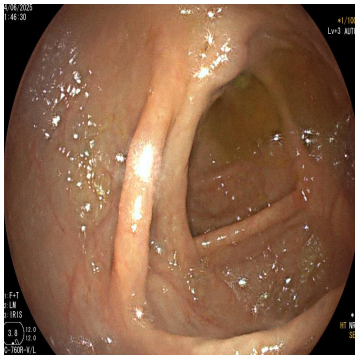
[2]

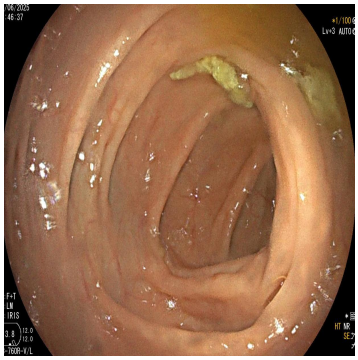
[3]

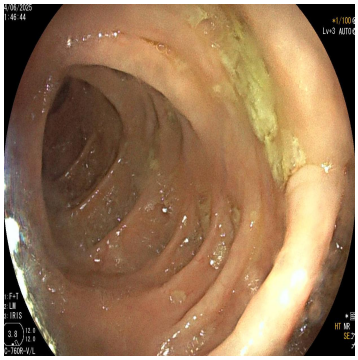
[4]

[5]

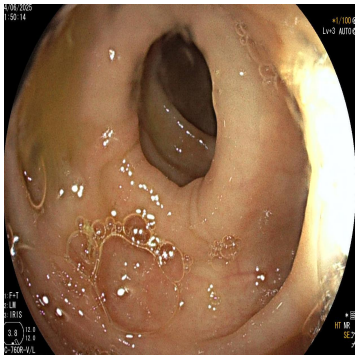
[6]

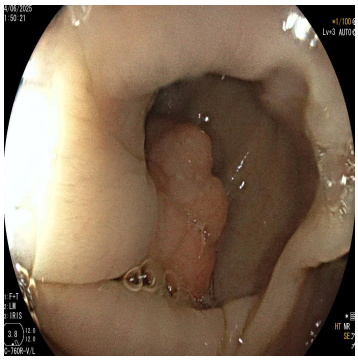
[7]

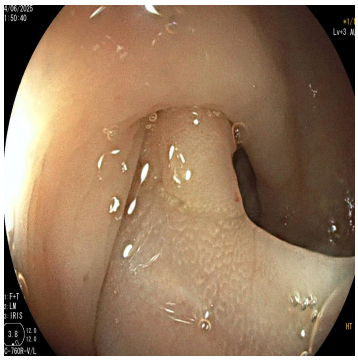
[8]

Signature_____ ทวีศักดิ์ พลหงษ์

Reported by EndoCAPTURE

โรงพยาบาลสมเด็จพระยุพราชกุฉินารายณ์
193 หมู่ 13 ตำบลบัวขาว อำเภอกุฉินารายณ์ จังหวัดกาฬสินธุ์ 46110

HN : 189332

Name : นายสุทธิ เพียรภูเขา
Gender : ชาย
Age : 70 ปี
Operation Date : 24-06-2568 ()

(Colonoscopy)

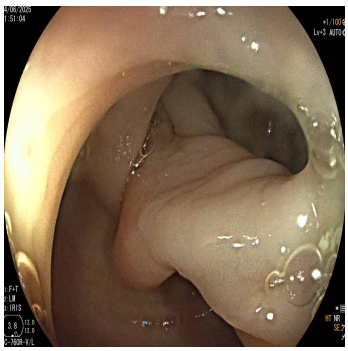
[9]

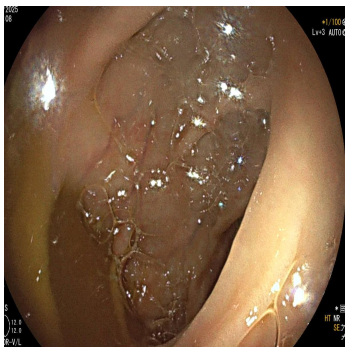
[10]

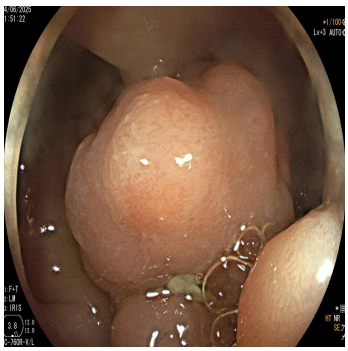
[11]

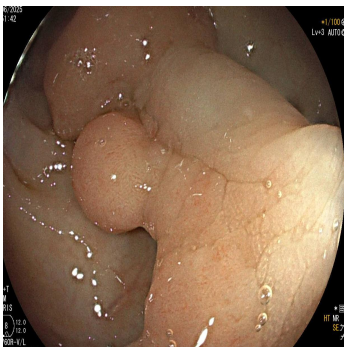
[12]

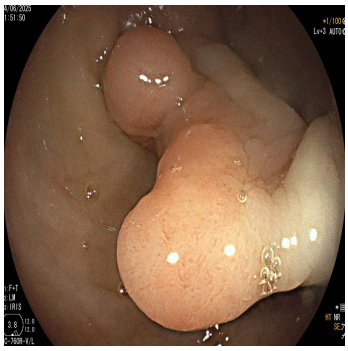
[13]

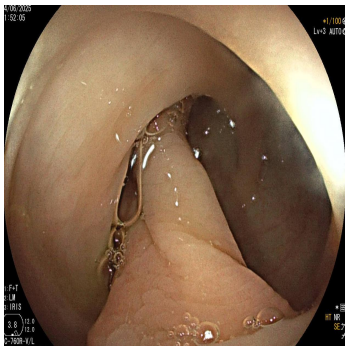
[14]

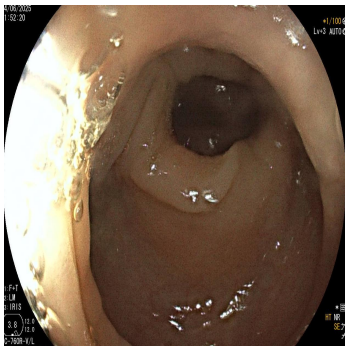
[15]

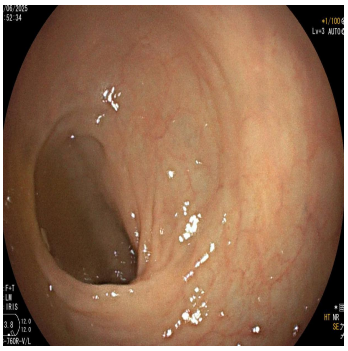
[16]

Signature_____ ทวีศักดิ์ พลหงษ์

Reported by EndoCAPTURE