



โรงพยาบาลสมเด็จพระยุพราชอุบลราชธานี

193 หมู่ 13 ตำบลบัวขาว อำเภออุบลราชธานี จังหวัดอุบลราชธานี 46110

HN : 200373

Name : นางเกศราภรณ์ ช่อมะลิ

Gender : หญิง

Age : 51 ปี

Operation Date : 24-06-2568 ()

(Colonoscopy)

**ENDOSCOPIST**

นวัศกิตติ พวงษ์

**ASSISTANTS**

N/A

**ATTENDENT**

นวัศกิตติ พวงษ์

**PATIENT IN:** -

**OPERATION TIME:** -

**WITHDRAWAL TIME:** -

**INSERTION TIME:** -

**PLACE:**

**ENDOSCOPE USED:**

**BRIEF HISTORY:** Stool fiti test positive

**INDICATION:** CRC screening

Fit Positive

**ANESTHESIA:** TIVA

**MEDICATION:** Propofol

Fentanyl

**PRE-DIAGNOSTIC:** Stool fiti test positive

**Boston Bowel Prep Score:** -

**BOWEL PREPARATION:** Good

**TECHNIQUE:** None

**FINDINGS:**

**Anal canal:**

Normal

**Rectum:**

Normal

**Sigmoid Colon:**

Normal

**Descending Colon:**

Normal

**Splenic flexure:**

Normal

**Transverse Colon:**

Normal

**Hepatic flexure:**

Normal

**Ascending Colon:**

Normal

**Appendiceal Orifice:**

Normal

**Cecum:**

Normal

**Terminal ileum:**

Normal

**POST-DIAGNOSTIC**

Normal Colonoscopy

**PROCEDURE**

4523 Colonoscopy

**COMPLICATION:** None Complication

**ESTIMATED BLOOD LOSS:** N/A

**BLOOD TRANSFUSION:** N/A

**PLAN:** N/A



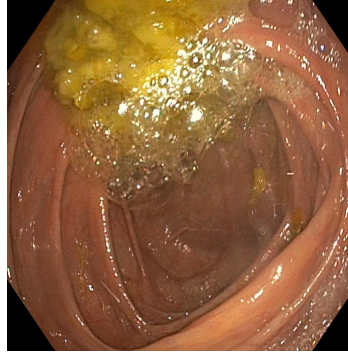

[1]



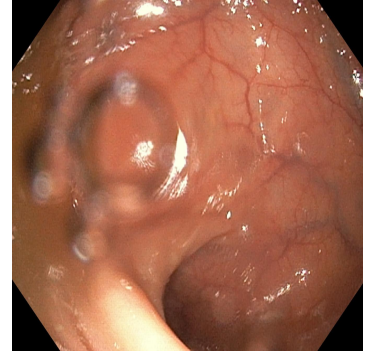

[2]



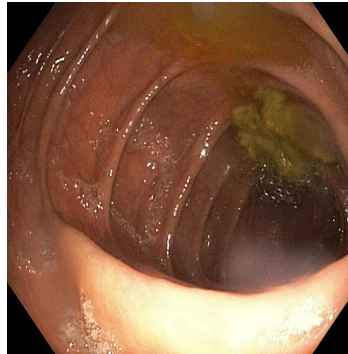

[3]



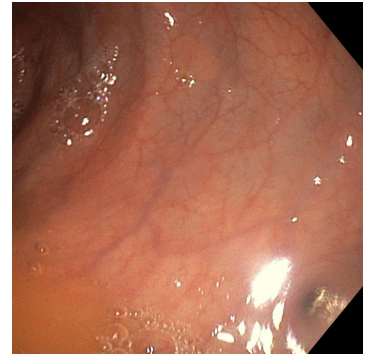

[4]



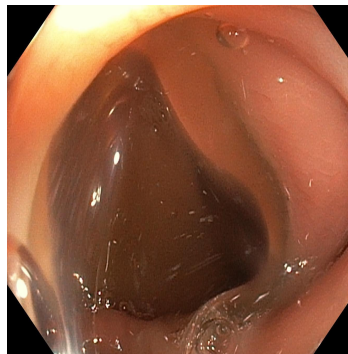

[5]



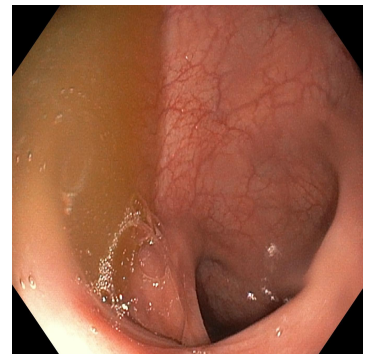

[6]

Signature \_\_\_\_\_ นวัศกิตติ พวงษ์

Reported by EndoCAPTURE