



โรงพยาบาลสมเด็จพระยุพราชอุบลราชธานี

193 หมู่ 13 ตำบลบัวขาว อำเภออุบลราชธานี จังหวัดอุบลราชธานี 46110

HN : 200373

Name : นางเกศราภรณ์ ช่อมะลิ

Gender : หญิง

Age : 52 ปี

Operation Date : 24-06-2568 ()

(Colonoscopy)

ENDOSCOPIST

นวัศกิตติ วาหงษ์

ASSISTANTS

N/A

ATTENDENT

นวัศกิตติ วาหงษ์

PATIENT IN: -

OPERATION TIME: -

WITHDRAWAL TIME: -

INSERTION TIME: -

PLACE:

ENDOSCOPE USED:

BRIEF HISTORY: Stool fiti test positive

INDICATION: CRC screening

Fit Positive

ANESTHESIA: TIVA

MEDICATION: Propofol

Fentanyl

PRE-DIAGNOSTIC: Stool fiti test positive

Boston Bowel Prep Score: -

BOWEL PREPARATION: Good

TECHNIQUE: None

FINDINGS:

Anal canal:

Normal

Rectum:

Normal

Sigmoid Colon:

Normal

Descending Colon:

Normal

Splenic flexure:

Normal

Transverse Colon:

Normal

Hepatic flexure:

Normal

Ascending Colon:

Normal

Appendiceal Orifice:

Normal

Cecum:

Normal

Terminal ileum:

Normal

POST-DIAGNOSTIC

Normal Colonoscopy

PROCEDURE

4523 Colonoscopy

COMPLICATION: None Complication

ESTIMATED BLOOD LOSS: N/A

BLOOD TRANSFUSION: N/A

PLAN: N/A



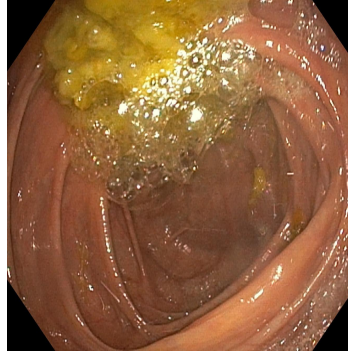

[1]



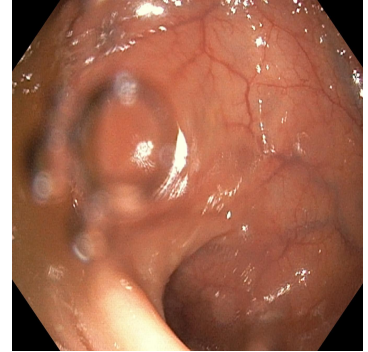

[2]



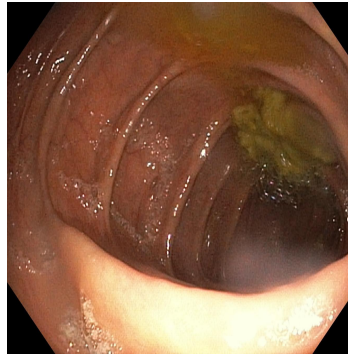

[3]



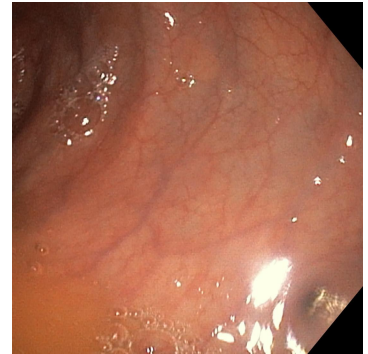

[4]



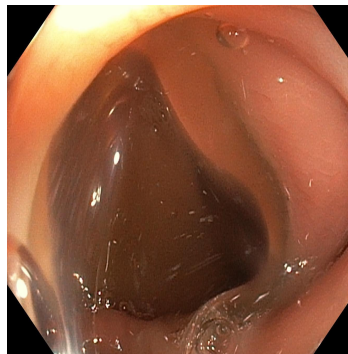

[5]



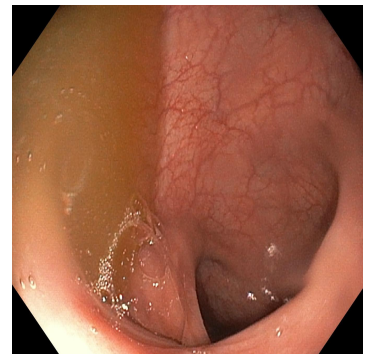

[6]

Signature _____ นวัศกิตติ วาหงษ์

Reported by EndoCAPTURE