



(Colonoscopy)

ENDOSCOPIST

ทวีศักดิ์ พวงษ์

ASSISTANTS

พว.สุภา ไชยสะอาด พว.จริญญา ไชยทอง ทวีศักดิ์ พวงษ์

ATTENDENT

PATIENT IN: -

OPERATION TIME : -

WITHDRAWAL TIME : -

INSERTION TIME : -

PLACE :

ENDOSCOPE USED :

BRIEF HISTORY : Stool fiti test positive

INDICATION : CRC screening

Fit Positive

ANESTHESIA : TIVA

MEDICATION : Fentanyl

Propofol

PRE-DIAGNOSTIC : Stool fiti test positive

Boston Bowel Prep Score : -

BOWEL PREPARATION : None

TECHNIQUE : None

FINDINGS:

Anal canal:

Normal

Rectum:

Normal

Sigmoid Colon:

Malignant polyp at sigmoid

Descending Colon:

Normal

Splenic flexure:

Normal

Transverse Colon:

polyp NICE II

Hepatic flexure:

Normal

Ascending Colon:

Normal

Appendiceal Orifice:

Normal

Cecum:

Normal

Terminal ileum:

Normal

POST-DIAGNOSTIC

Colonic polyp R/O malignant polyp

PROCEDURE

COMPLICATION : None Complication

ESTIMATED BLOOD LOSS : N/A

BLOOD TRANSFUSION : N/A

PLAN : N/A



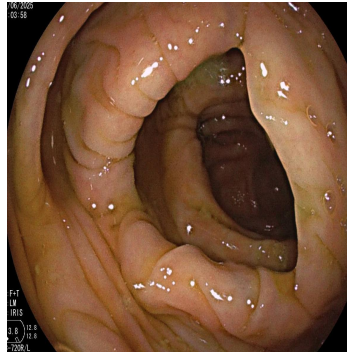

[1]



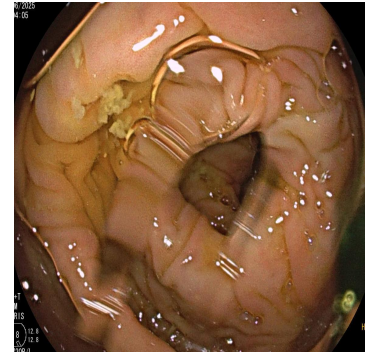

[2]



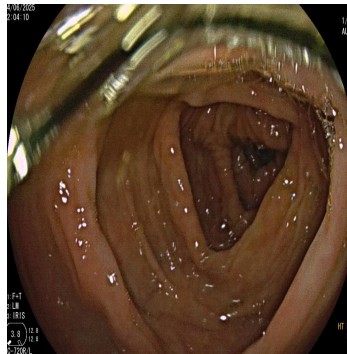

[3]



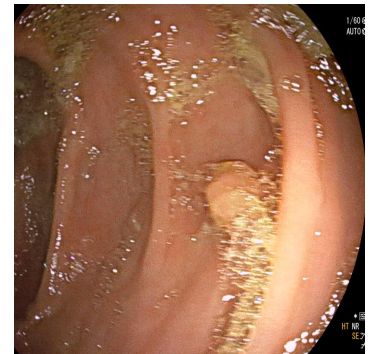

[4]



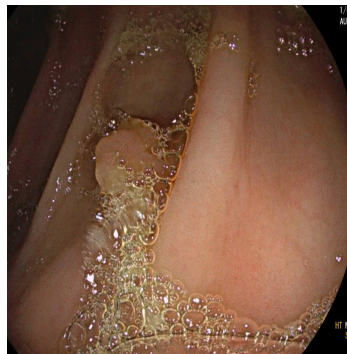

[5]



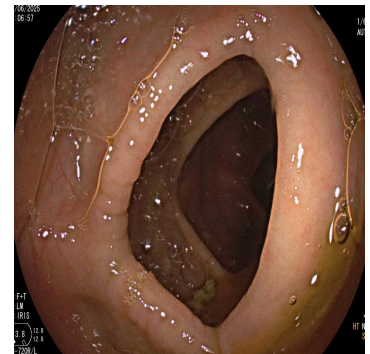

[6]



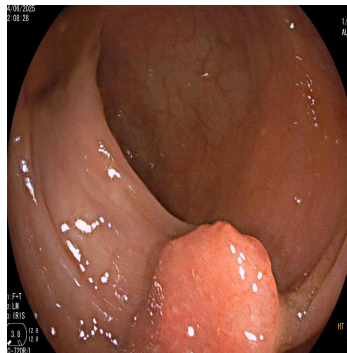

[7]



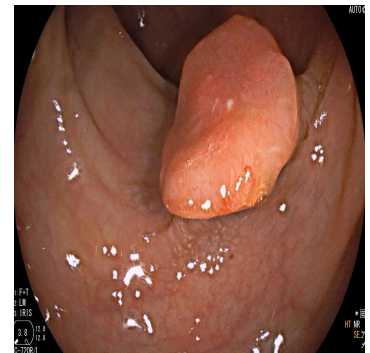

[8]

Signature _____ ทวีศักดิ์ พวงษ์

Reported by EndoCAPTURE



(Colonoscopy)



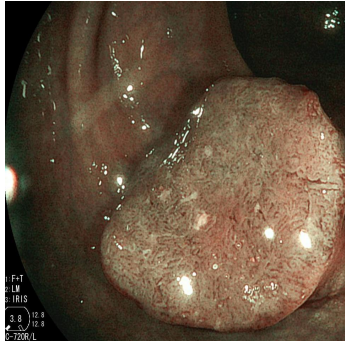

[9]



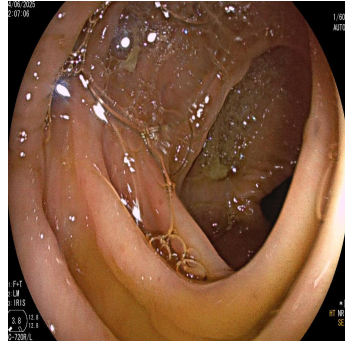

[10]



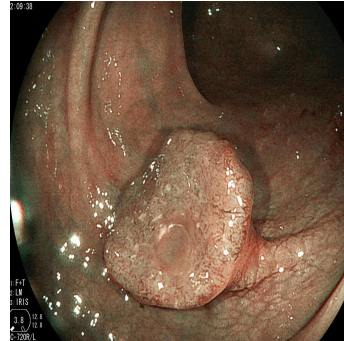

[11]



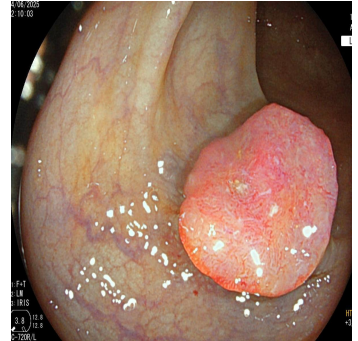

[12]



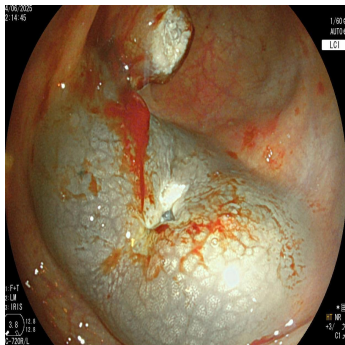

[13]



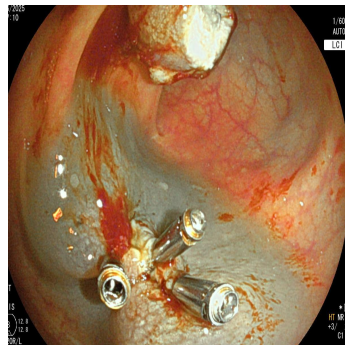

[14]



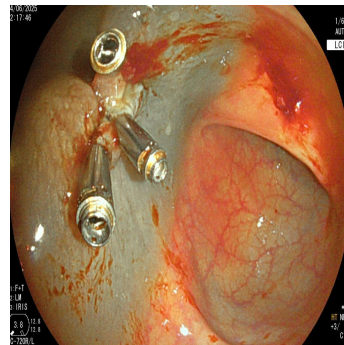

[15]



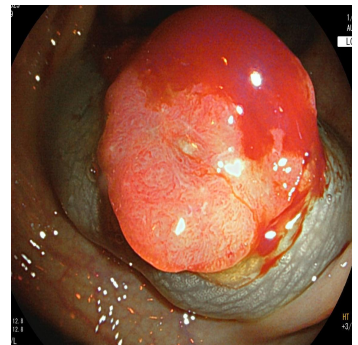

[16]



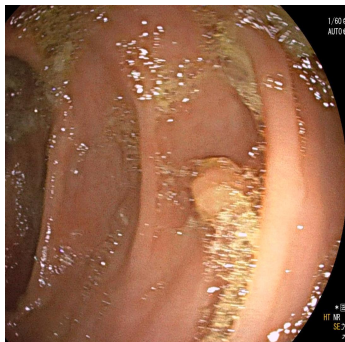

[17]



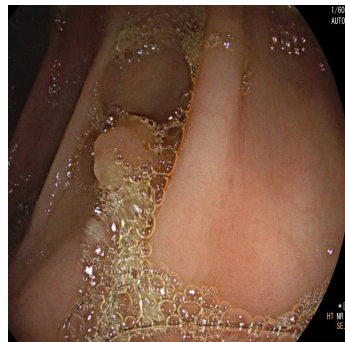

[18]



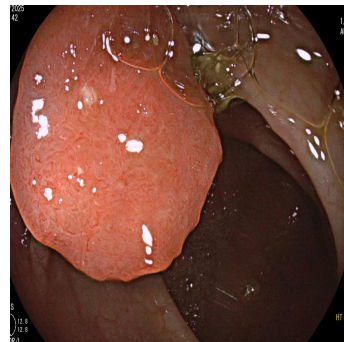

[19]



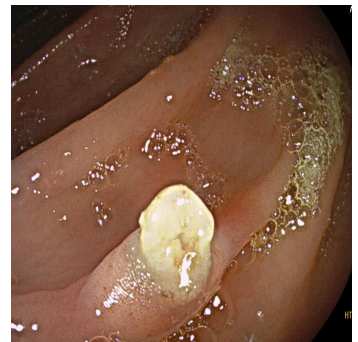

[20]



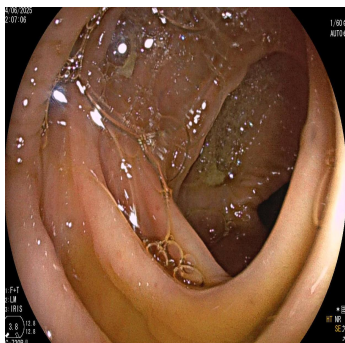

[21]



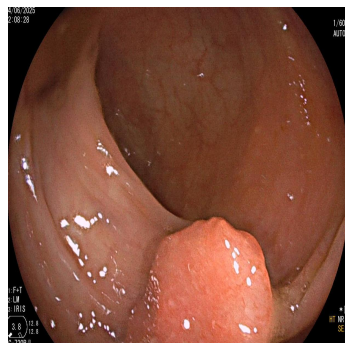

[22]



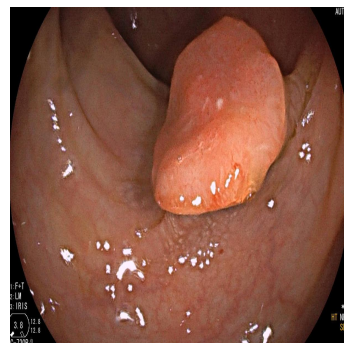

[23]



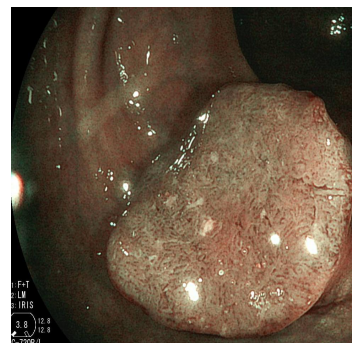

[24]



โรงพยาบาลสมเด็จพระยุพราชกุสินารายณ์

193 หมู่ 13 ตำบลบัวขาว อำเภอกุสินารายณ์ จังหวัดกาฬสินธุ์ 46110

HN : 200681

Name : นายธงชัย ศรีเลิศ

Gender : ชาย

Age : 63 ปี

Operation Date : 24-06-2568 ()

(Colonoscopy)



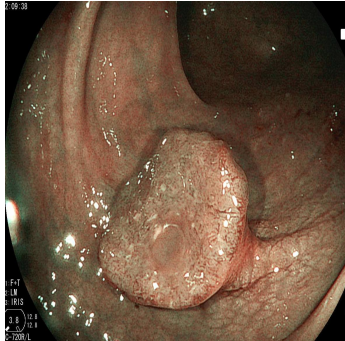

[25]



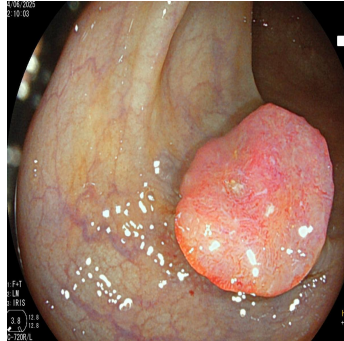

[26]



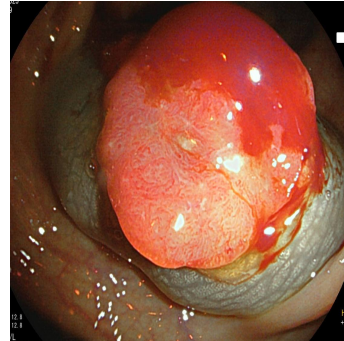

[27]



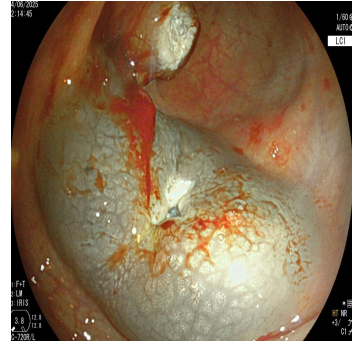

[28]



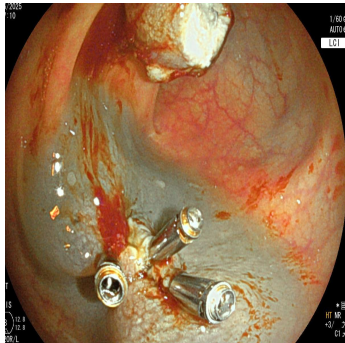

[29]



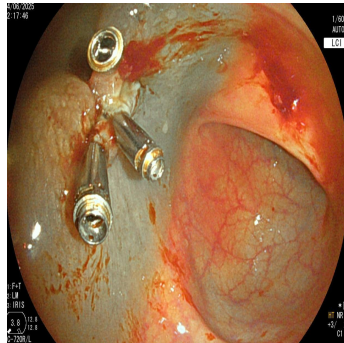

[30]

Signature _____ นวศักดิ์ พวงษ์

Reported by EndoCAPTURE