



(Colonoscopy)

ENDOSCOPIST

ทวีศักดิ์ พวงษ์

ASSISTANTS

พว.พิทักษ์ เขียนนอก พว.สุภา ไชยสะอาด ทวีศักดิ์ พวงษ์

ATTENDENT

PATIENT IN: -

OPERATION TIME : -

WITHDRAWAL TIME : -

INSERTION TIME : -

PLACE :

ENDOSCOPE USED :

BRIEF HISTORY : LGIB

INDICATION : LGIB

ANESTHESIA : TIVA

MEDICATION : Propofol
Fentanyl

PRE-DIAGNOSTIC :

Boston Bowel Prep Score : -

BOWEL PREPARATION : None

TECHNIQUE : None

FINDINGS:

Anal canal:	Normal
Rectum:	Normal
Sigmoid Colon:	Normal
Descending Colon:	Normal
Splenic flexure:	Normal
Transverse Colon:	Normal
Hepatic flexure:	Normal
Ascending Colon:	Normal
Appendiceal Orifice:	Normal
Cecum:	Normal
Terminal ileum:	Normal

POST-DIAGNOSTIC

I841 External hemorrhoids without
complication

PROCEDURE

COMPLICATION : None Complication

ESTIMATED BLOOD LOSS : N/A

BLOOD TRANSFUSION : N/A

PLAN : N/A



[1]



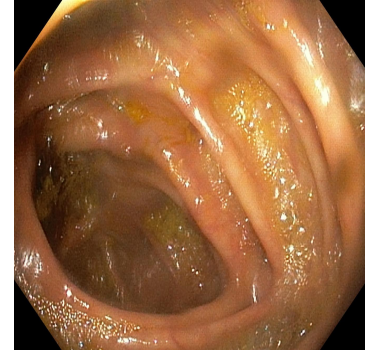

[2]



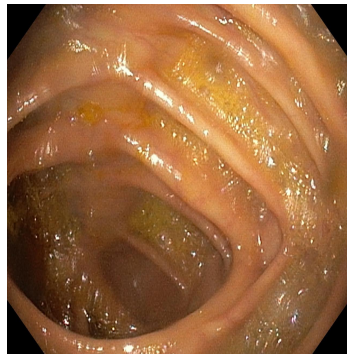

[3]



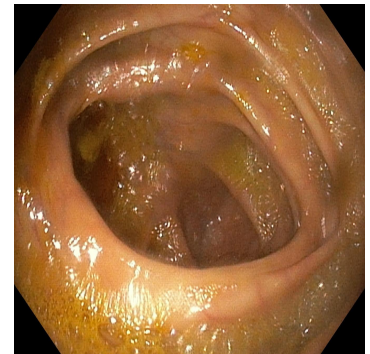

[4]



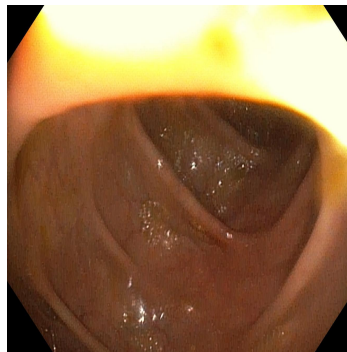

[5]



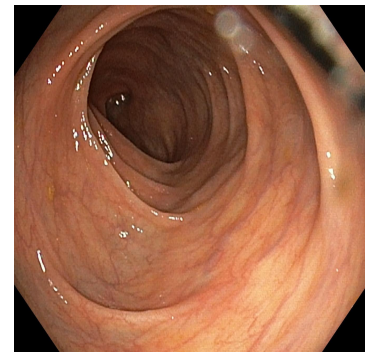

[6]



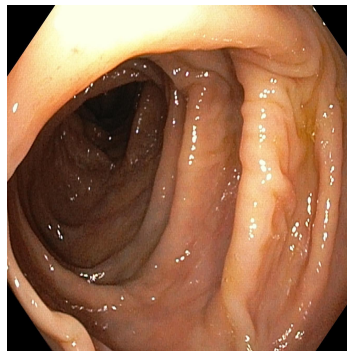

[7]



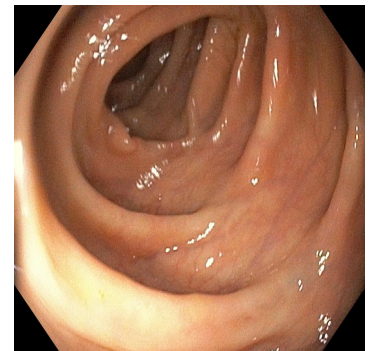

[8]



โรงพยาบาลสมเด็จพระยุพราชกุสินารายณ์

193 หมู่ 13 ตำบลบัวขาว อำเภอกุสินารายณ์ จังหวัดกาฬสินธุ์ 46110

HN : 200781

Name : นายพูนศักดิ์ พิณรัฐพงศ์

Gender : ชาย

Age : 49 ปี

Operation Date : 30-06-2568 ()

(Colonoscopy)



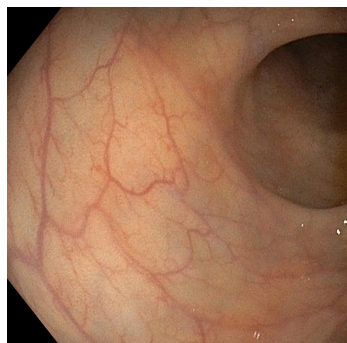

[9]



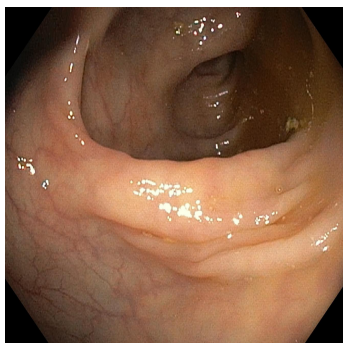

[10]



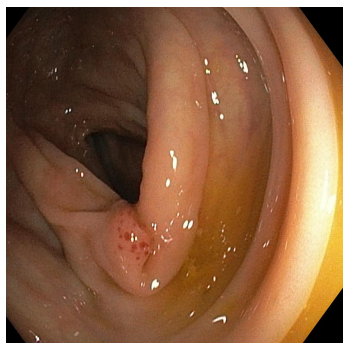

[11]



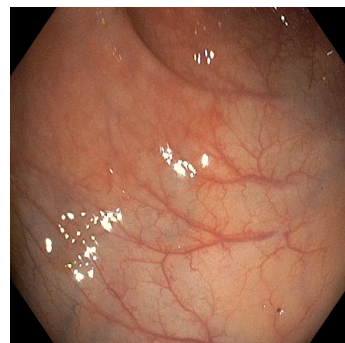

[12]



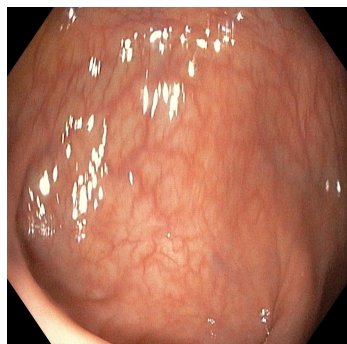

[13]



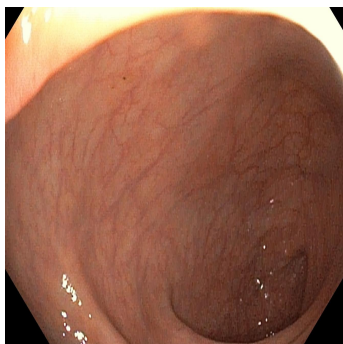

[14]



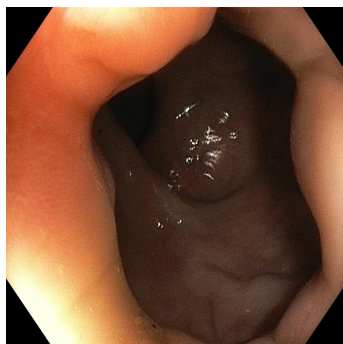

[15]



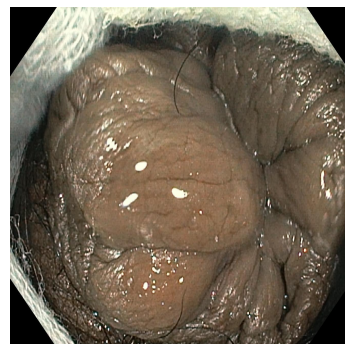

[16]



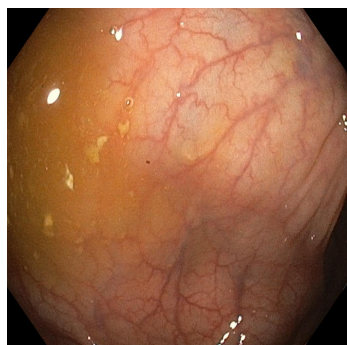

[17]

Signature _____ นวศักดิ์ พากงษ์

Reported by EndoCAPTURE