



โรงพยาบาลสมเด็จพระยุพราชอุบลราชธานี

193 หมู่ 13 ตำบลบัวขาว อำเภออุบลราชธานี จังหวัดอุบลราชธานี 46110

HN : 28998

Name : นายนิเวศ กมลโชติ

Gender : ชาย

Age : 61 ปี

Operation Date : 02-07-2568 ()

(Colonoscopy)

ENDOSCOPIST

พญ.จุฑามาศ ปัทม

ASSISTANTS

พว.ทิพวรรณ จันทะไทย พว.จริญญา ไชยทอง พญ.จุฑามาศ ปัทม

ATTENDENT

PATIENT IN: -
OPERATION TIME : -
WITHDRAWAL TIME : -
INSERTION TIME : -
PLACE :
ENDOSCOPE USED :
BRIEF HISTORY :
INDICATION : rectal cancer
ANESTHESIA : N/A
MEDICATION : N/A
Boston Bowel Prep Score : -
BOWEL PREPARATION : None
TECHNIQUE : None
FINDINGS:

Anal canal:	Normal
Rectum:	Normal
Sigmoid Colon:	Normal
Descending Colon:	Normal
Splenic flexure:	Normal
Transverse Colon:	Normal
Hepatic flexure:	Normal
Ascending Colon:	Normal
Appendiceal Orifice:	Normal
Cecum:	Normal
Terminal ileum:	Normal

POST-DIAGNOSTIC

Normal Colonoscopy

PROCEDURE

4523 Colonoscopy

COMPLICATION : None Complication

ESTIMATED BLOOD LOSS : N/A

BLOOD TRANSFUSION : N/A

PLAN : N/A



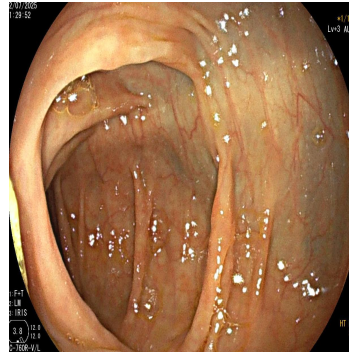

[1]Cecum



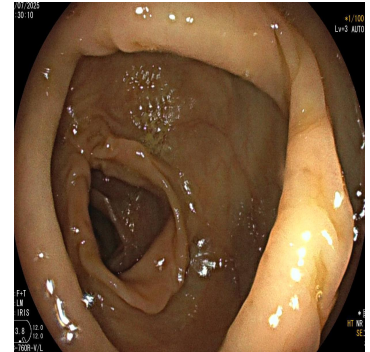

[2]Transverse Colon



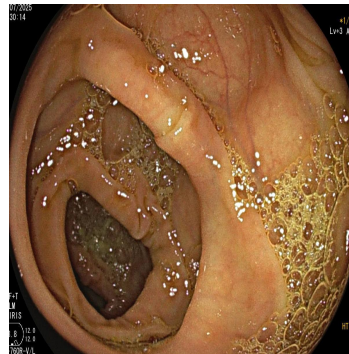

[3]Descending Colon



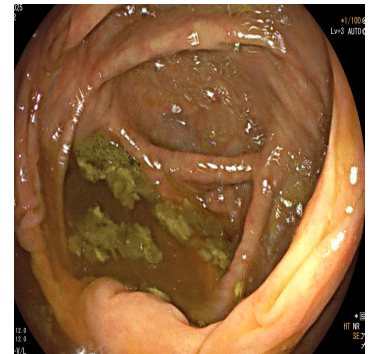

[4]Cecum



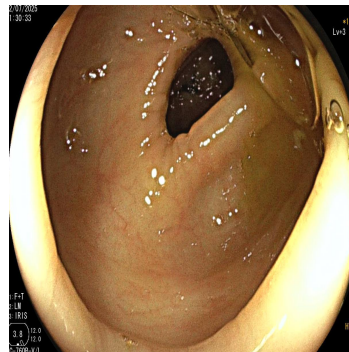

[5]Ascending Colon



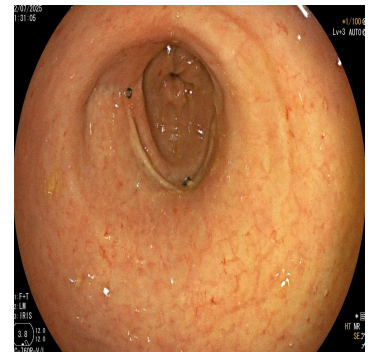

[6]Rectum

Signature _____ พญ.จุฑามาศ ปัทม

Reported by EndoCAPTURE