



(Colonoscopy)

ENDOSCOPIST
นวิศภัคดี พวงพงษ์

ASSISTANTS
N/A

ATTENDENT
นวิศภัคดี พวงพงษ์

PATIENT IN: -
OPERATION TIME: -
WITHDRAWAL TIME: -
INSERTION TIME: -
PLACE:
ENDOSCOPE USED:
BRIEF HISTORY: Chronic diarrhea
INDICATION: Diarrhea
ANESTHESIA: TIVA
MEDICATION: Propofol
PRE-DIAGNOSTIC:
Boston Bowel Prep Score: -
BOWEL PREPARATION: None
TECHNIQUE: None
FINDINGS:

Anal canal:	Normal
Rectum:	Normal
Sigmoid Colon:	Normal
Descending Colon:	Normal
Splenic flexure:	Normal
Transverse Colon:	Normal
Hepatic flexure:	Normal
Ascending Colon:	Normal
Appendiceal Orifice:	Normal
Cecum:	Normal
Terminal ileum:	Normal

POST-DIAGNOSTIC
Normal Colonoscopy
PROCEDURE
4523 Colonoscopy

COMPLICATION: None Complication
ESTIMATED BLOOD LOSS: N/A
BLOOD TRANSFUSION: N/A
PLAN: N/A

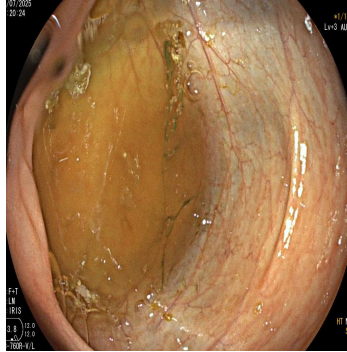

[1]

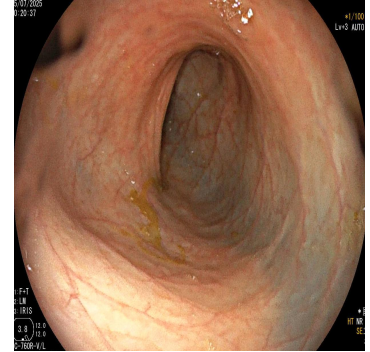

[2]

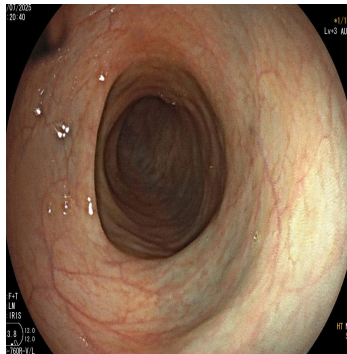

[3]

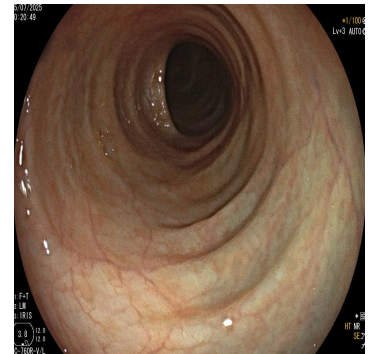

[4]

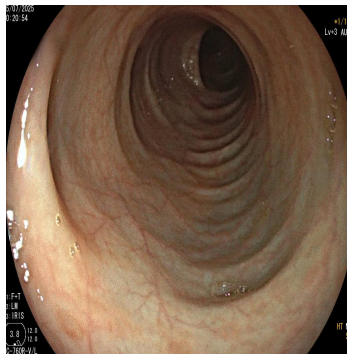

[5]

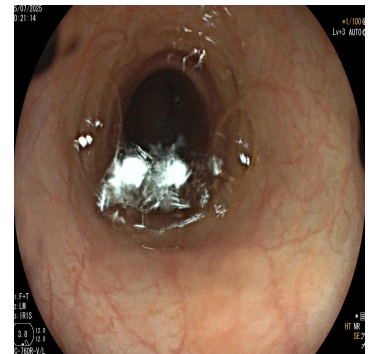

[6]

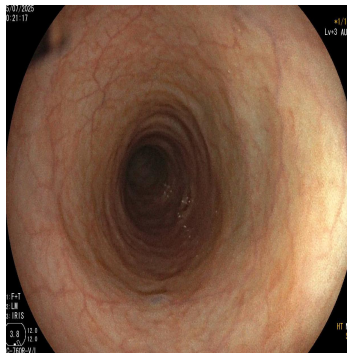

[7]

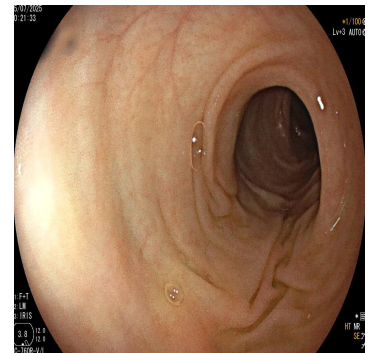

[8]

Signature _____ นวิศภัคดี พวงพงษ์

Reported by EndoCAPTURE



โรงพยาบาลสมเด็จพระยุพราชสุรินทร์

193 หมู่ 13 ตำบลบัวขาว อำเภอสุรินทร์ จังหวัดสุรินทร์ 46110

HN : 87121

Name : นางสาว เนตรคุณ

Gender : หญิง

Age : 46 ปี

Operation Date : 15-07-2568 ()

(Colonoscopy)

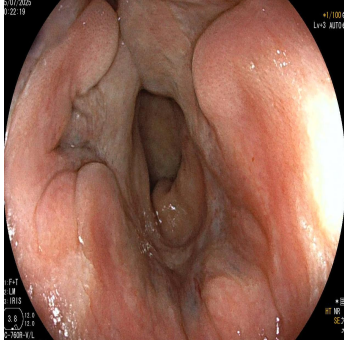

[9]

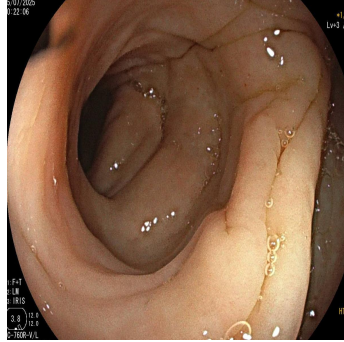

[10]

Signature _____ นวัตกรรมี พวงษ์

Reported by EndoCAPTURE