



**(Colonoscopy)**

**ENDOSCOPIST**  
นวิศภัคดี พวงษ์

**ASSISTANTS**  
N/A

**ATTENDENT**  
นวิศภัคดี พวงษ์

**PATIENT IN:** -  
**OPERATION TIME:** -  
**WITHDRAWAL TIME:** -  
**INSERTION TIME:** -  
**PLACE:**  
**ENDOSCOPE USED:**  
**BRIEF HISTORY:** Chronic diarrhea  
**INDICATION:** Diarrhea  
**ANESTHESIA:** TIVA  
**MEDICATION:** Propofol  
**PRE-DIAGNOSTIC:**  
**Boston Bowel Prep Score:** -  
**BOWEL PREPARATION:** None  
**TECHNIQUE:** None  
**FINDINGS:**

<b>Anal canal:</b>	<b>Normal</b>
<b>Rectum:</b>	<b>Normal</b>
<b>Sigmoid Colon:</b>	<b>Normal</b>
<b>Descending Colon:</b>	<b>Normal</b>
<b>Splenic flexure:</b>	<b>Normal</b>
<b>Transverse Colon:</b>	<b>Normal</b>
<b>Hepatic flexure:</b>	<b>Normal</b>
<b>Ascending Colon:</b>	<b>Normal</b>
<b>Appendiceal Orifice:</b>	<b>Normal</b>
<b>Cecum:</b>	<b>Normal</b>
<b>Terminal ileum:</b>	<b>Normal</b>

**POST-DIAGNOSTIC**  
**Normal Colonoscopy**  
**PROCEDURE**  
**4523 Colonoscopy**

**COMPLICATION:** None Complication  
**ESTIMATED BLOOD LOSS:** N/A  
**BLOOD TRANSFUSION:** N/A  
**PLAN:** N/A

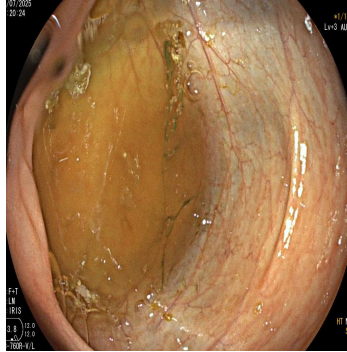

[1]

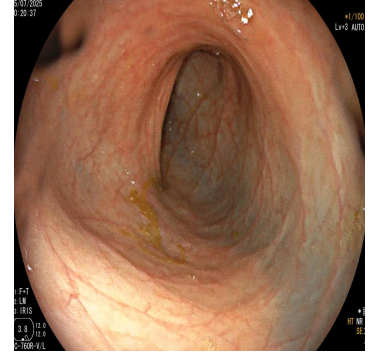

[2]

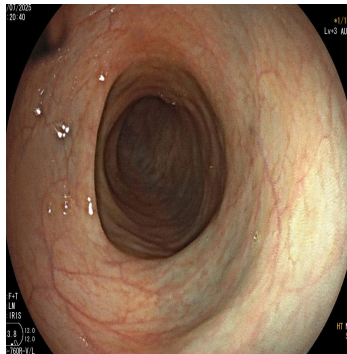

[3]

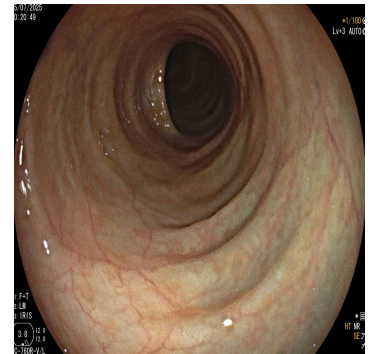

[4]

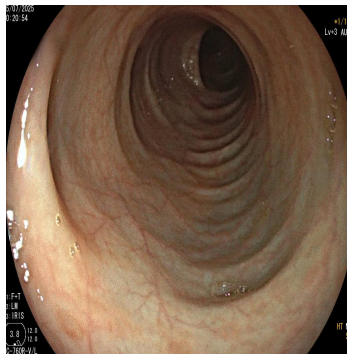

[5]

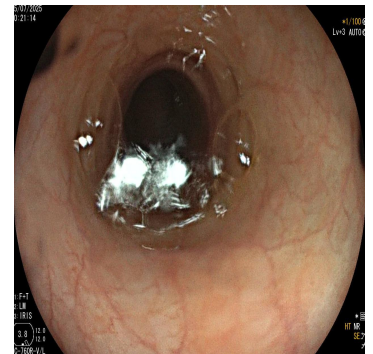

[6]

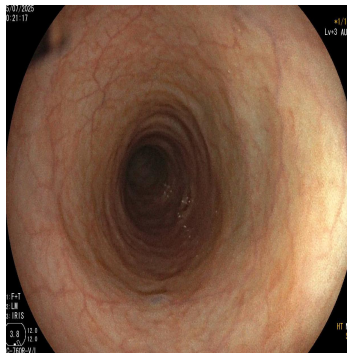

[7]

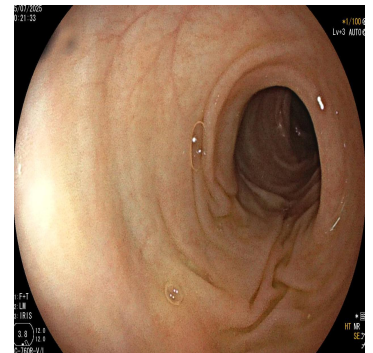

[8]

Signature \_\_\_\_\_ นวิศภัคดี พวงษ์

Reported by EndoCAPTURE



โรงพยาบาลสมเด็จพระยุพราชสุรินทร์

193 หมู่ 13 ตำบลบัวขาว อำเภอสุรินทร์ จังหวัดสุรินทร์ 46110

HN : 87121

Name : นางสาว เนตรคุณ

Gender : หญิง

Age : 46 ปี

Operation Date : 15-07-2568 ()

(Colonoscopy)

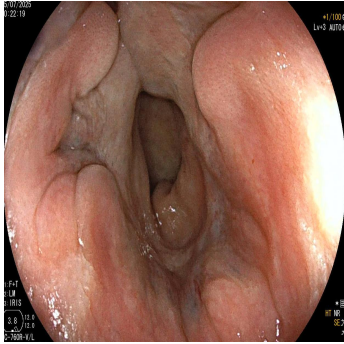

[9]

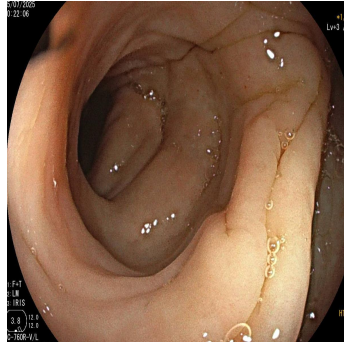

[10]

Signature \_\_\_\_\_ นวัตกรรมี พวงษ์

Reported by EndoCAPTURE