



โรงพยาบาลสมเด็จพระยุพราชนครไทย

เลขที่ 111 หมู่ 7 ถนนอุดรดำริห์ ตำบลนครไทย อำเภอ นครไทย
จังหวัดพิษณุโลก รหัสไปรษณีย์ 65120

HN : 36001222

Name : นายสำราญ เมืองพระผาง

Gender : ชาย

Age : 66 ปี

Operation Date : 03-05-2568 (08:09:38)

โครงการคัดกรองมะเร็งลำไส้ (Colonoscopy Screening)

Screening Report (Colonoscopy)

ENDOSCOPIST

พญ.ณิชา ธีรารณ

ASSISTANTS

N/A

ATTENDENT

PATIENT IN: 08:09:38

OPERATION TIME : 08:09:38 - 08:26:15 (16
Minutes)

WITHDRAWAL TIME :

INSERTION TIME :

PLACE : Station 1

ENDOSCOPE USED : medica SN 00000 [medica]

BRIEF HISTORY : Positive FIT

INDICATION : Fit Positive

ANESTHESIA : IV sedation
by anesthesiologist

MEDICATION : N/A

PRE-DIAGNOSTIC : Positive FIT

BOWEL PREPARATION : Good

TECHNIQUE : None

FINDINGS:

Anal canal:

Three large external
hemorrhoids without
bleeding were seen.

Rectum:

Normal

Sigmoid Colon:

Few diverticula without
bleeding were seen.

Descending Colon:

Few diverticula without
bleeding were seen.

Splenic flexure:

Normal

Transverse Colon:

Few diverticula without
bleeding were seen.

Hepatic flexure:

Normal

Ascending Colon:

Few diverticula without
bleeding were seen.

Appendiceal Orifice:

Normal

Cecum:

A few diverticula without
bleeding were seen.

Terminal ileum:

Normal IC valve

POST-DIAGNOSTIC

Colonic diverticulosis

I841 External hemorrhoids without
complication

PROCEDURE

4523 Colonoscopy

COMPLICATION : No Immediate Complication

ESTIMATED BLOOD LOSS : N/A

BLOOD TRANSFUSION : N/A

PLAN : N/A



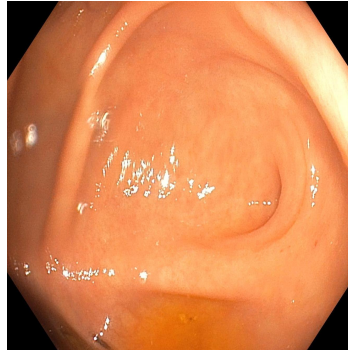

[1]



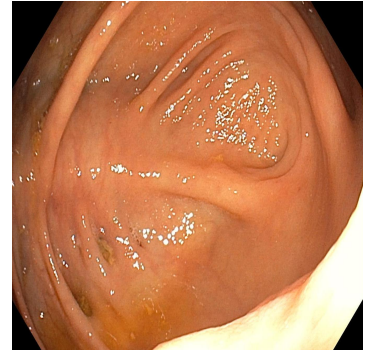

[2]



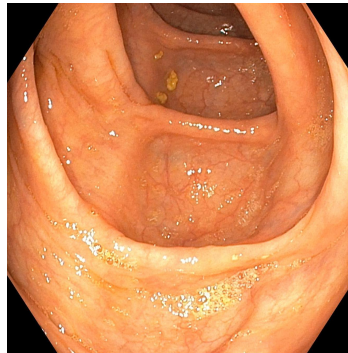

[3]



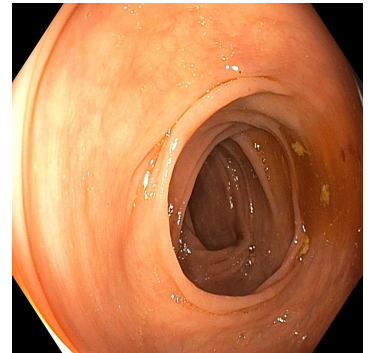

[4]



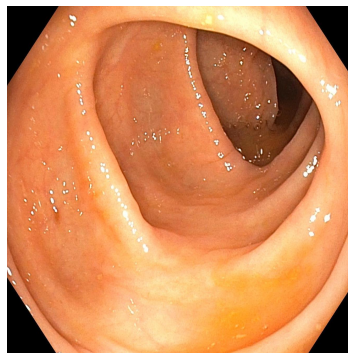

[5]



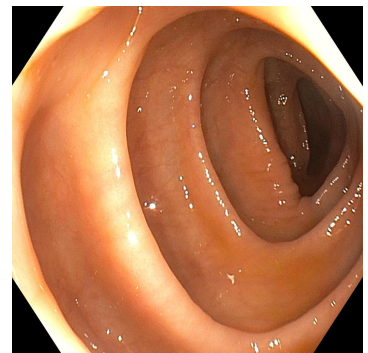

[6]



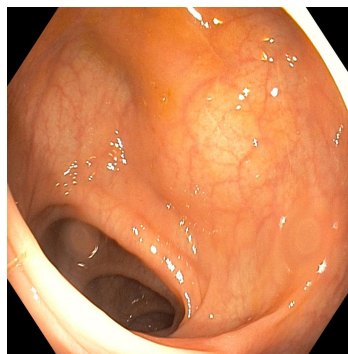

[7]



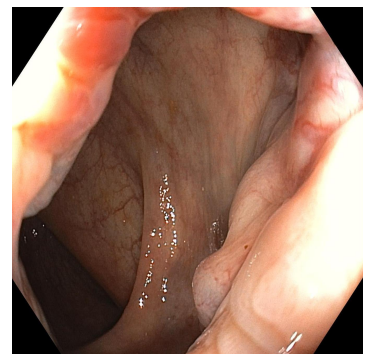

[8]

Signature

ณิชา ธีรารณ

พญ.ณิชา ธีรารณ

Reported by EndoCAPTURE