



โรงพยาบาลสมเด็จพระยุพราชนครไทย

เลขที่ 111 หมู่ 7 ถนนอุดรดำริห์ ตำบลนครไทย อำเภอ นครไทย
จังหวัดพิษณุโลก รหัสไปรษณีย์ 65120

HN : 37000178

Name : นางละอ อธิกาน

Gender : หญิง

Age : 68 ปี

Operation Date : 03-05-2568 (13:03:34)

โครงการคัดกรองมะเร็งลำไส้ (Colonoscopy Screening)

Screening Report (Colonoscopy)

ENDOSCOPIST

นพ.สมชัย พูลล้น

ASSISTANTS

N/A

ATTENDENT

PATIENT IN: 13:03:34

OPERATION TIME : 13:03:34 - 13:20:26 (16
Minutes)

WITHDRAWAL TIME :

INSERTION TIME :

PLACE : Station02

ENDOSCOPE USED : medica SN 00000 [medica]

BRIEF HISTORY : FIT test positive, no symptom

INDICATION : Fit Positive

ANESTHESIA : TIVA

MEDICATION : Propofol 50 mg.

Dormicum 2.5 mg.

Fentanyl 75 mcg.

PRE-DIAGNOSTIC : FIT test positive

BOWEL PREPARATION : Good

TECHNIQUE : None

FINDINGS:

Anal canal:	Normal
Rectum:	Normal
Sigmoid Colon:	Normal
Descending Colon:	Normal
Splenic flexure:	Normal
Transverse Colon:	Small sessile polyp, NICE I
Hepatic flexure:	Normal
Ascending Colon:	Normal
Appendiceal Orifice:	Normal
Cecum:	Normal
Terminal ileum:	N/A

POST-DIAGNOSTIC

K635 Colonic polyp

Polypectomy sessile polyp at transverse colon
with cold snare, then clip 16 mm was applied,
no immediate active bleeding

PROCEDURE

4542 Polypectomy

COMPLICATION : None Complication

ESTIMATED BLOOD LOSS : 1 ml.

BLOOD TRANSFUSION : N/A

PLAN : Await for histopathology result



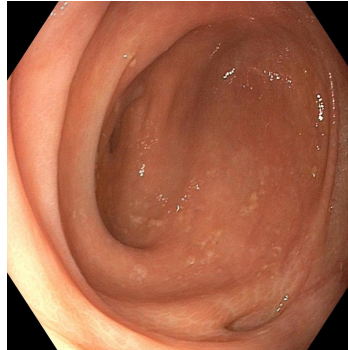

[1]Appendiceal Orifice



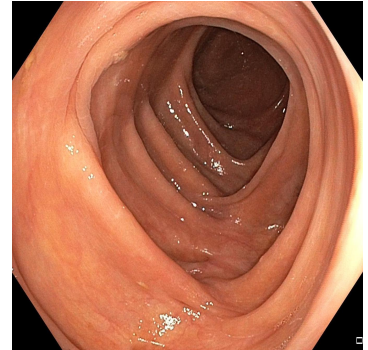

[2]Ascending Colon



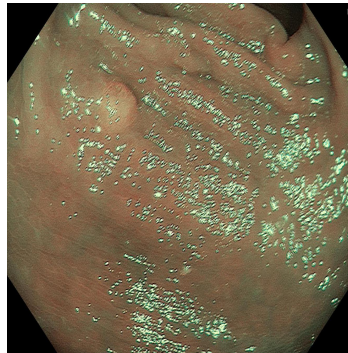

[3]Transverse Colon
Polyp



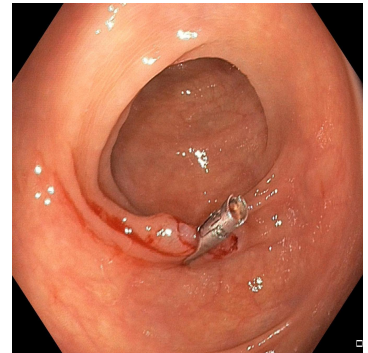

[4]Transverse Colon
S/P polypectomy



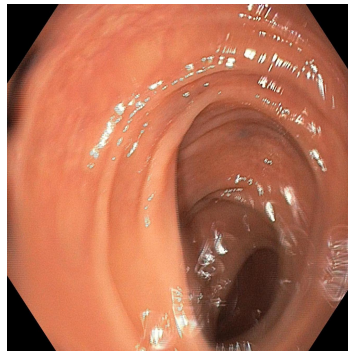

[5]Descending Colon



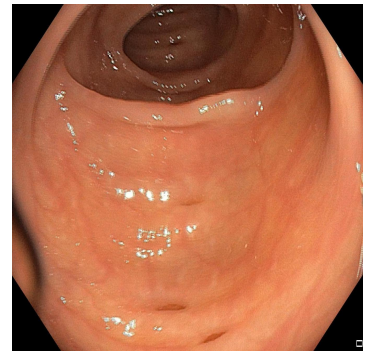

[6]Descending Colon



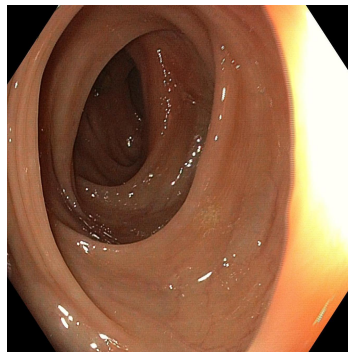

[7]Sigmoid Colon



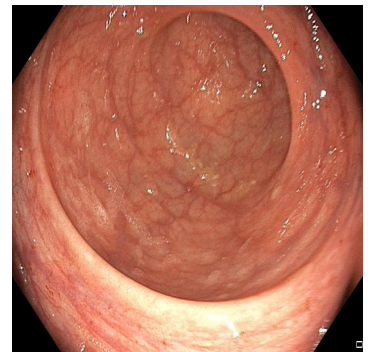

[8]Rectum

Signature

นพ.สมชัย พูลล้น

Reported by EndoCAPTURE