



โรงพยาบาลสมเด็จพระยุพราชนครไทย

เลขที่ 111 หมู่ 7 ถนนอุดรดำริห์ ตำบลนครไทย อำเภอ นครไทย
จังหวัดพิษณุโลก รหัสไปรษณีย์ 65120

HN : 37003212

Name : นายชม เพ็งพ่อง

Gender : ชาย

Age : 67 ปี

Operation Date : 03-05-2568 (14:33:24)

โครงการคัดกรองมะเร็งลำไส้ (Colonoscopy Screening)

Screening Report (Colonoscopy)

ENDOSCOPIST

น.พ.ภูวพัศ พิศุทธกุล

ASSISTANTS

N/A

ATTENDENT

PATIENT IN: 14:33:24

OPERATION TIME : 14:33:24 - 14:50:29 (17
Minutes)

WITHDRAWAL TIME :

INSERTION TIME :

PLACE : screening

ENDOSCOPE USED : medica SN 00000 [medica]

BRIEF HISTORY : Hx of advanced adenoma

INDICATION : Surveillance colonoscopy

ANESTHESIA : IV sedation

MEDICATION : N/A

PRE-DIAGNOSTIC :

BOWEL PREPARATION : Good

TECHNIQUE : None

FINDINGS:

Anal canal:

Normal

Rectum:

Normal

Sigmoid Colon:

Normal

Descending Colon:

A 3mm sessile polyp.

Splenic flexure:

Normal

Transverse Colon:

A 3mm sessile polyp and
a 4mm subpedunculated
polyp.

Hepatic flexure:

Normal

Ascending Colon:

Normal

Appendiceal Orifice:

Normal

Cecum:

Normal

Terminal ileum:

Normal

POST-DIAGNOSTIC

Three colonic polyps

PROCEDURE

4523 Colonoscopy

4542 Polypectomy

Polypectomy at sessile polyp of descending
colon and transverse colon. Hot snare
polypectomy at subpedunculated polyp at
transverse colon.

COMPLICATION : None Complication

ESTIMATED BLOOD LOSS : N/A

BLOOD TRANSFUSION : N/A

PLAN : N/A



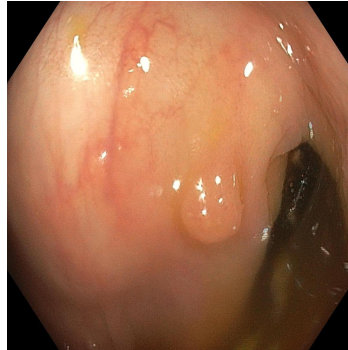

[1]Descending Colon
Polyp at descending colon



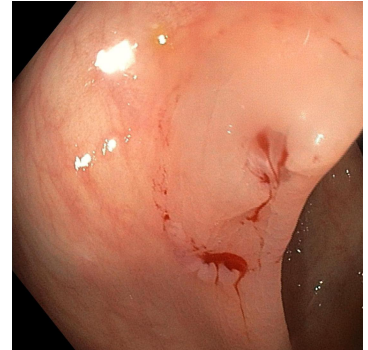

[2]DC S/P polypectomy



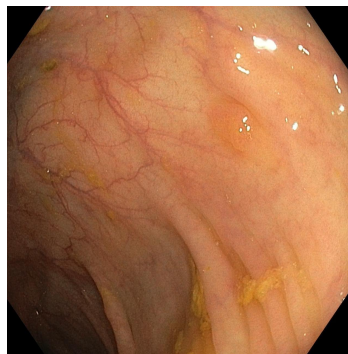

[3]Polyp at transverse colon



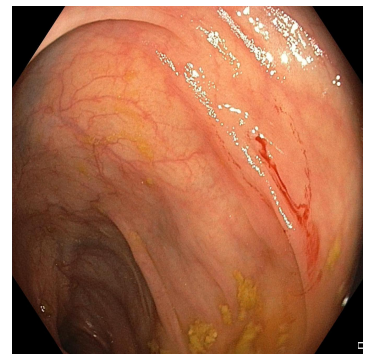

[4]TC S/P polypectomy



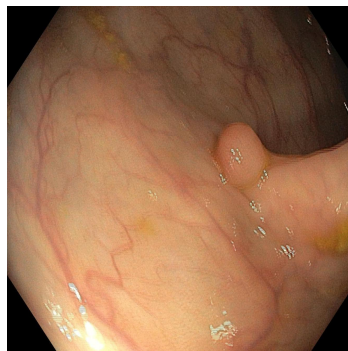

[5]Polyp at transverse colon



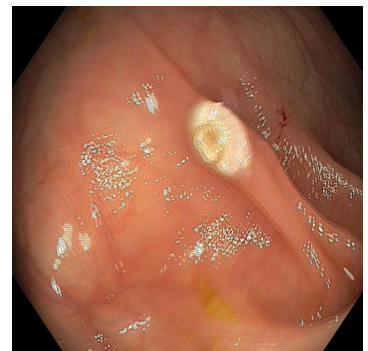

[6]TC S/P polypectomy



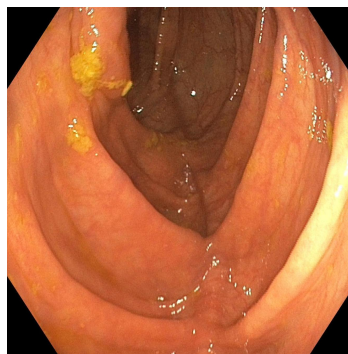

[7]Ascending Colon



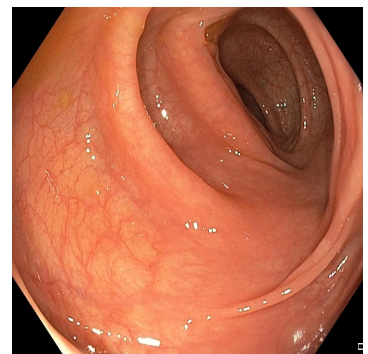

[8]Sigmoid Colon

Signature

น.พ.ภูวพัศ พิศุทธกุล

Reported by EndoCAPTURE