



โรงพยาบาลสมเด็จพระยุพราชนครไทย

เลขที่ 111 หมู่ 7 ถนนอุดรดำริห์ ตำบลนครไทย อำเภอ นครไทย
จังหวัดพิษณุโลก รหัสไปรษณีย์ 65120

HN : 41002821

Name : นางได้ วงศ์วิริยชาติ

Gender : หญิง

Age : 62 ปี

Operation Date : 03-05-2568 (13:57:44)

โครงการคัดกรองมะเร็งลำไส้ (Colonoscopy Screening)

Screening Report (Colonoscopy)

ENDOSCOPIST

พญ.ณิชา ธีราน

ASSISTANTS

คุณขวัญฤทัย

ATTENDENT

PATIENT IN: 13:57:44

OPERATION TIME : 13:57:44 - 14:07:13 (9 Minutes)

WITHDRAWAL TIME : 14:01:36 - 14:07:13 (5 Minutes)

INSERTION TIME : 13:57:44 - 14:01:36 (3 Minutes)

PLACE : Station 1

ENDOSCOPE USED : medica SN 00000 [medica]

BRIEF HISTORY : Anemia, positive FIT

INDICATION : Fit Positive

ANESTHESIA : IV sedation
by anesthesiologist

MEDICATION : N/A

PRE-DIAGNOSTIC : Anemia, positive FIT

BOWEL PREPARATION : Good PEG

TECHNIQUE : None

FINDINGS:

Anal canal: Two small internal hemorrhoids without bleeding were seen.

Rectum: Normal

Sigmoid Colon: Normal

Descending Colon: Normal

Splenic flexure: Normal

Transverse Colon: Normal

Hepatic flexure: Normal

Ascending Colon: Normal

Appendiceal Orifice: Normal

Cecum: Normal

Terminal ileum: Normal IC valve

POST-DIAGNOSTIC

I842 Internal hemorrhoids without complication

PROCEDURE

4523 Colonoscopy

COMPLICATION : No Immediate Complication

ESTIMATED BLOOD LOSS : N/A

BLOOD TRANSFUSION : N/A

PLAN : N/A



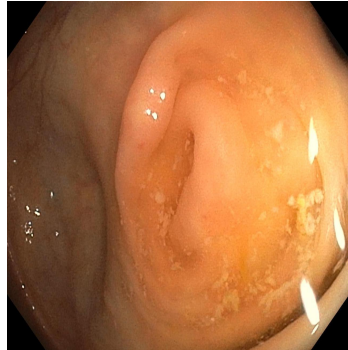

[1]



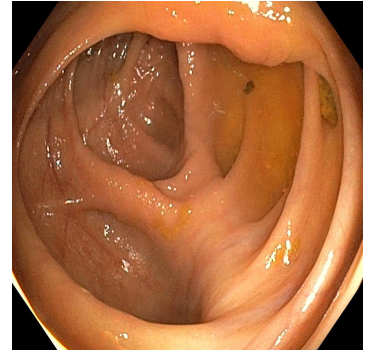

[2]



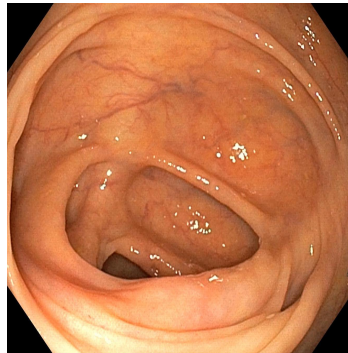

[3]



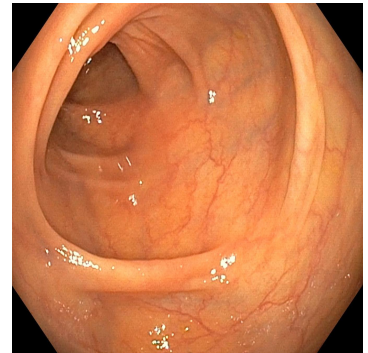

[4]



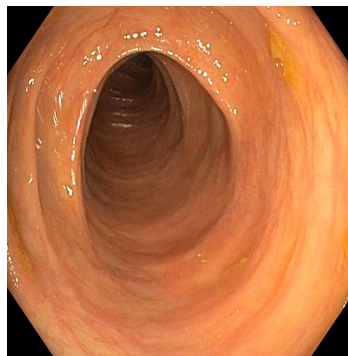

[5]



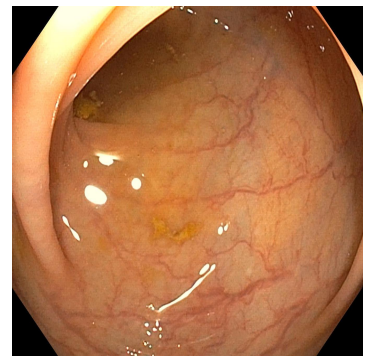

[6]



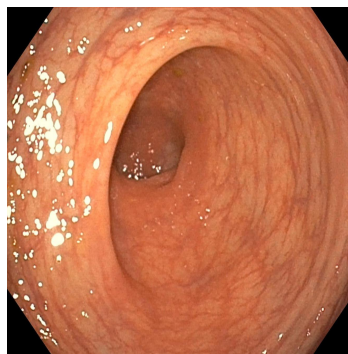

[7]



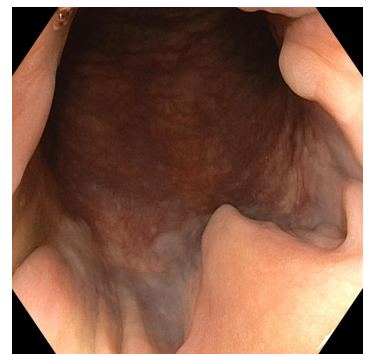

[8]

Signature

ณิชา ธีราน

พญ.ณิชา ธีราน

Reported by EndoCAPTURE