



โรงพยาบาลสมเด็จพระยุพราชนครไทย

เลขที่ 111 หมู่ 7 ถนนอุดรดำริห์ ตำบลนครไทย อำเภอ นครไทย
จังหวัดพิษณุโลก รหัสไปรษณีย์ 65120

HN : 42004827

Name : นางบังอร ตัวงหลิว

Gender : หญิง

Age : 60 ปี

Operation Date : 03-05-2568 (08:33:54)

โครงการคัดกรองมะเร็งลำไส้ (Colonoscopy Screening)

Screening Report (Colonoscopy)

ENDOSCOPIST

ชุตินา เพชรฤา

ASSISTANTS

N/A

ATTENDENT

PATIENT IN: 08:33:54

OPERATION TIME : 08:33:54 - 08:50:13 (16
Minutes)

WITHDRAWAL TIME :

INSERTION TIME :

PLACE : Station 1

ENDOSCOPE USED : medica SN 00000 [medica]

BRIEF HISTORY : Abdominal pain

INDICATION : Abdominal pain

ANESTHESIA : N/A

MEDICATION : N/A

PRE-DIAGNOSTIC : Abdominal pain

BOWEL PREPARATION : Good PEG

TECHNIQUE : None

FINDINGS:

Anal canal:

Normal

Rectum:

Normal

Sigmoid Colon:

Few diverticulum, sessile
polyp 3 mm at 35 cm.
from AV --> cold snare
polypectomy

Descending Colon:

Normal

Splenic flexure:

Normal

Transverse Colon:

Normal

Hepatic flexure:

Normal

Ascending Colon:

Normal

Appendiceal Orifice:

Normal

Cecum:

Normal

Terminal ileum:

Normal

POST-DIAGNOSTIC

K635 Colonic polyp

Sigmoid diverticulosis

PROCEDURE

4542 Polypectomy

COMPLICATION : No Immediate Complication

ESTIMATED BLOOD LOSS : N/A

BLOOD TRANSFUSION : N/A

PLAN : N/A



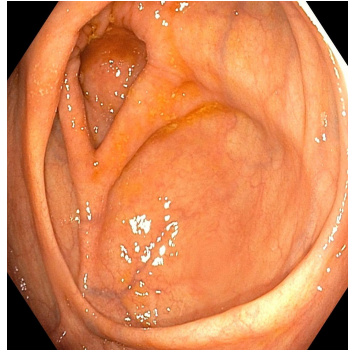

[1]Cecum



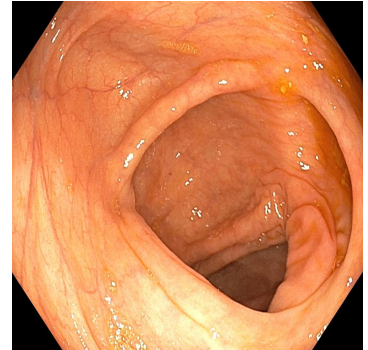

[2]Ascending Colon



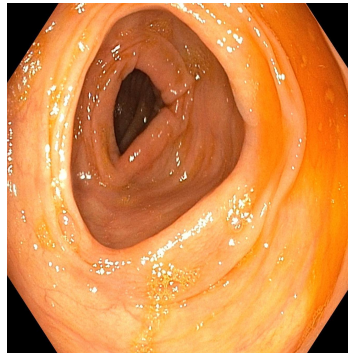

[3]Transverse Colon



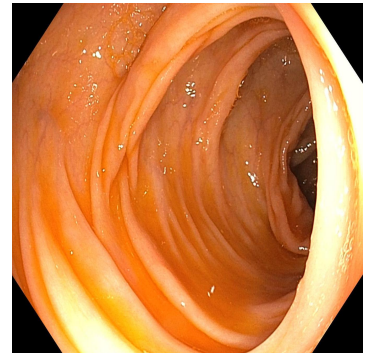

[4]Descending Colon



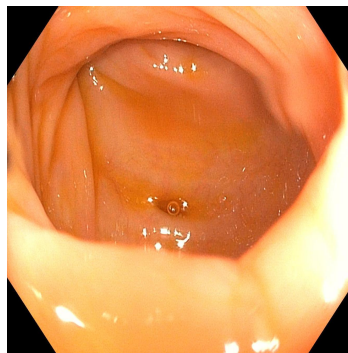

[5]Sigmoid Colon
diverticulum



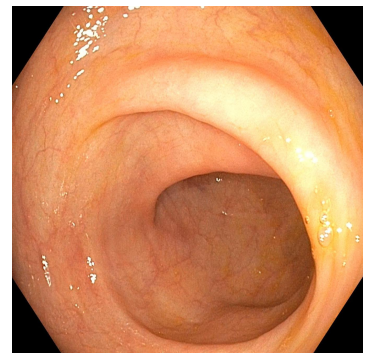

[6]Sigmoid Colon



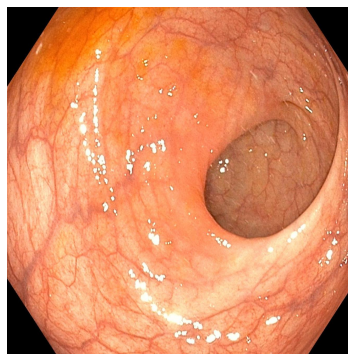

[7]Rectum



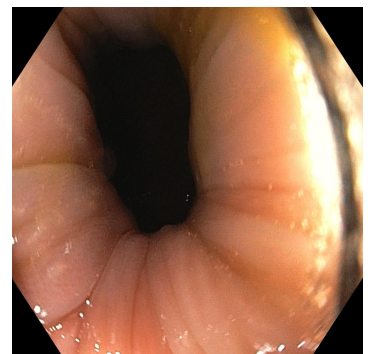

[8]Anal canal

Signature

ชุตินา

ชุตินา เพชรฤา

Reported by EndoCAPTURE