



โรงพยาบาลสมเด็จพระยุพราชนครไทย

เลขที่ 111 หมู่ 7 ถนนอุดรดำริห์ ตำบลนครไทย อำเภอ นครไทย
จังหวัดพิษณุโลก รหัสไปรษณีย์ 65120

HN : 47003804

Name : นางคำไผ่ จันทะนูน

Gender : หญิง

Age : 56 ปี

Operation Date : 03-05-2568 (12:51:31)

โครงการคัดกรองมะเร็งลำไส้ (Colonoscopy Screening)

Screening Report (Colonoscopy)

ENDOSCOPIST

นพ.ณัฐดนัย มณีไพโรจน์

ASSISTANTS

N/A

ATTENDENT

PATIENT IN: 12:51:31

OPERATION TIME : 12:51:31 - 12:59:58 (8 Minutes)

WITHDRAWAL TIME :

INSERTION TIME :

PLACE : Station02

ENDOSCOPE USED : medica SN 00000 [medica]

BRIEF HISTORY : FIT test positive

INDICATION : Fit Positive

ANESTHESIA : IV sedation

MEDICATION : Propofol 80 mg.

Dormicum 2.8 mg.

Fentanyl 100 mcg.

PRE-DIAGNOSTIC : FIT test positive

BOWEL PREPARATION : None

TECHNIQUE : None

FINDINGS:

Anal canal: Normal

Rectum: Normal

Sigmoid Colon: Normal

Descending Colon: Normal

Splenic flexure: Normal

Transverse Colon: Normal

Hepatic flexure: Normal

Ascending Colon: Normal

Appendiceal Orifice: Normal

Cecum: Normal

Terminal ileum: Normal

POST-DIAGNOSTIC

Normal Colonoscopy

PROCEDURE

4523 Colonoscopy

COMPLICATION : None Complication

ESTIMATED BLOOD LOSS : N/A

BLOOD TRANSFUSION : N/A

PLAN : N/A



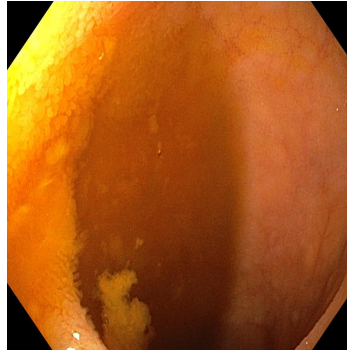

[1]Terminal ileum



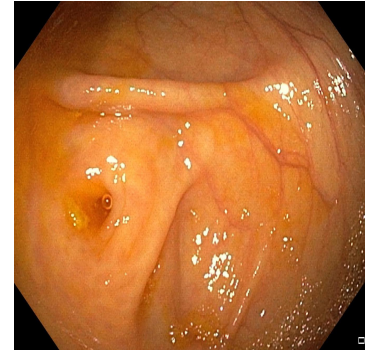

[2]Appendiceal Orifice



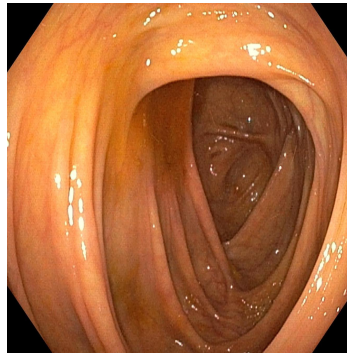

[3]Ascending Colon



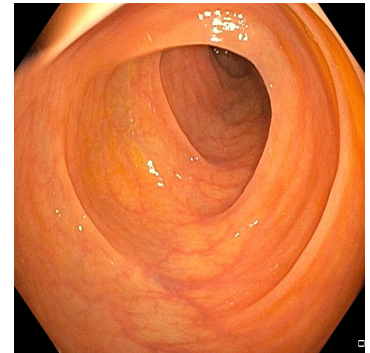

[4]Transverse Colon



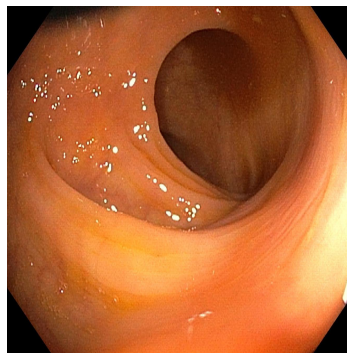

[5]Descending Colon



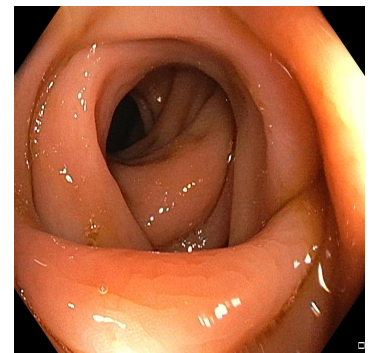

[6]Sigmoid Colon



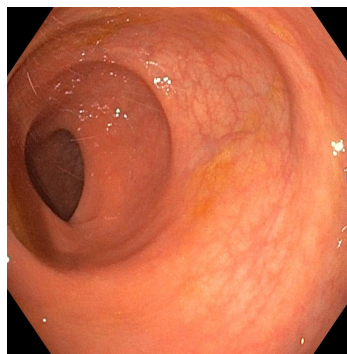

[7]Rectum



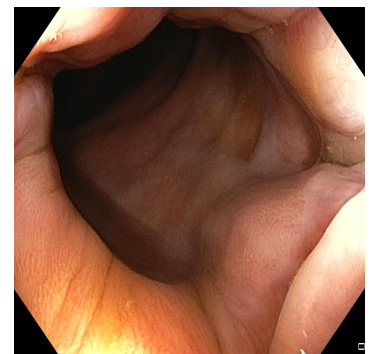

[8]Anal canal

Signature

นพ.ณัฐดนัย มณีไพโรจน์

Reported by EndoCAPTURE