



โรงพยาบาลสมเด็จพระยุพราชนครไทย

เลขที่ 111 หมู่ 7 ถนนอุดรดำริห์ ตำบลนครไทย อำเภอ นครไทย
จังหวัดพิษณุโลก รหัสไปรษณีย์ 65120

HN : 48002480

Name : นางบุญเจียน คงดอนทอง

Gender : หญิง

Age : 56 ปี

Operation Date : 03-05-2568 (08:29:22)

โครงการคัดกรองมะเร็งลำไส้ (Colonoscopy Screening)

Screening Report (Colonoscopy)

ENDOSCOPIST

นพ.วิริยะ ภัลลพฤกษ์

ASSISTANTS

N/A

ATTENDENT

PATIENT IN: 08:26:34

OPERATION TIME : 08:29:22 - 08:36:48 (7 Minutes)

WITHDRAWAL TIME : 08:34:25 - 08:36:48 (2 Minutes)

INSERTION TIME : 08:29:22 - 08:34:25 (5 Minutes)

PLACE :

ENDOSCOPE USED : medica SN 00000 [medica]

BRIEF HISTORY :

INDICATION : CRC screening

ANESTHESIA : IV sedation

MEDICATION : Dormicum 2 mg.
Fentanyl 50 mcg.

BOWEL PREPARATION : Fair PEG

TECHNIQUE : None

FINDINGS:

Anal canal:	Normal
Rectum:	Normal
Sigmoid Colon:	Normal
Descending Colon:	Post Lt hemicolectomy
Splenic flexure:	Post Lt hemicolectomy
Transverse Colon:	ulcer at proximal part, good anastomosis
Hepatic flexure:	Normal
Ascending Colon:	Normal
Appendiceal Orifice:	Normal
Cecum:	Normal
Terminal ileum:	N/A

POST-DIAGNOSTIC

K529 Colitis

PROCEDURE

COMPLICATION : None Complication

ESTIMATED BLOOD LOSS : N/A

BLOOD TRANSFUSION : N/A

PLAN : N/A



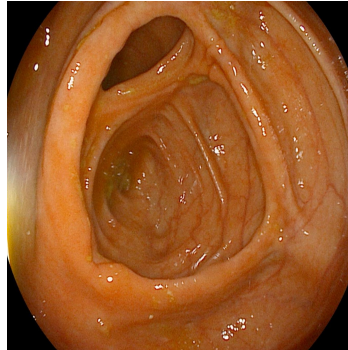

[1]



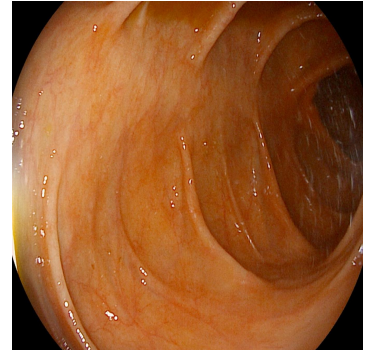

[2]



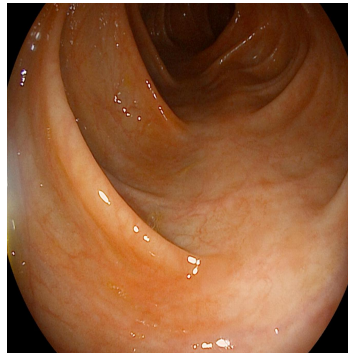

[3]



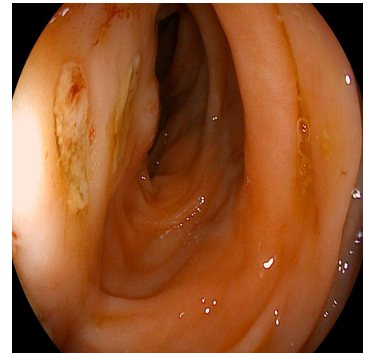

[4]



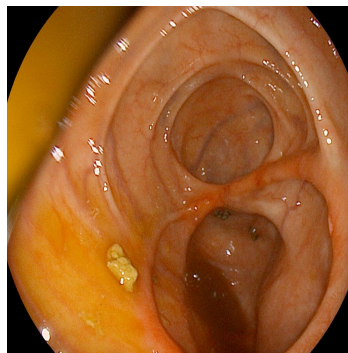

[5]



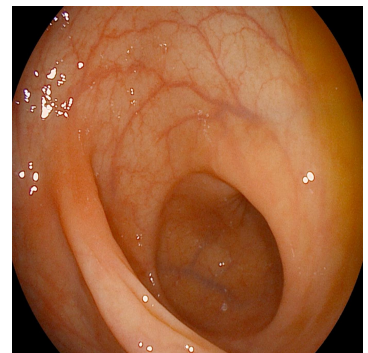

[6]



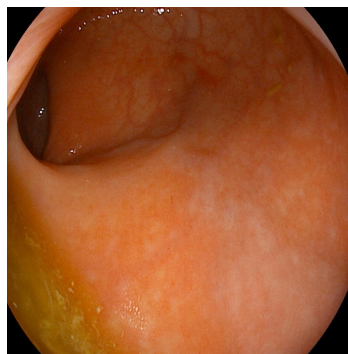

[7]



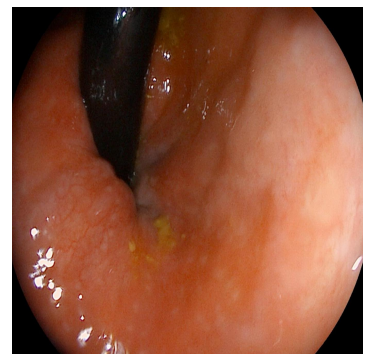

[8]

Signature _____ นพ.วิริยะ ภัลลพฤกษ์

Reported by EndoCAPTURE