โรงพยาบาลสมเด็จพระยุพราชนครไทย
เลขที่ 111 หมู่ 7 ถนนอุดรดำริห์ ตำบลนครไทย อำเภอนครไทย
จังหวัดพิษณุโลก รหัสไปรษณีย์ 65120

HN : 49003669
Name : นางปานา จันทะคุณ
Gender : หญิง
Age : 53 ปี
Operation Date : 03-05-2568 (12:34:11)

โครงการคัดกรองมะเร็งลำไส้ (Colonoscopy Screening)
Screening Report (Colonoscopy)

ENDOSCOPIST
นพ.กานต์ เรืองวีรยุทธ

ASSISTANTS
N/A

ATTENDENT

PATIENT IN: 12:34:11
OPERATION TIME : 12:34:11 - 12:51:46 (17 Minutes)
WITHDRAWAL TIME :
INSERTION TIME :
PLACE : Station 1
ENDOSCOPE USED : medica SN 00000 [medica]
BRIEF HISTORY : FIT test positive
INDICATION : CRC screening
Fit Positive
ANESTHESIA : IV sedation
MEDICATION : Dormicum
Fentanyl
PRE-DIAGNOSTIC : LGIH
BOWEL PREPARATION : Excellent
TECHNIQUE : None
FINDINGS:

Anal canal:	Normal
Rectum:	Normal
Sigmoid Colon:	Normal
Descending Colon:	Normal
Splenic flexure:	Normal
Transverse Colon:	Normal
Hepatic flexure:	Normal
Ascending Colon:	Normal
Appendiceal Orifice:	Normal
Cecum:	Normal
Terminal ileum:	N/A

normal colonoscopy
POST-DIAGNOSTIC
Normal Colonoscopy
PROCEDURE
COMPLICATION : None Complication
ESTIMATED BLOOD LOSS : N/A
BLOOD TRANSFUSION : N/A
PLAN : N/A

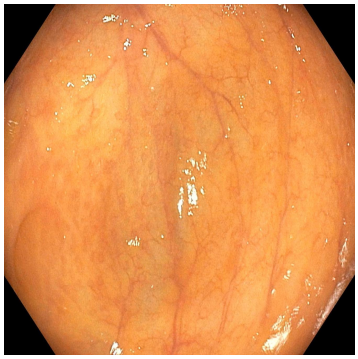
[1]Cecum

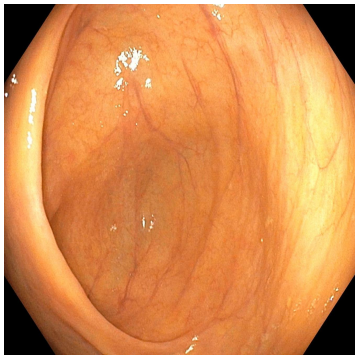
[2]Cecum

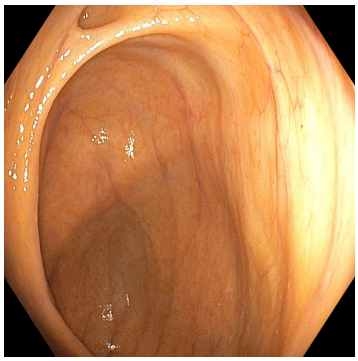
[3]Ascending Colon

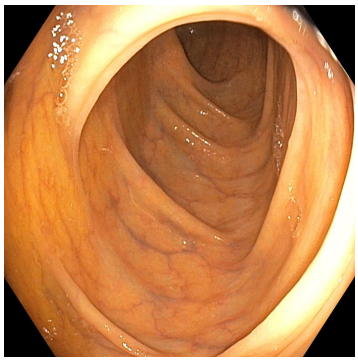
[4]Ascending Colon

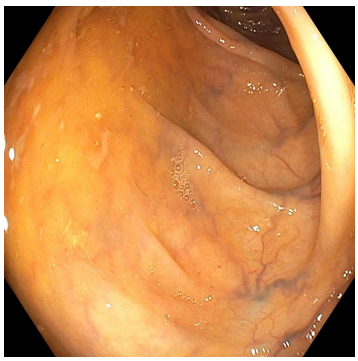
[5]Hepatic flexure

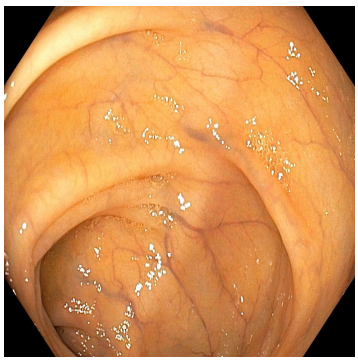
[6]Transverse Colon

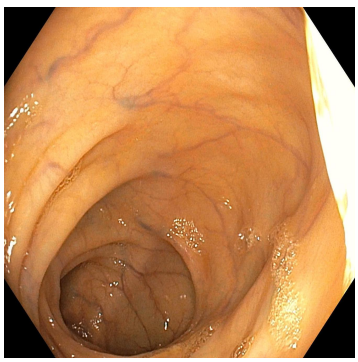
[7]Transverse Colon

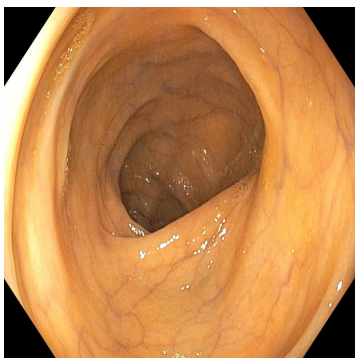
[8]Transverse Colon

Signature **นพ.กานต์ เรืองวีรยุทธ** **Reported by EndoCAPTURE**

โครงการคัดกรองมะเร็งลำไส้ (Colonoscopy Screening)
Screening Report (Colonoscopy)

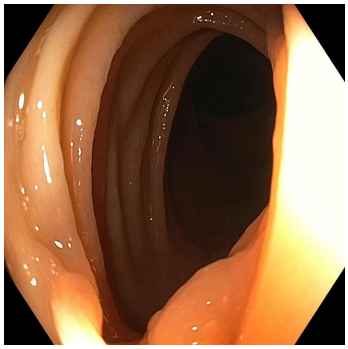
[9] Transverse Colon

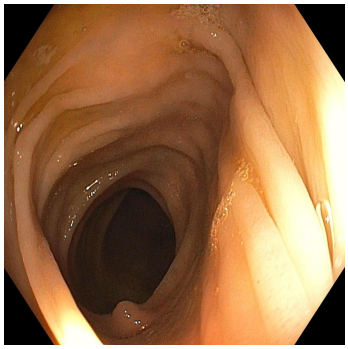
[10] Transverse Colon

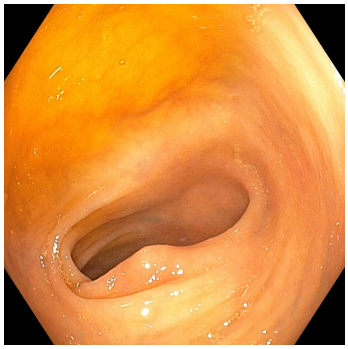
[11] Transverse Colon

[12] Transverse Colon

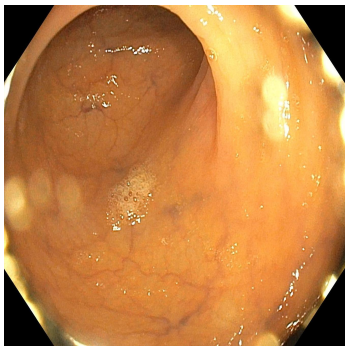
[13] Transverse Colon

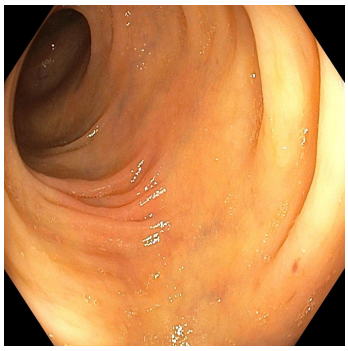
[14] Splenic flexure

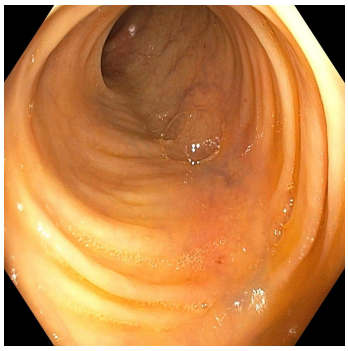
[15] Splenic flexure

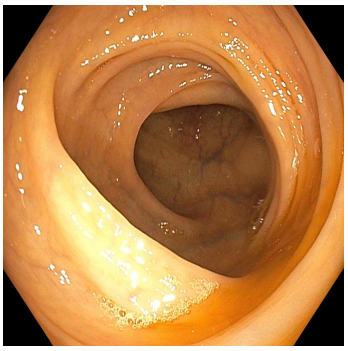
[16] Descending Colon

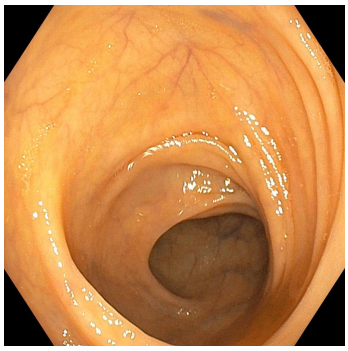
[17] Descending Colon

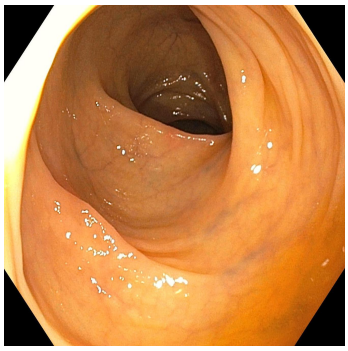
[18] Descending Colon

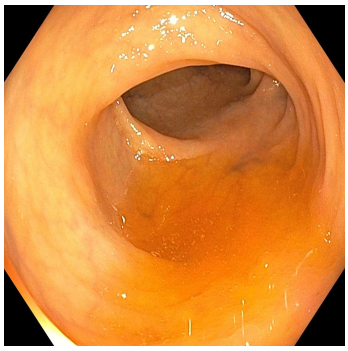
[19] Descending Colon

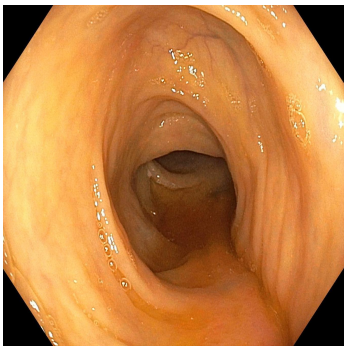
[20] Descending Colon

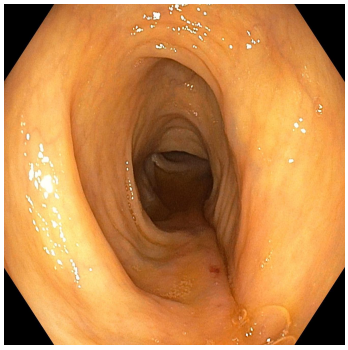
[21] Descending Colon

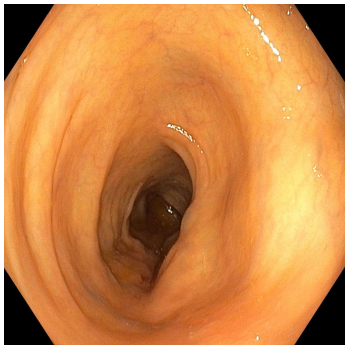
[22] Descending Colon

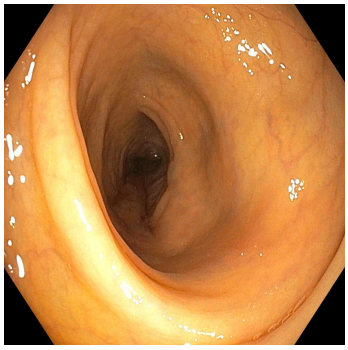
[23] Descending Colon

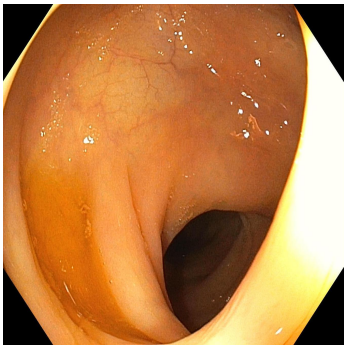
[24] Sigmoid Colon

Signature นพ.ภานต์ เรืองวีรยุทธ Reported by EndoCAPTURE

โรงพยาบาลสมเด็จพระยุพราชนครไทย
เลขที่ 111 หมู่ 7 ถนนอุดรดำริห์ ตำบลนครไทย อำเภอนครไทย
จังหวัดพิษณุโลก รหัสไปรษณีย์ 65120

HN : 49003669
Name : นางปานา จันทะคุณ
Gender : หญิง
Age : 53 ปี
Operation Date : 03-05-2568 (12:34:11)

โครงการคัดกรองมะเร็งลำไส้ (Colonoscopy Screening)
Screening Report (Colonoscopy)

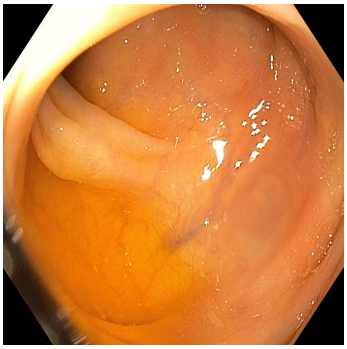
[25] Sigmoid Colon

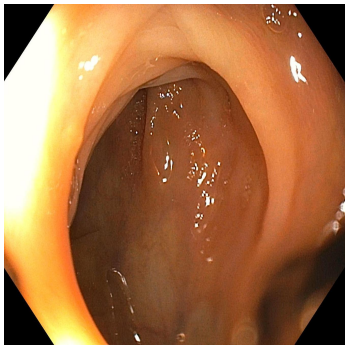
[26] Sigmoid Colon

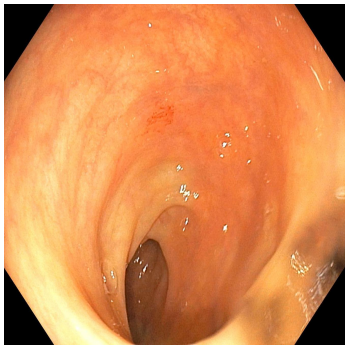
[27] Sigmoid Colon

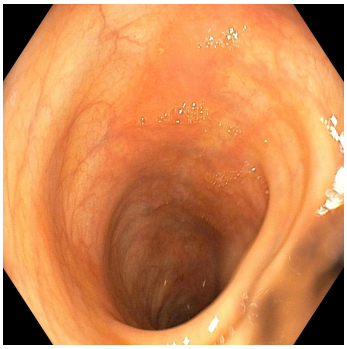
[28] Sigmoid Colon

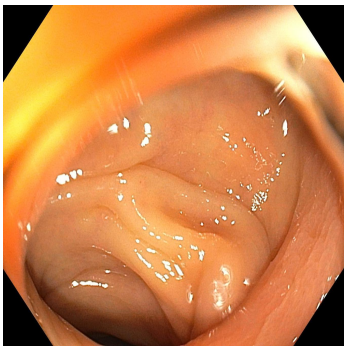
[29] Sigmoid Colon

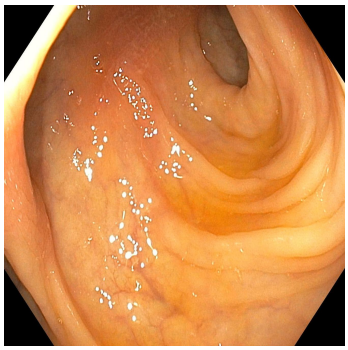
[30] Rectum

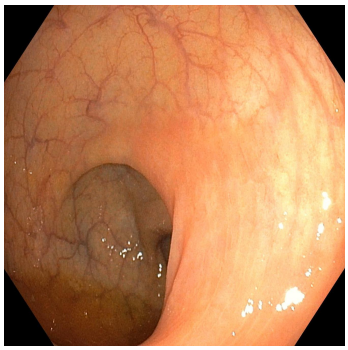
[31] Rectum

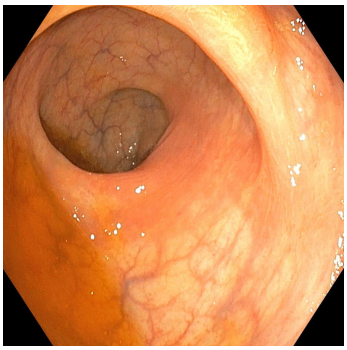
[32] Rectum

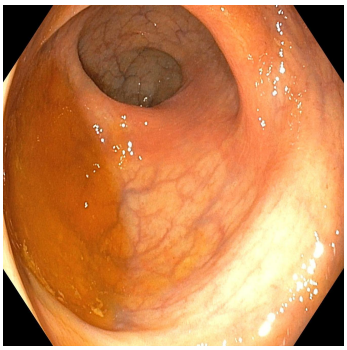
[33] Rectum

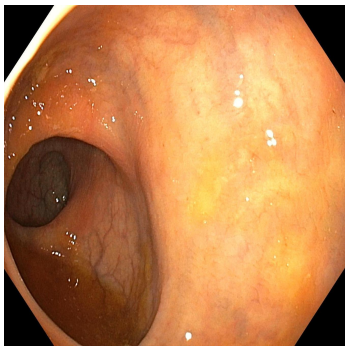
[34] Anal canal

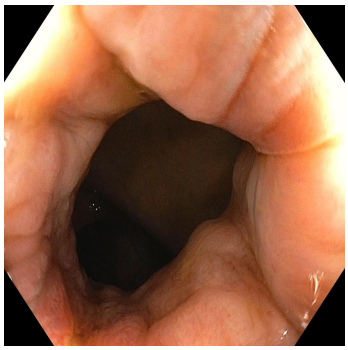
[35] Anal canal

Signature นพ.ภานต์ เรืองวีรยุทธ Reported by EndoCAPTURE