



โรงพยาบาลสมเด็จพระยุพราชนครไทย

เลขที่ 111 หมู่ 7 ถนนอุดรดำริห์ ตำบลนครไทย อำเภอ นครไทย
จังหวัดพิษณุโลก รหัสไปรษณีย์ 65120

HN : 51003397

Name : นางทองดี ธิงอ่อน

Gender : หญิง

Age : 57 ปี

Operation Date : 03-05-2568 (13:41:12)

โครงการคัดกรองมะเร็งลำไส้ (Colonoscopy Screening)

Screening Report (Colonoscopy)

ENDOSCOPIST

น.พ.ภูวพิศ พิศุกรฤา

ASSISTANTS

N/A

ATTENDENT

PATIENT IN: 13:41:12

OPERATION TIME : 13:41:12 - 13:55:49 (14
Minutes)

WITHDRAWAL TIME :

INSERTION TIME :

PLACE : screening

ENDOSCOPE USED : medica SN 00000 [medica]

BRIEF HISTORY : Positive FIT

INDICATION : Fit Positive

ANESTHESIA : IV sedation

MEDICATION : N/A

PRE-DIAGNOSTIC :

BOWEL PREPARATION : Good

TECHNIQUE : None

FINDINGS:

Anal canal:

Normal

Rectum:

There was a diminutive
polyp 3mm in size.

Sigmoid Colon:

Normal

Descending Colon:

Normal

Splenic flexure:

Normal

Transverse Colon:

Normal

Hepatic flexure:

Normal

Ascending Colon:

Normal

Appendiceal Orifice:

Normal

Cecum:

Normal

Terminal ileum:

Normal

POST-DIAGNOSTIC

K621 Rectal polyp

PROCEDURE

4523 Colonoscopy

4542 Polypectomy

Polypectomy by biopsy forceps.

COMPLICATION : None Complication

ESTIMATED BLOOD LOSS : N/A

BLOOD TRANSFUSION : N/A

PLAN : N/A



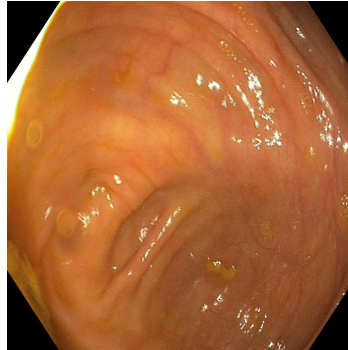

[1]Cecum



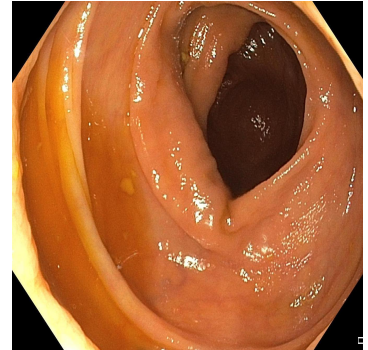

[2]Ascending Colon



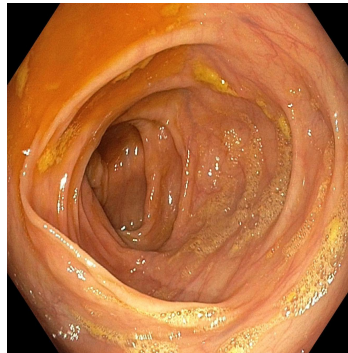

[3]Transverse Colon



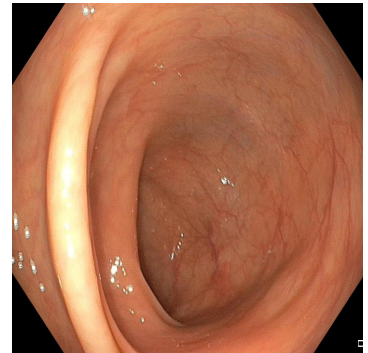

[4]Descending Colon



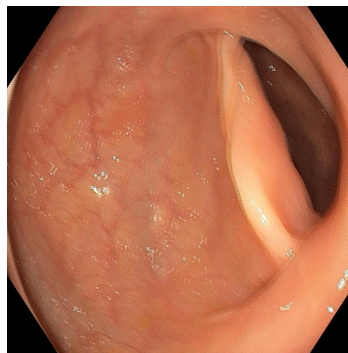

[5]Sigmoid Colon



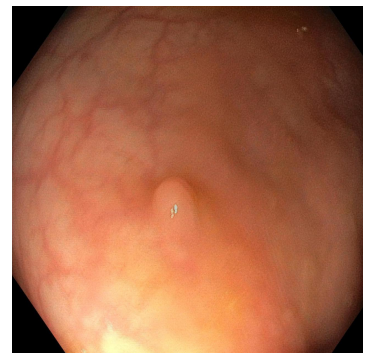

[6]Rectal polyp



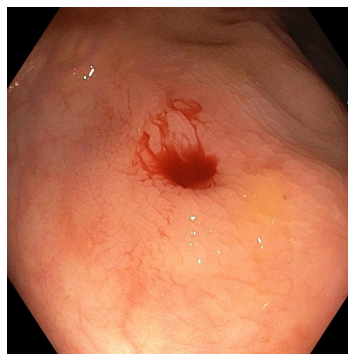

[7]Rectum S/P polypectomy



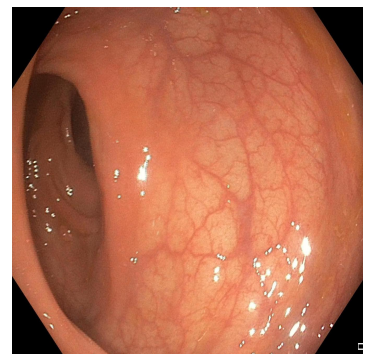

[8]Rectum

Signature

น.พ.ภูวพิศ พิศุกรฤา

Reported by EndoCAPTURE